Lateral Wall of Nasal Cavity

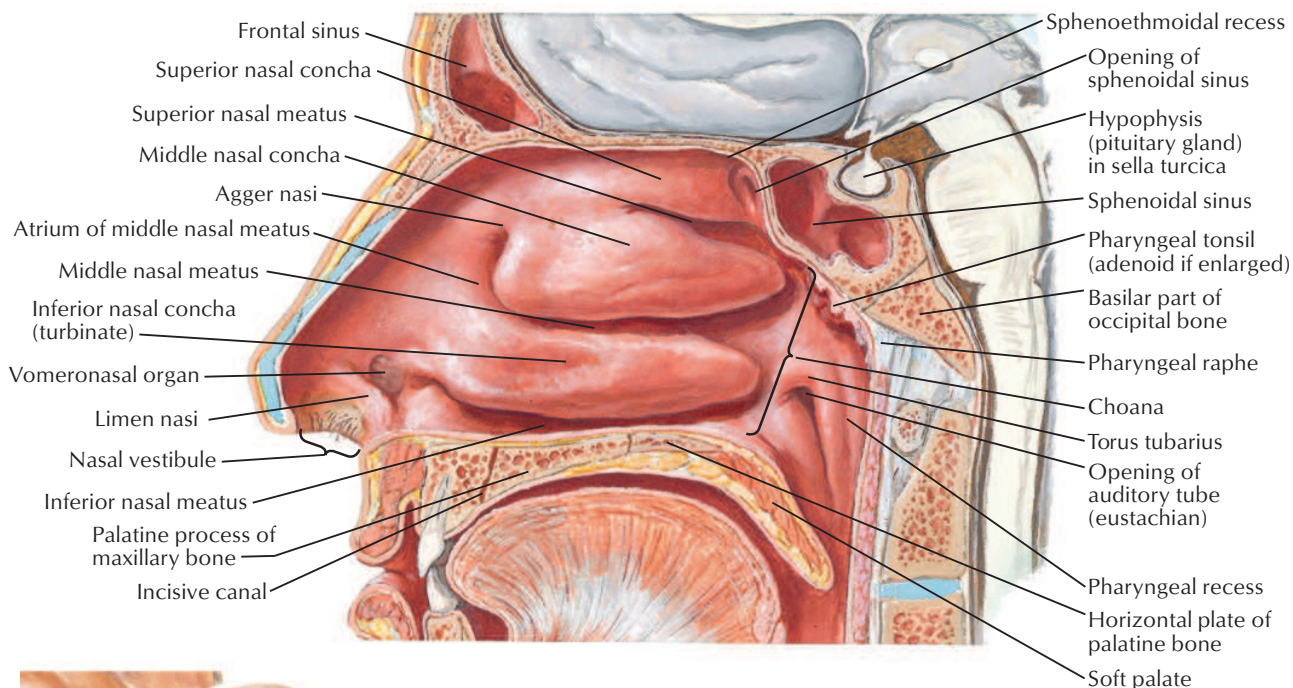

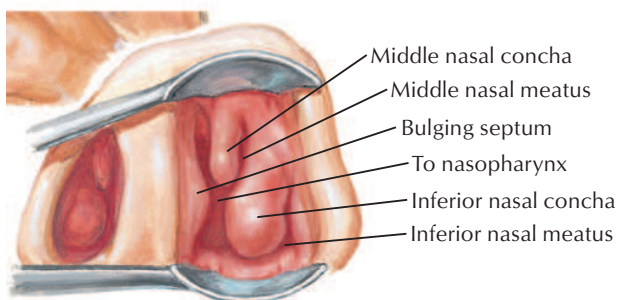

Inferior view with speculum in place





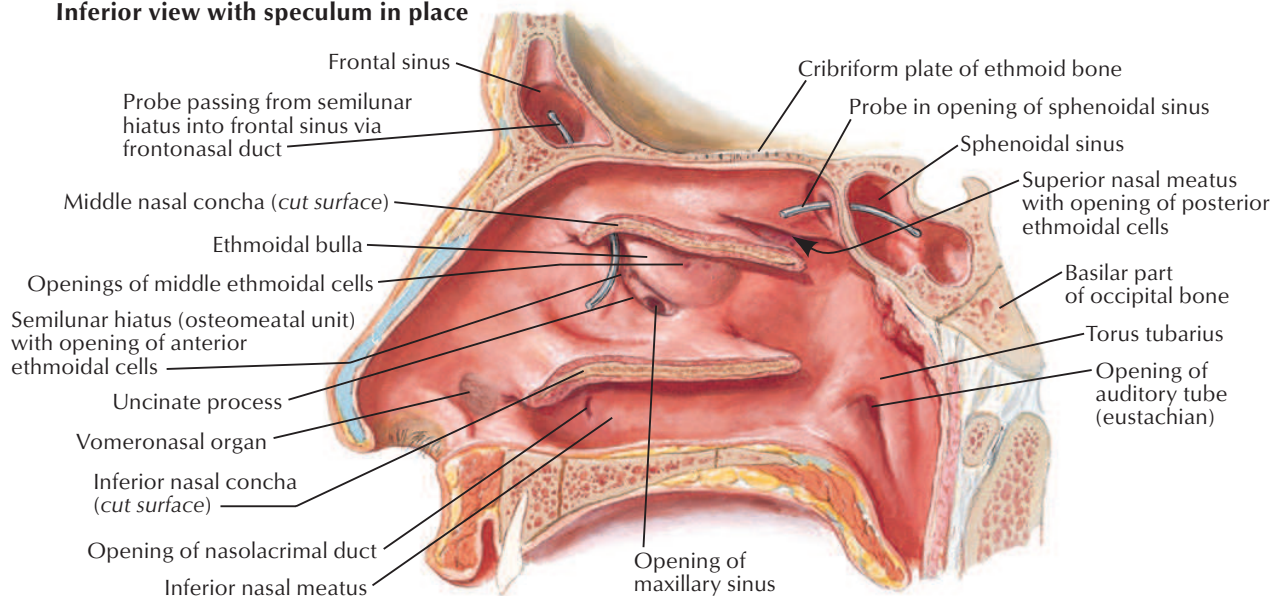

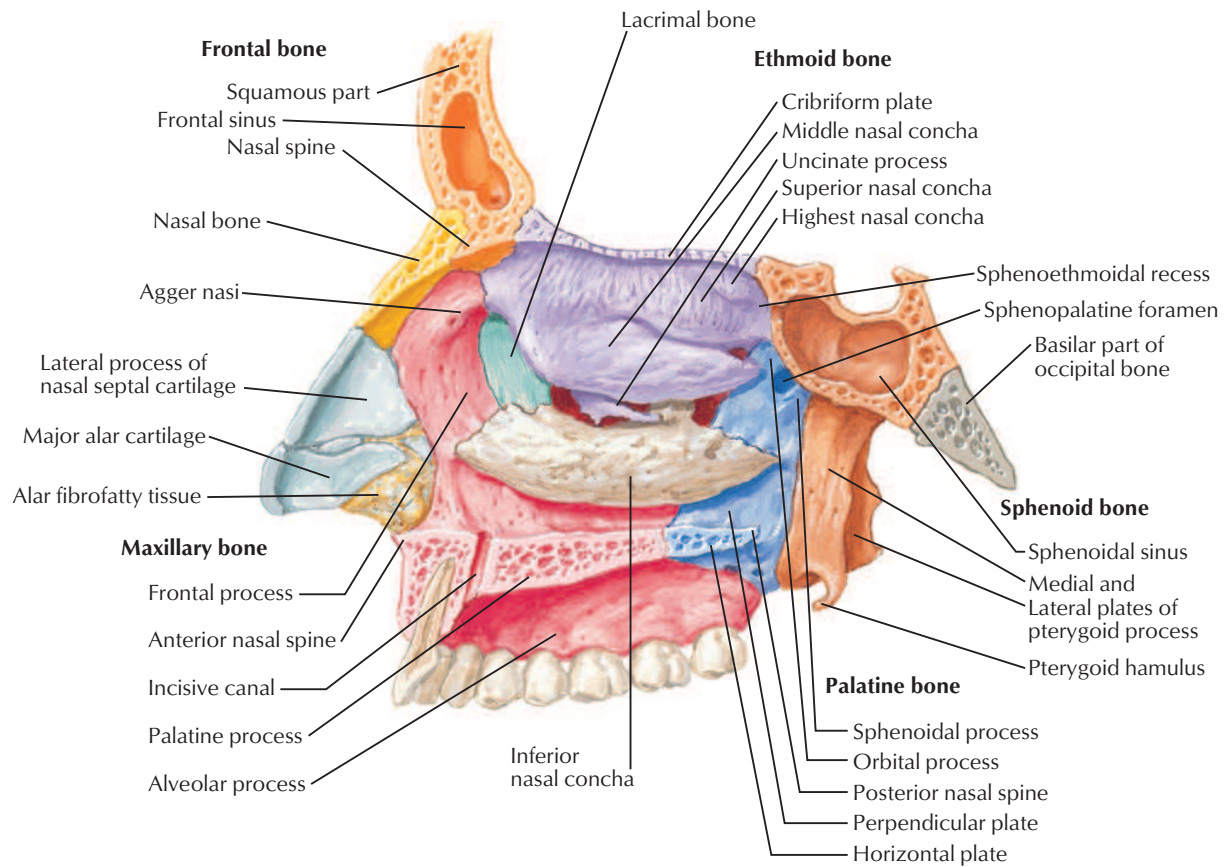

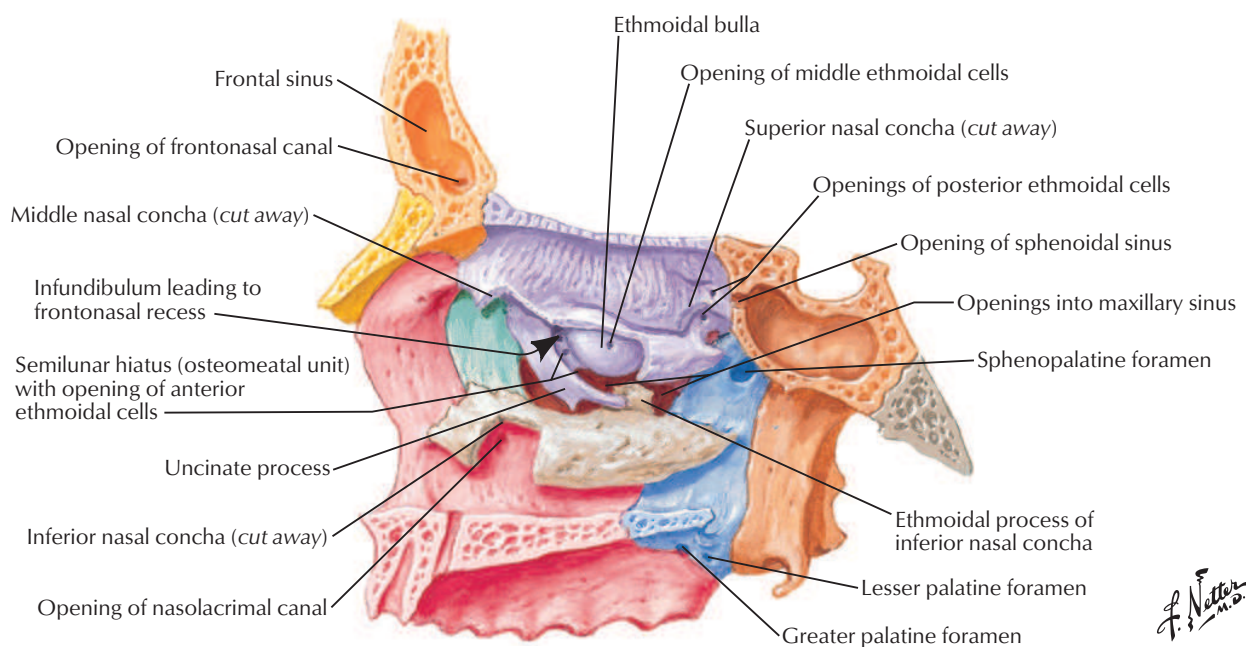

F. Netter M.D.

Anterolateral view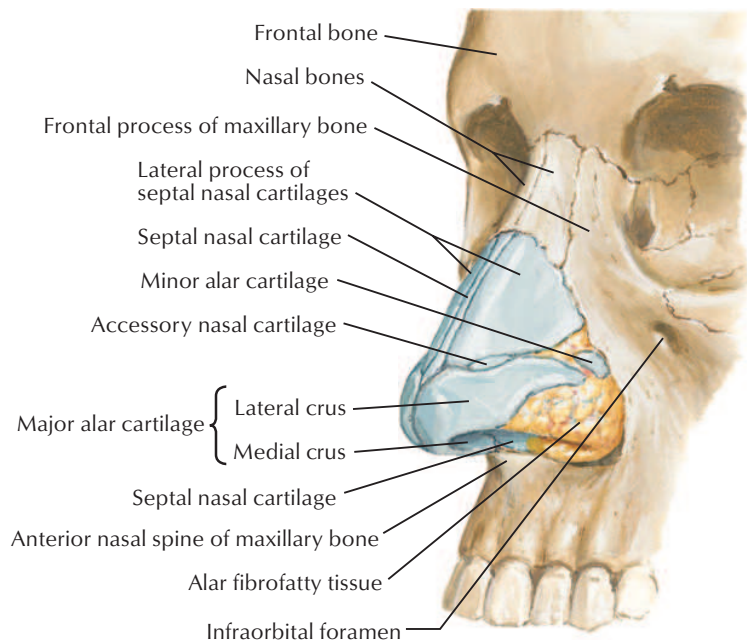 **Inferior view**

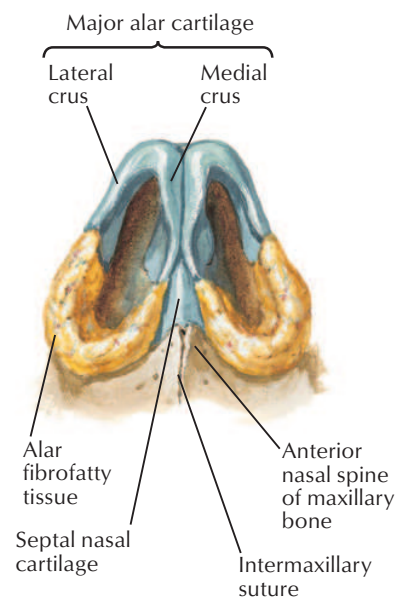

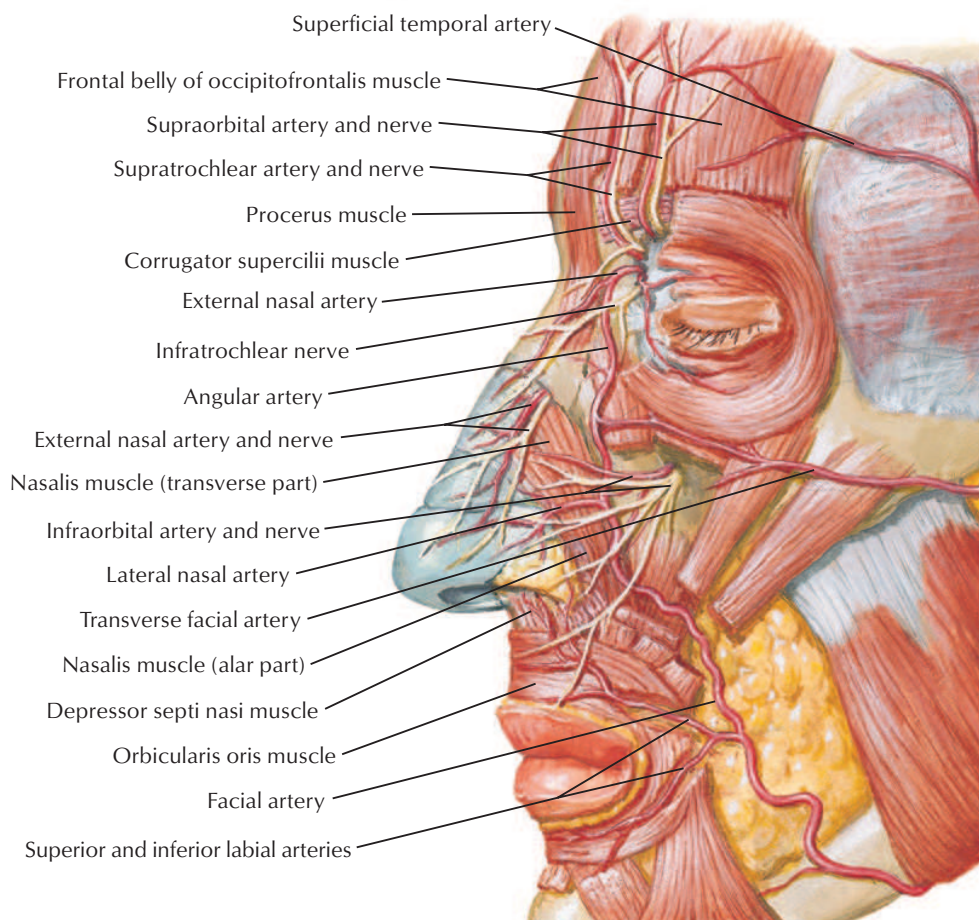

F. Netter M.D.

Medial Wall of Nasal Cavity (Nasal Septum)

See also [Plate 15](#)



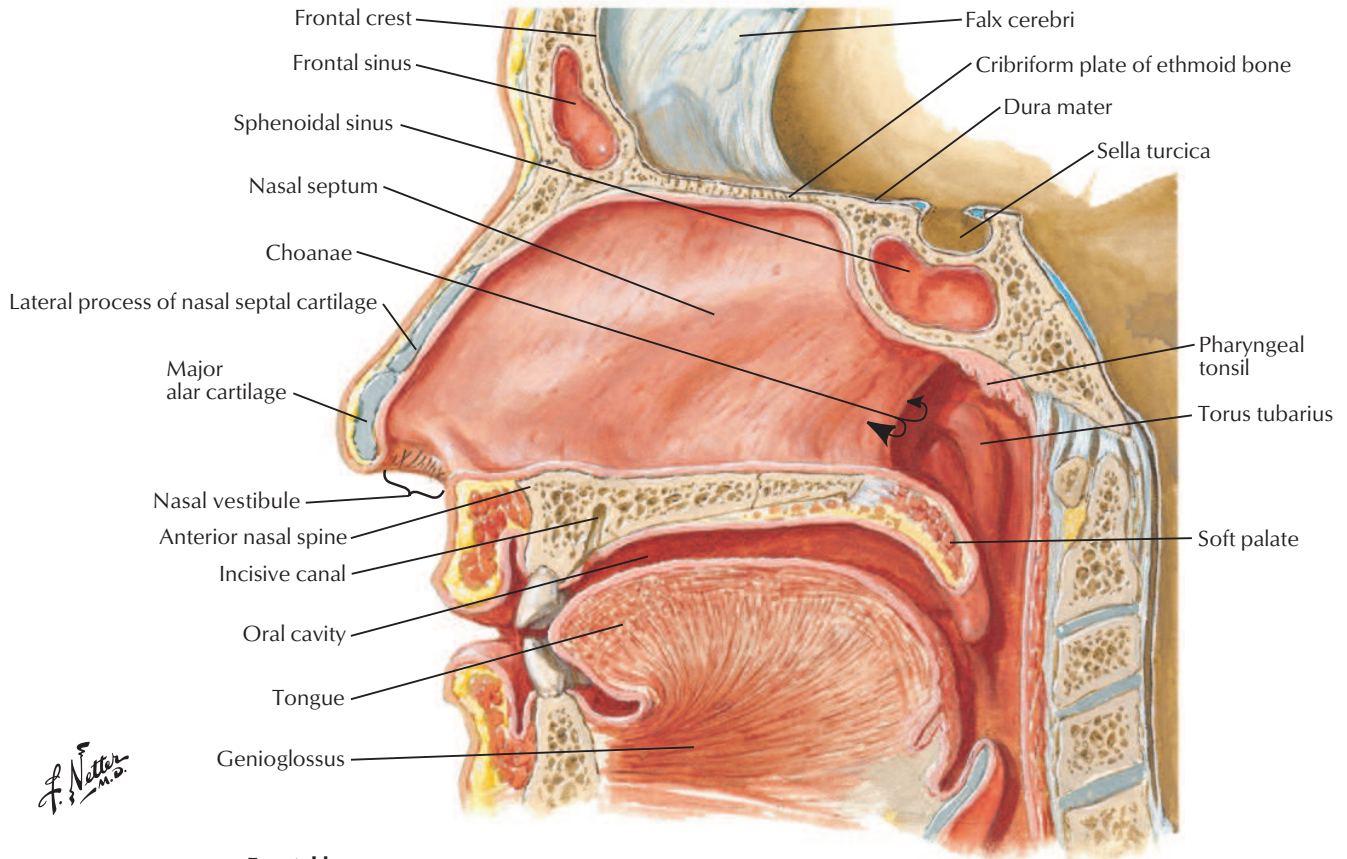

F. Netter M.D.



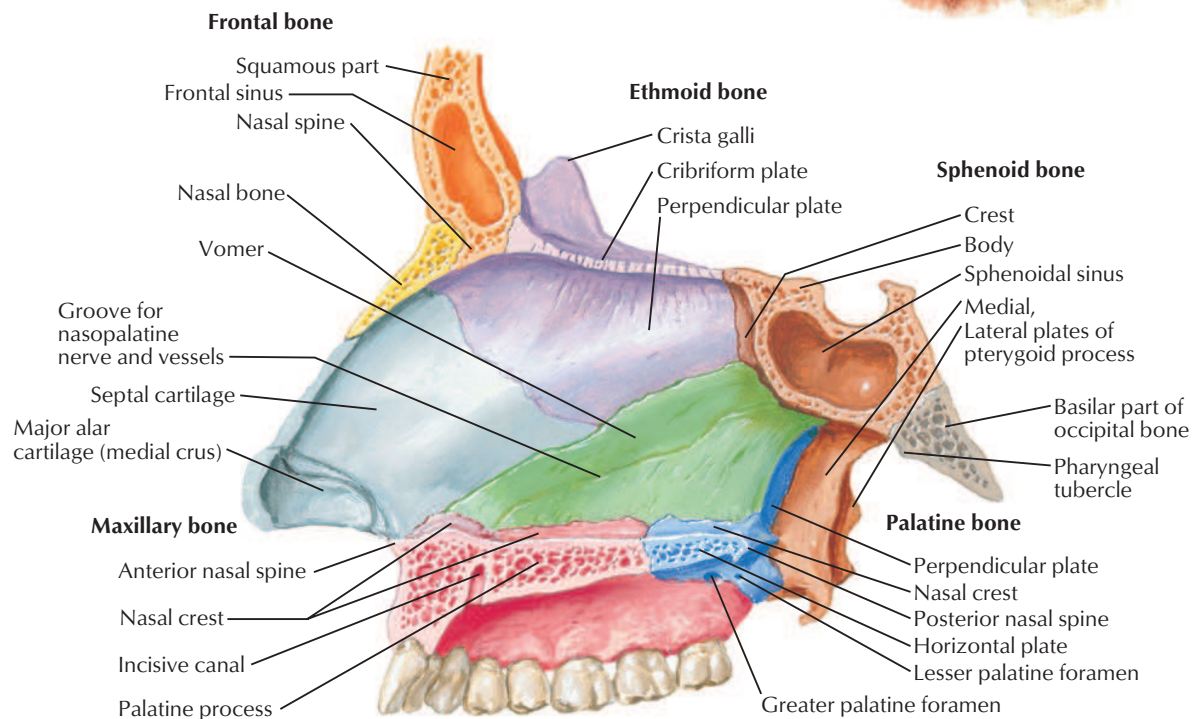

Distribution of olfactory mucosa (shaded blue)

Lateral wall of nasal cavity

Nasal septum



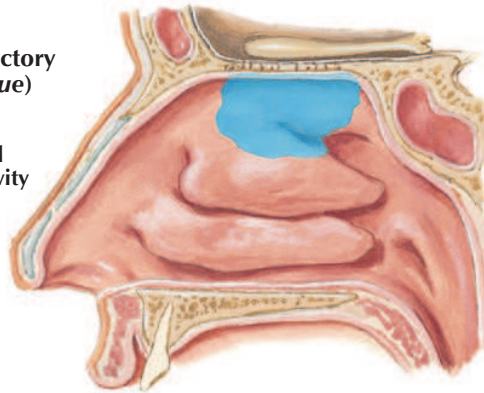

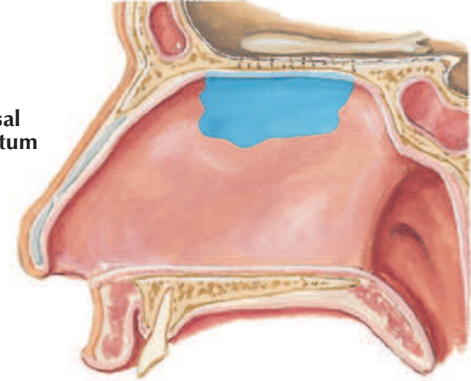

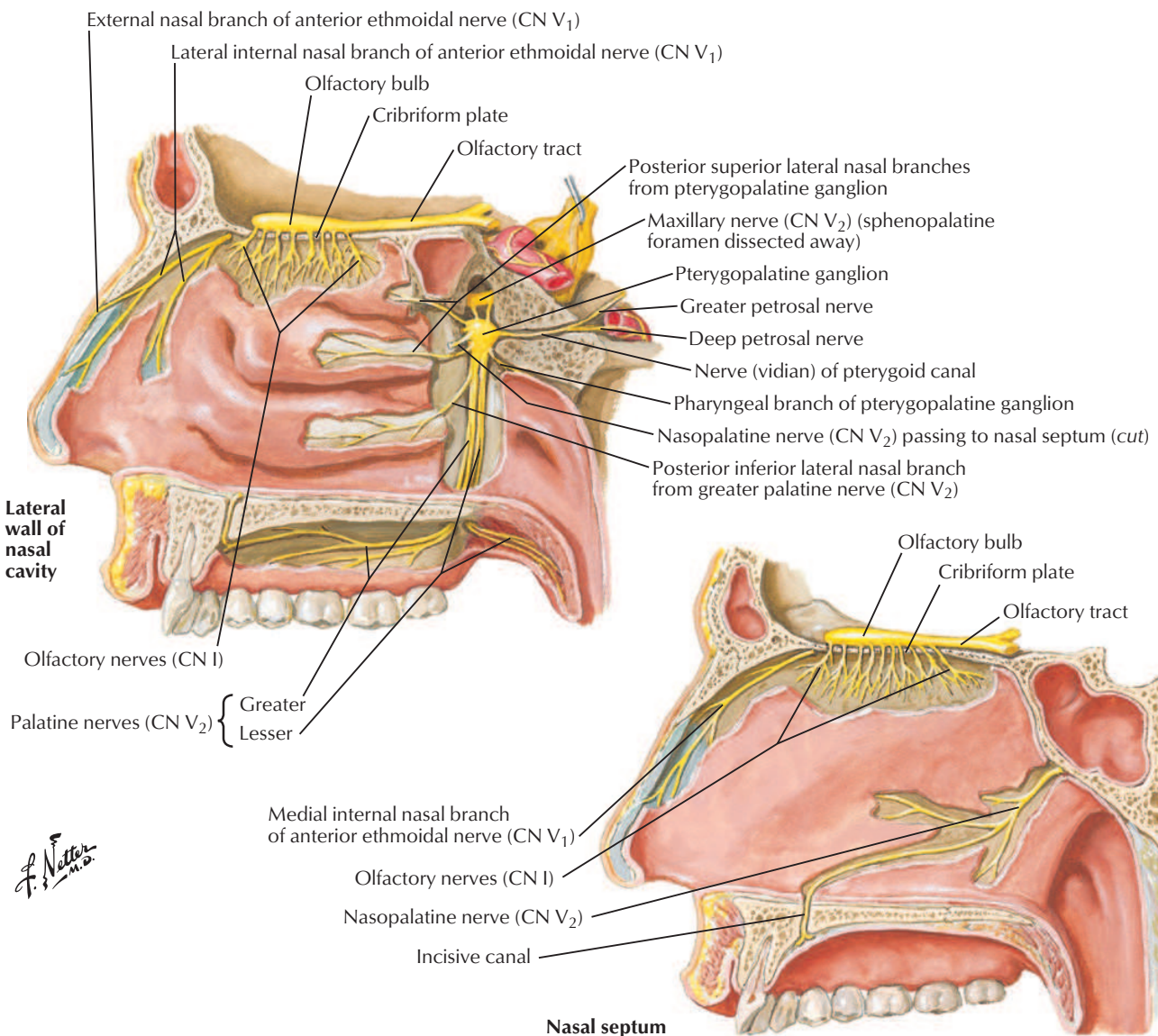

Arteries of Nasal Cavity: Bony Nasal Septum Turned Up

See also [Plates 57, 63](#)





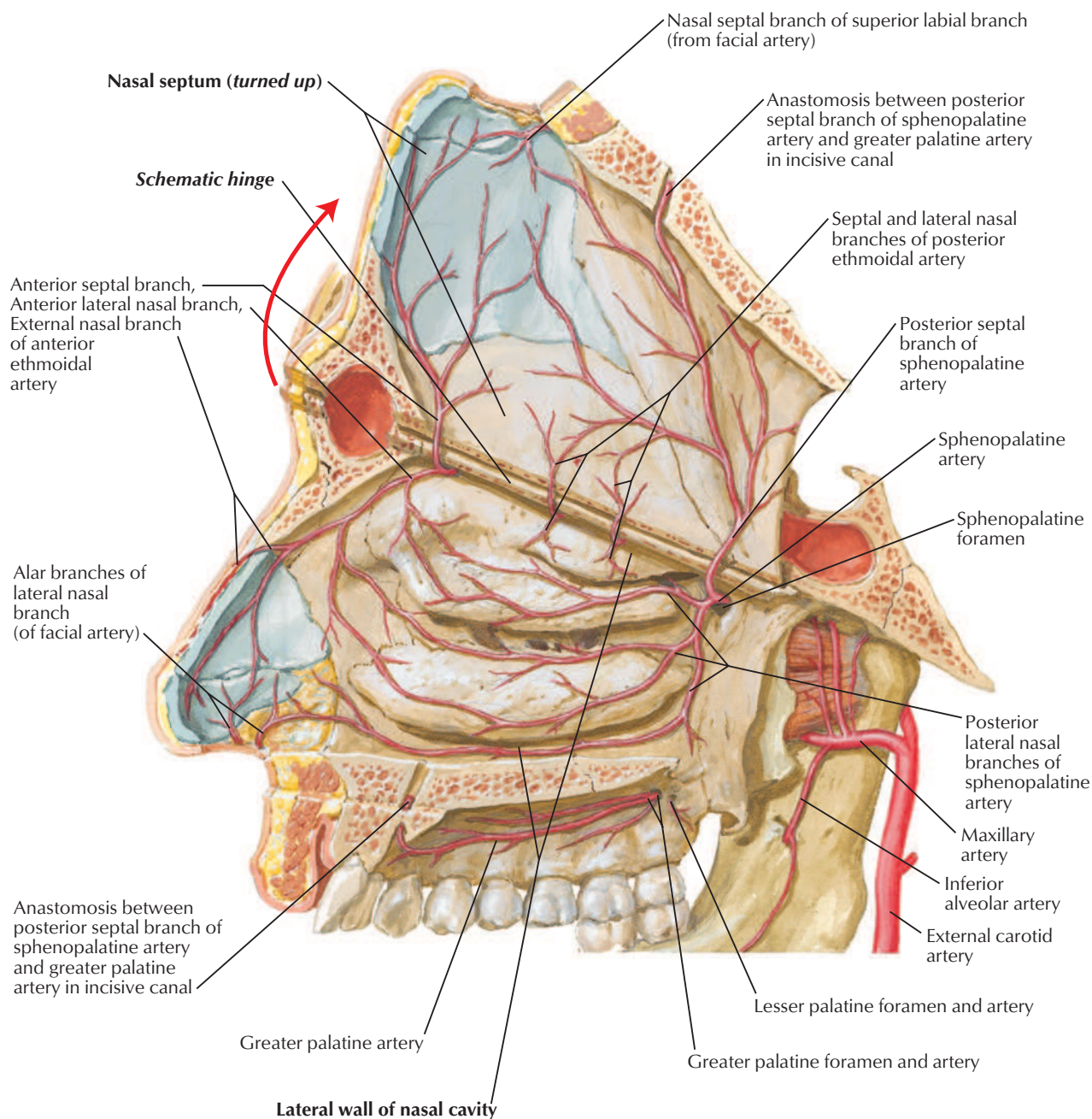

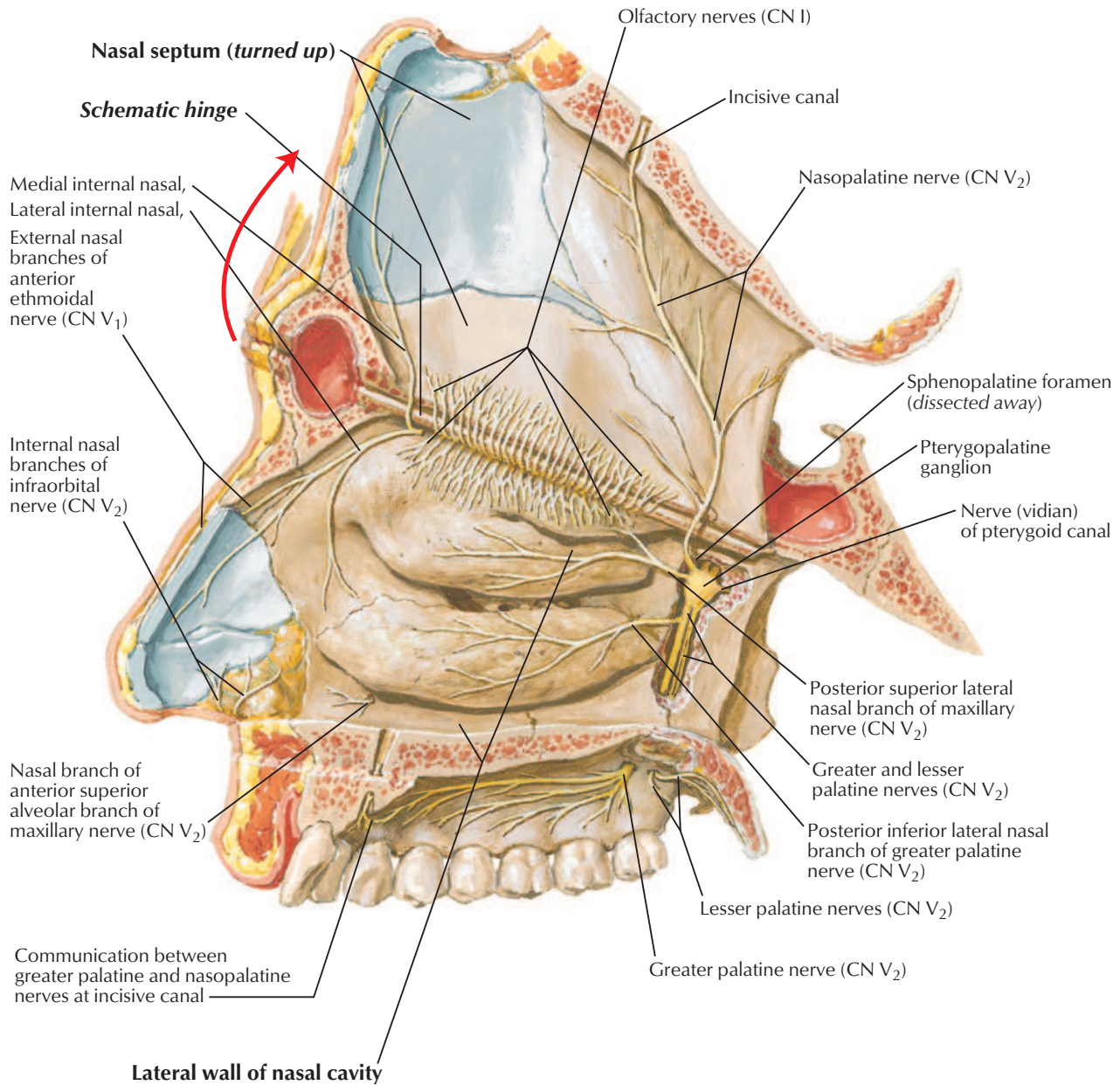

F. Netter M.D.

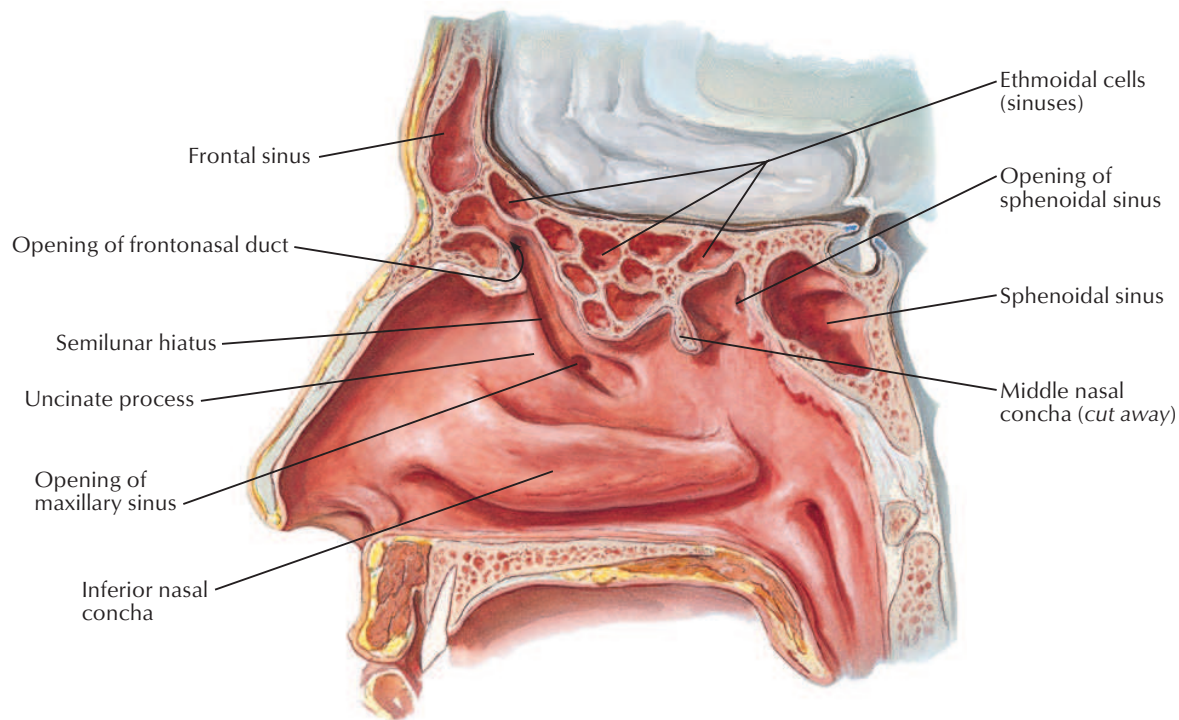

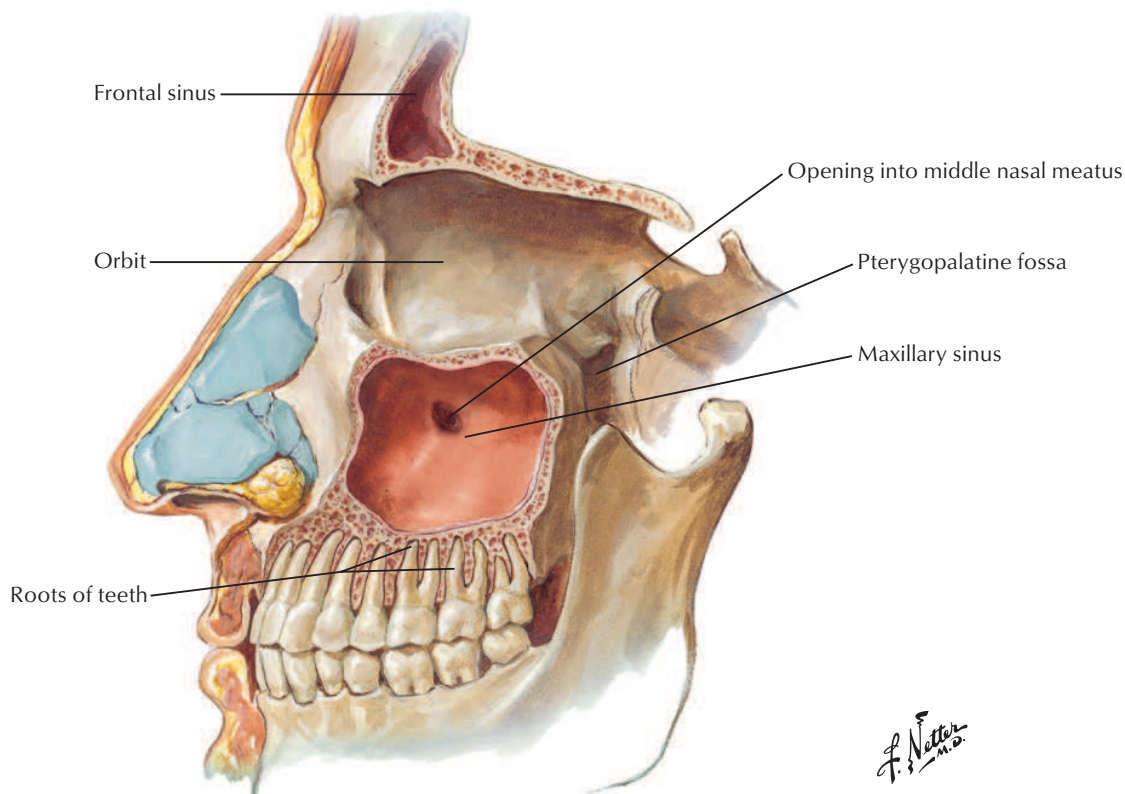

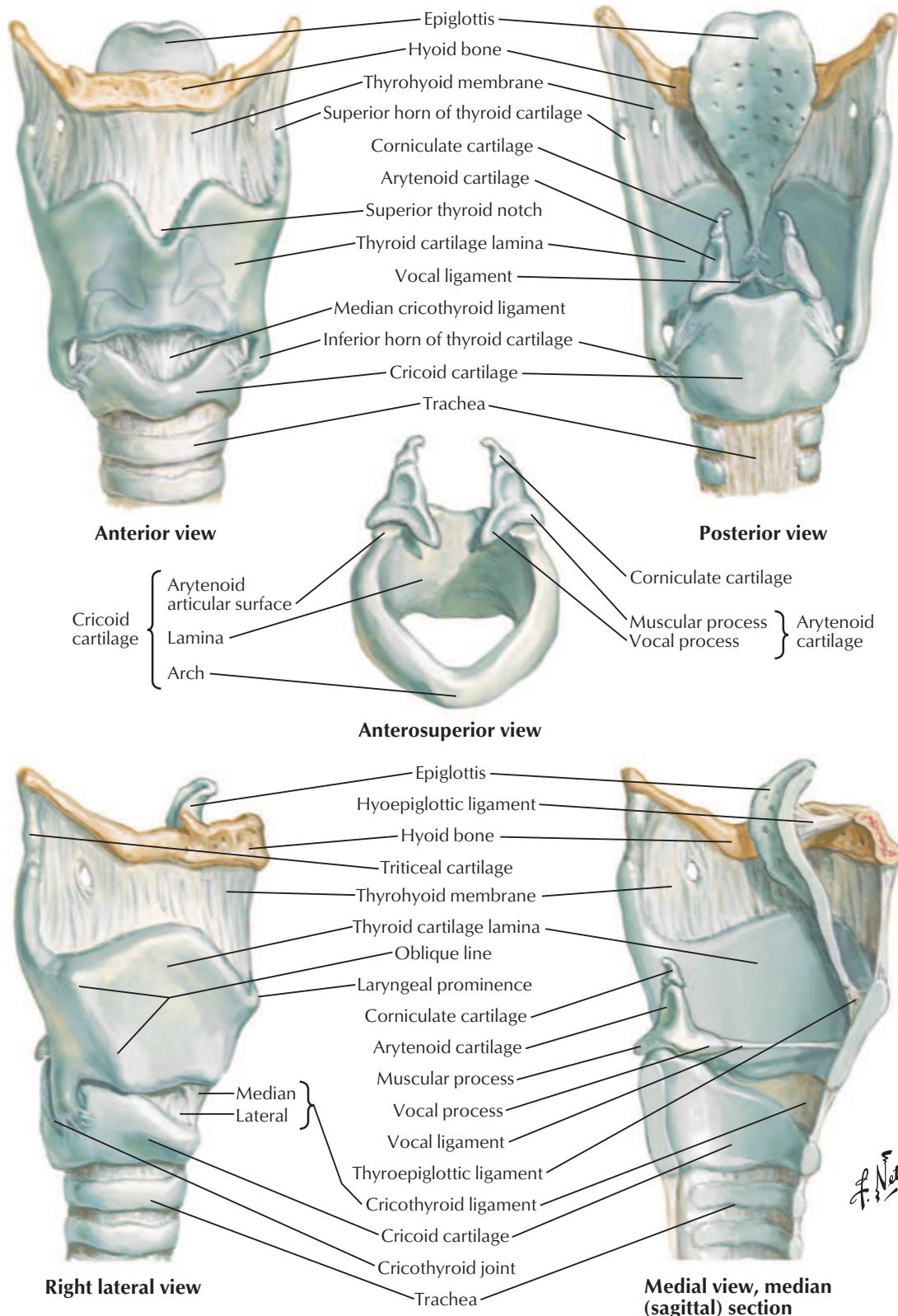

F. Netter M.D.

Intrinsic Muscles of Larynx

See also [Plates 90, 92, 93](#)



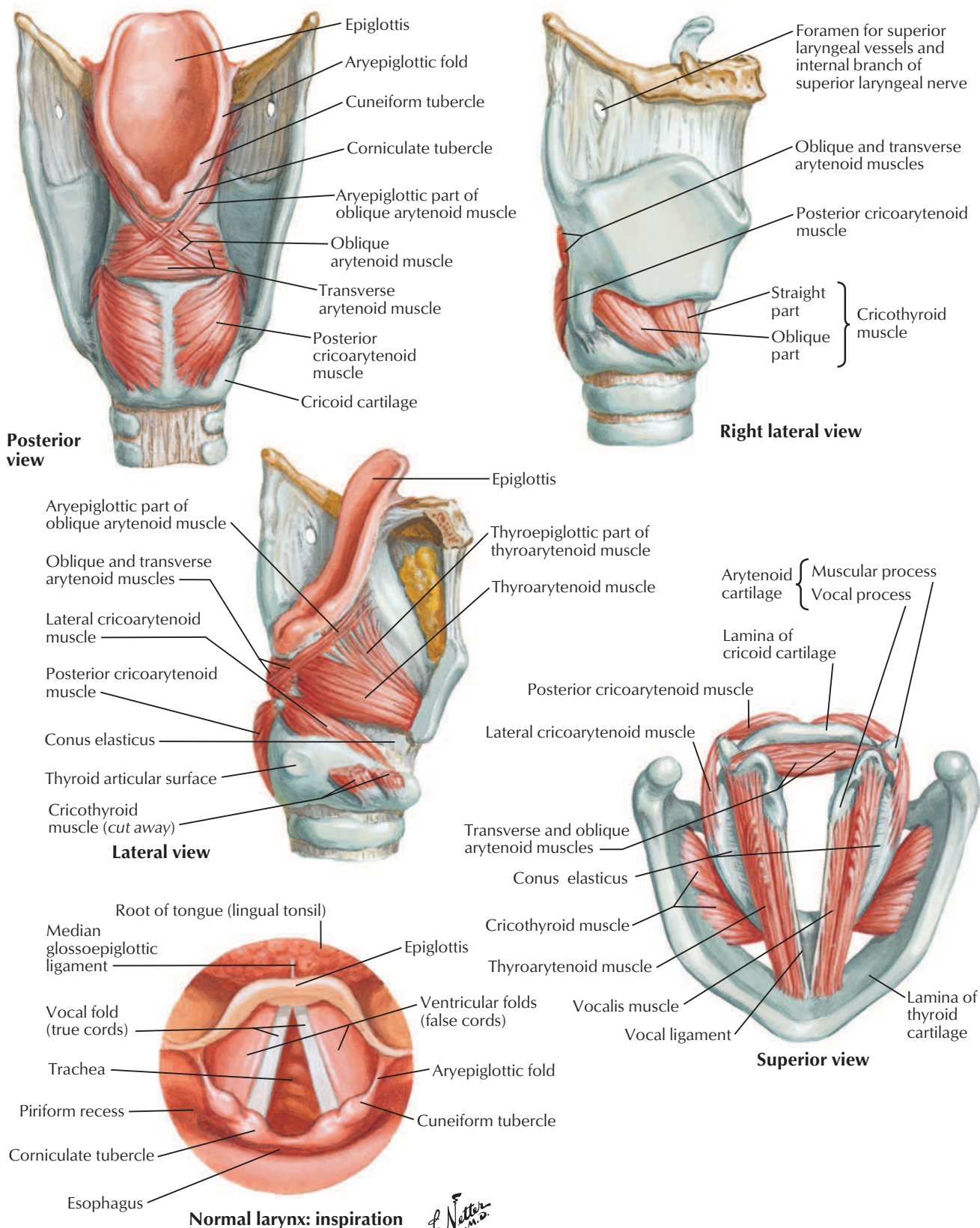

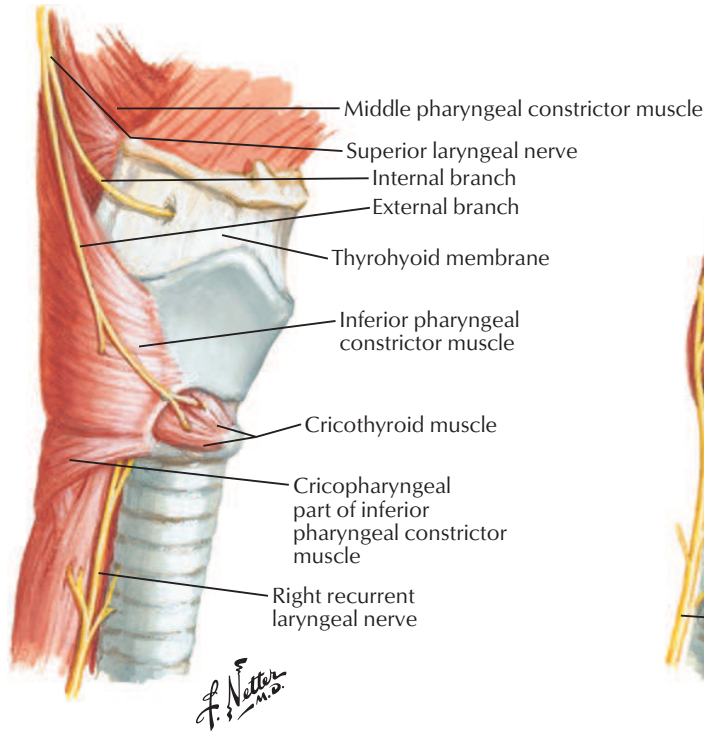

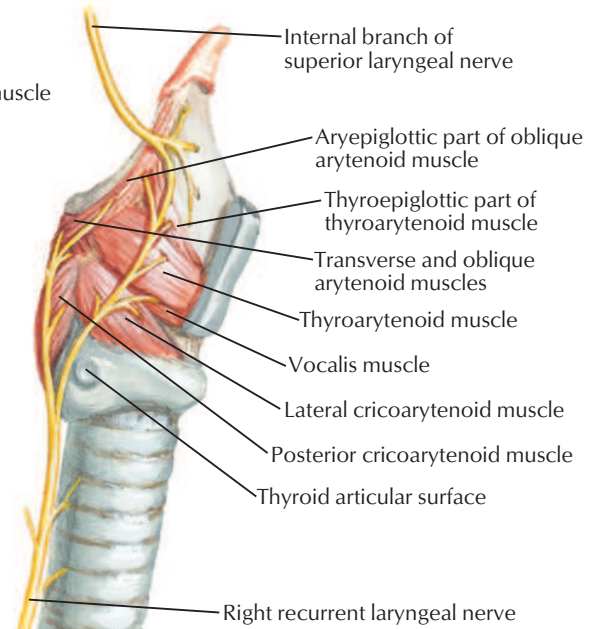

Right lateral view:
thyroid cartilage lamina removed

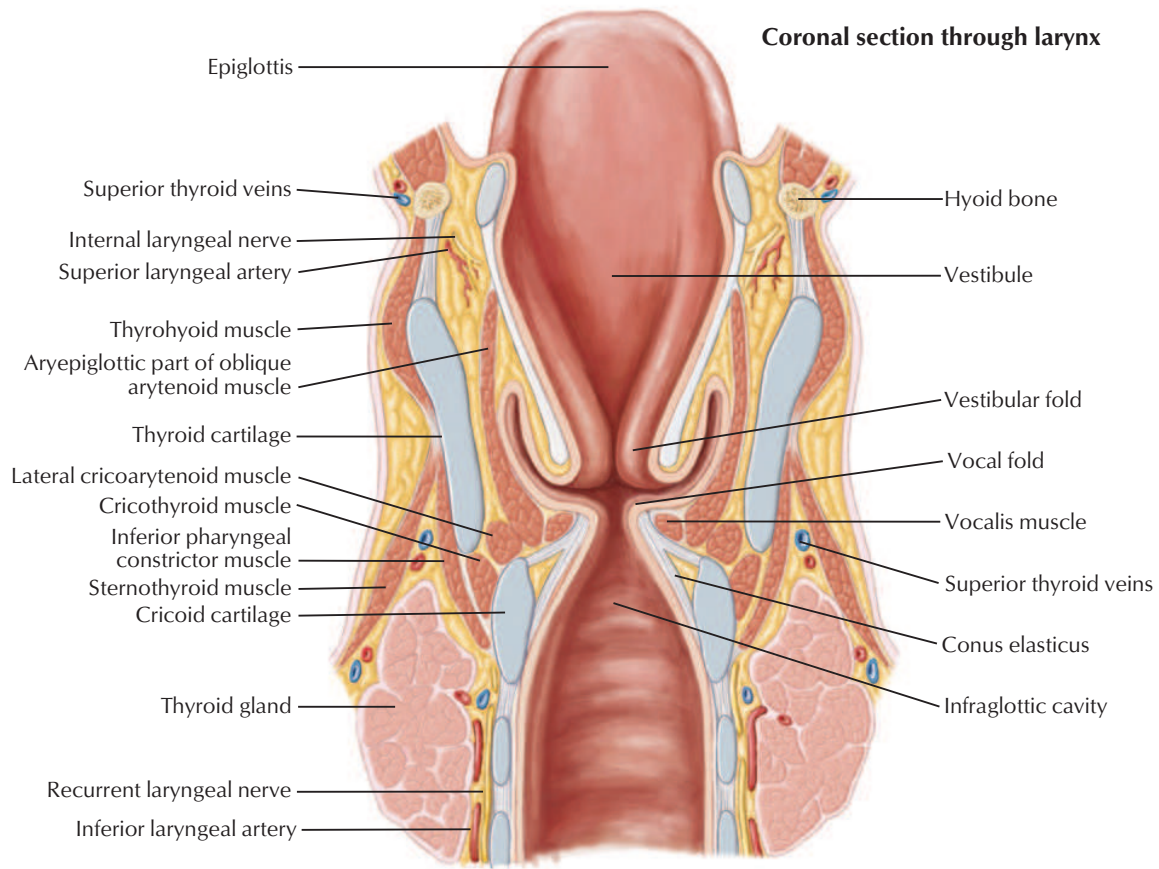

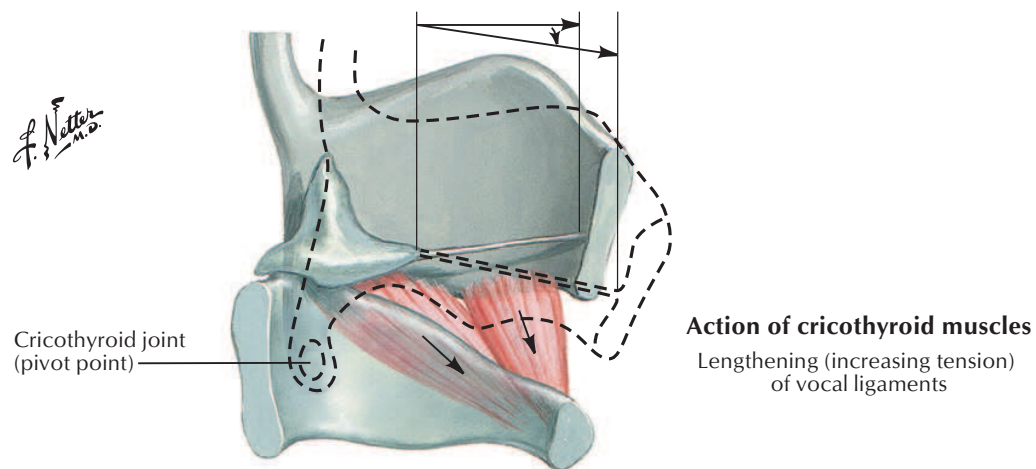

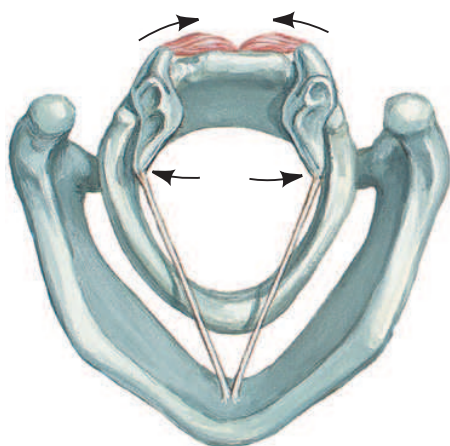

Action of posterior cricoarytenoid muscles
Abduction of vocal ligaments



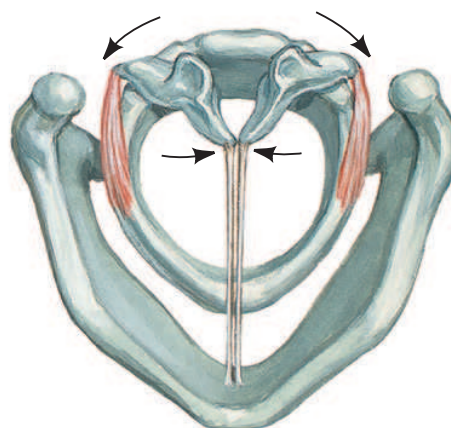

Action of lateral cricoarytenoid muscles
Adduction of vocal ligaments



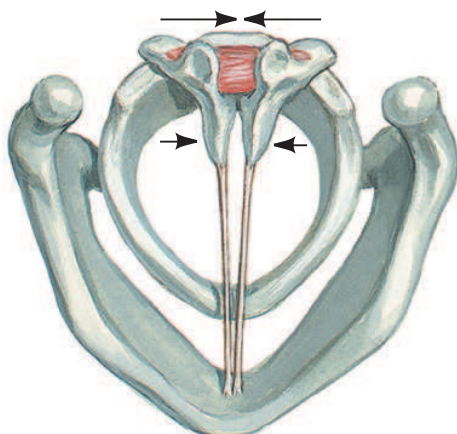

Action of transverse and oblique arytenoid muscles
Adduction of vocal ligaments



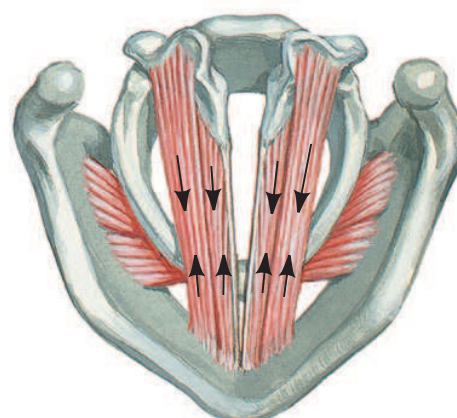

Action of vocalis and thyroarytenoid muscles
Shortening (relaxation) of vocal ligaments