Opened right atrium: right lateral view

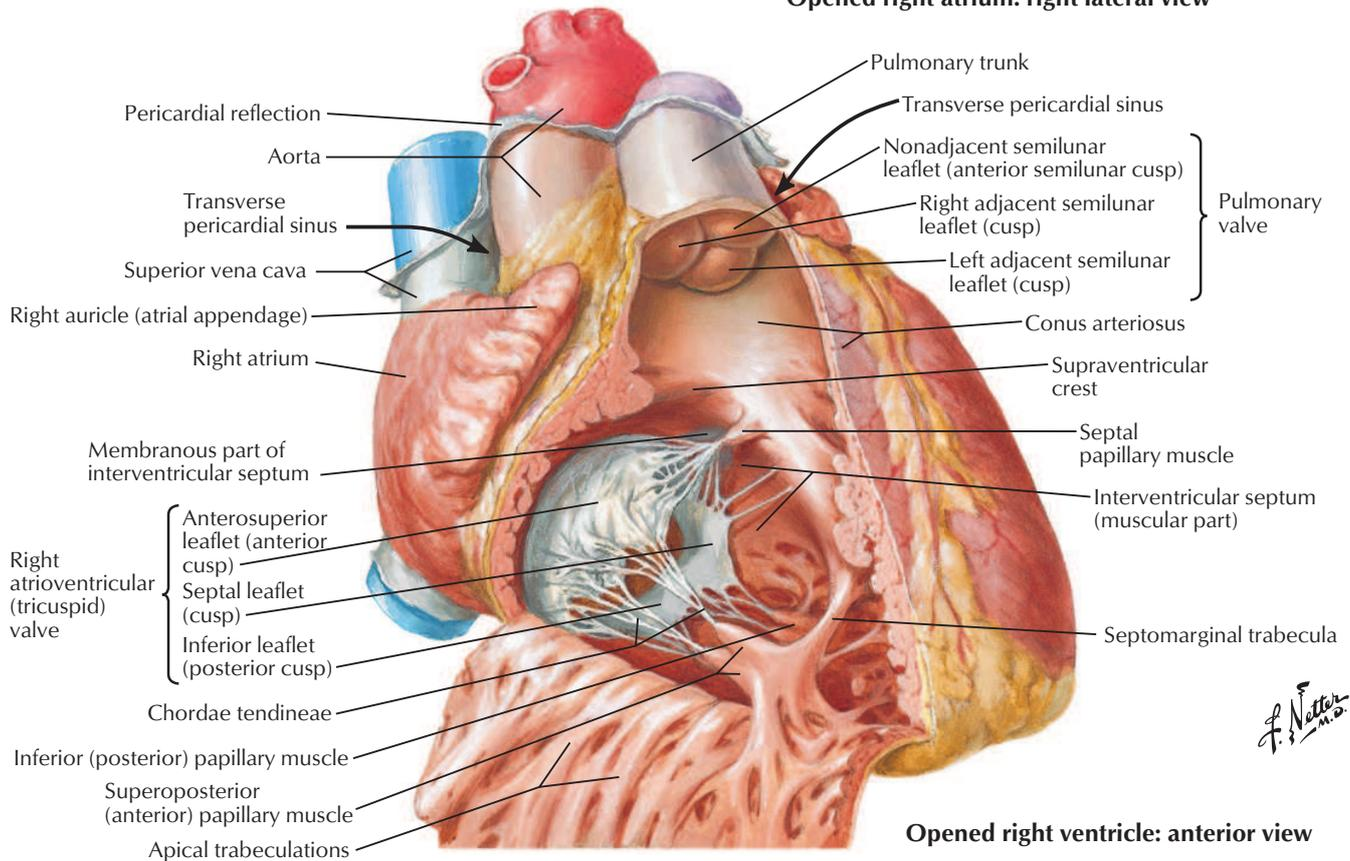

Opened right ventricle: anterior view



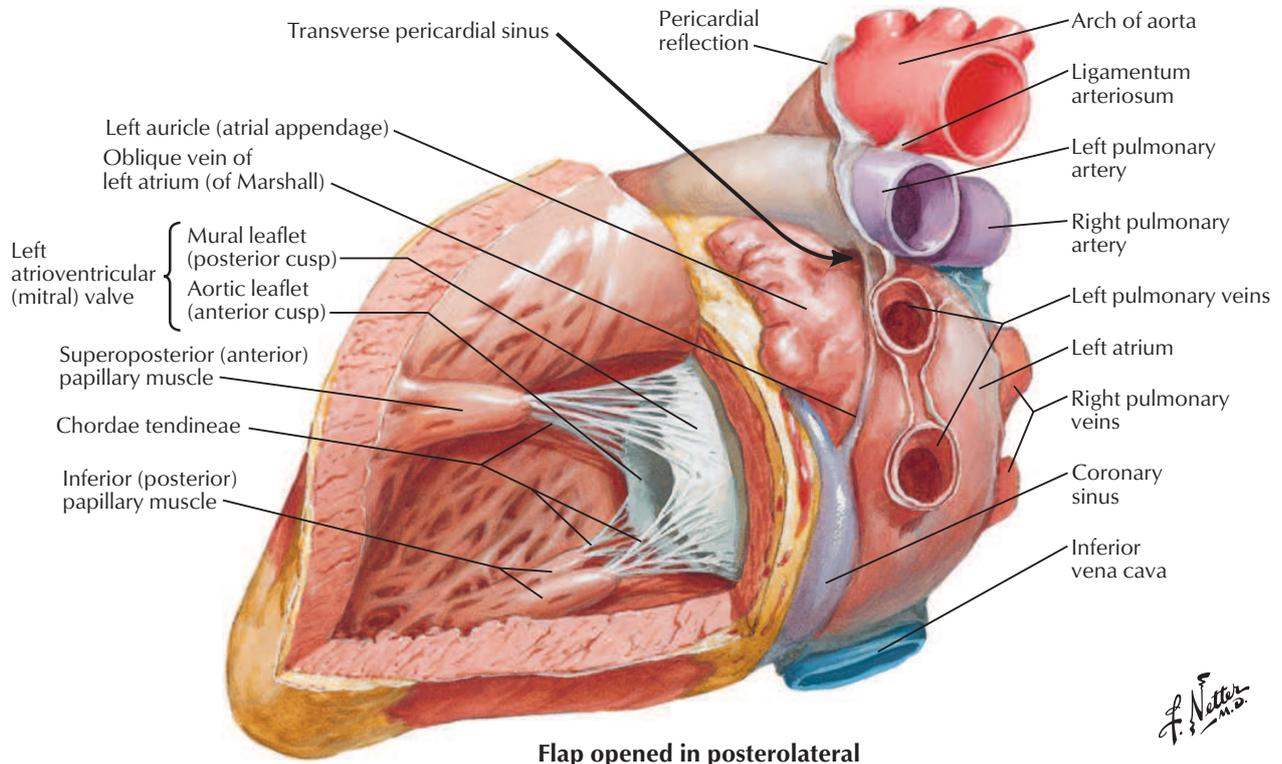

Flap opened in posterolateral wall of left ventricle

*F. Netter M.D.*

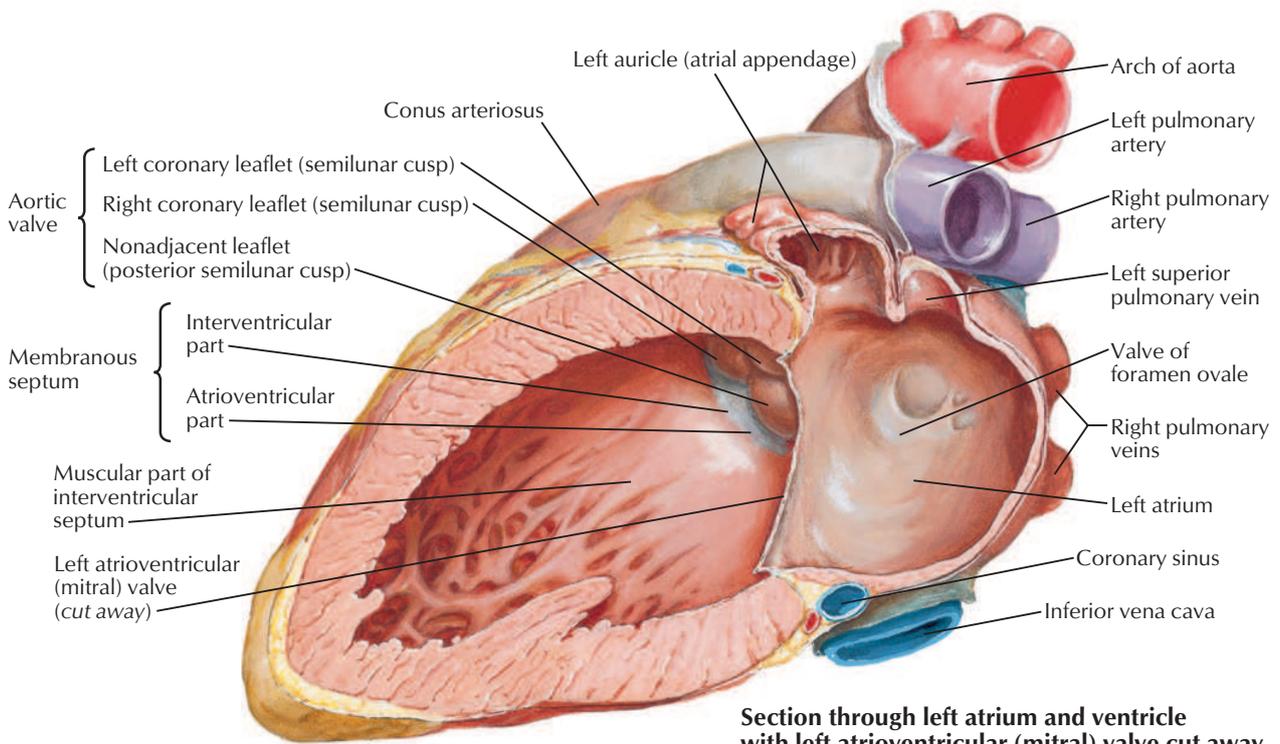

Section through left atrium and ventricle with left atrioventricular (mitral) valve cut away

# Valves and Fibrous Skeleton of Heart



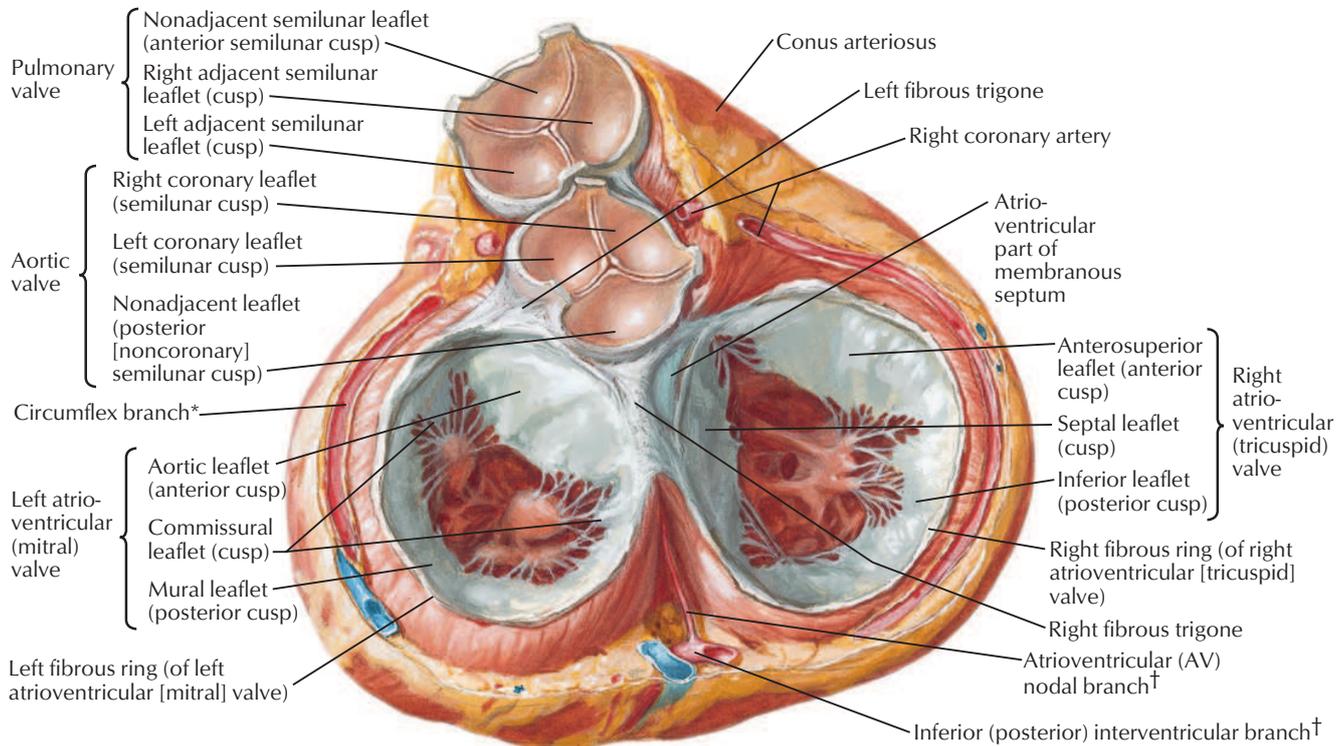

**Heart in diastole:  
viewed from base with atria removed**



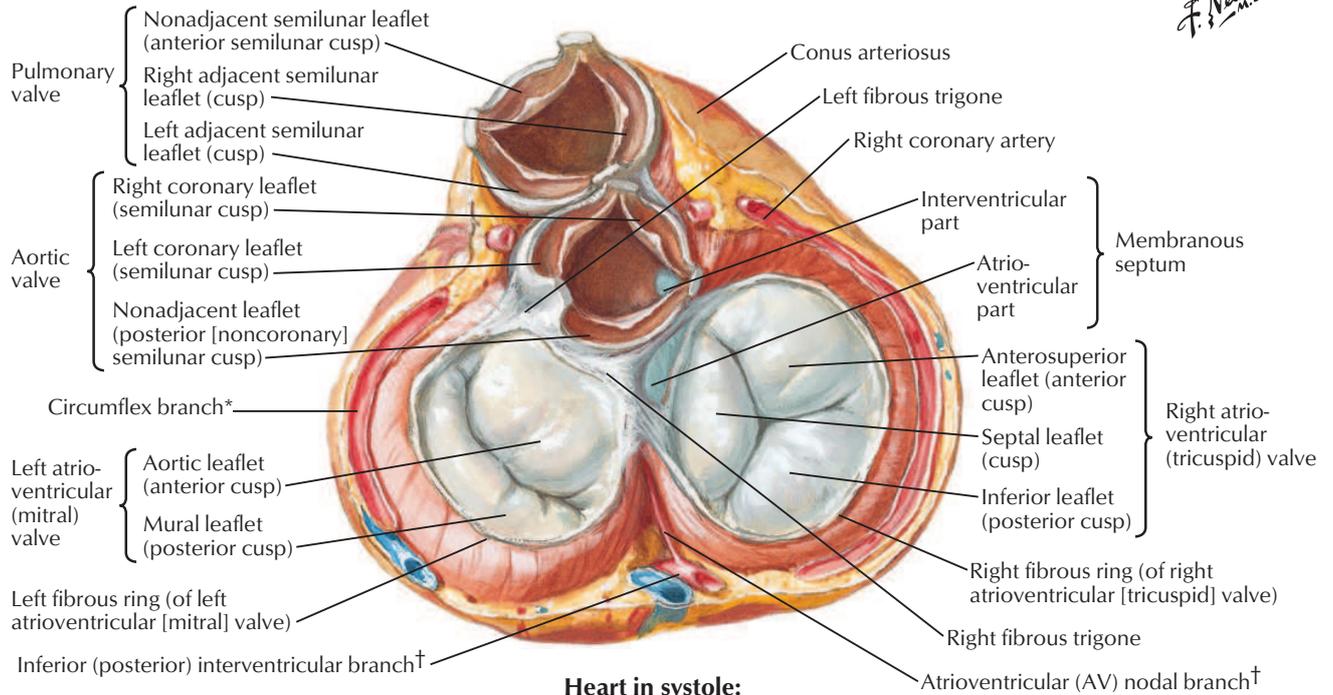

**Heart in systole:  
viewed from base with atria removed**

\*Of left coronary artery  
†Of right coronary artery

F. Netter M.D.



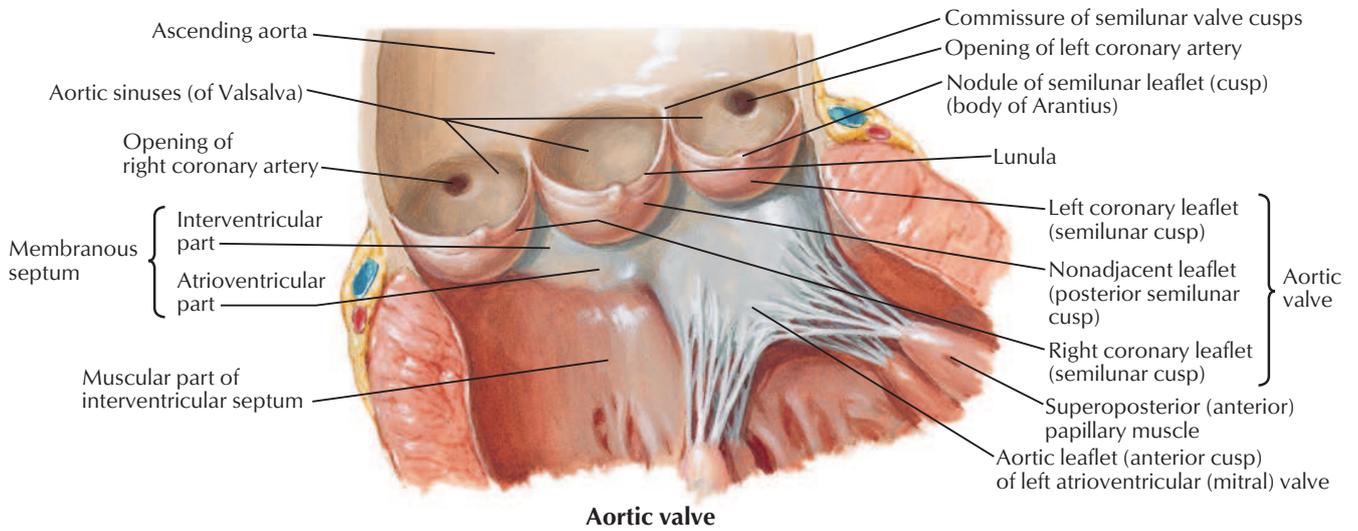

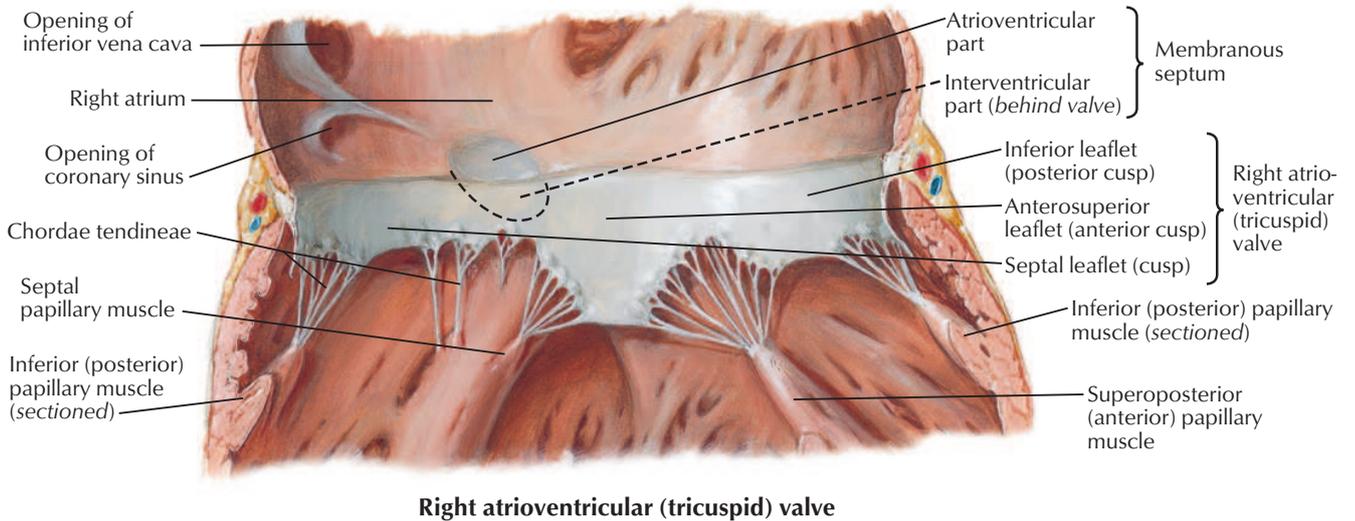

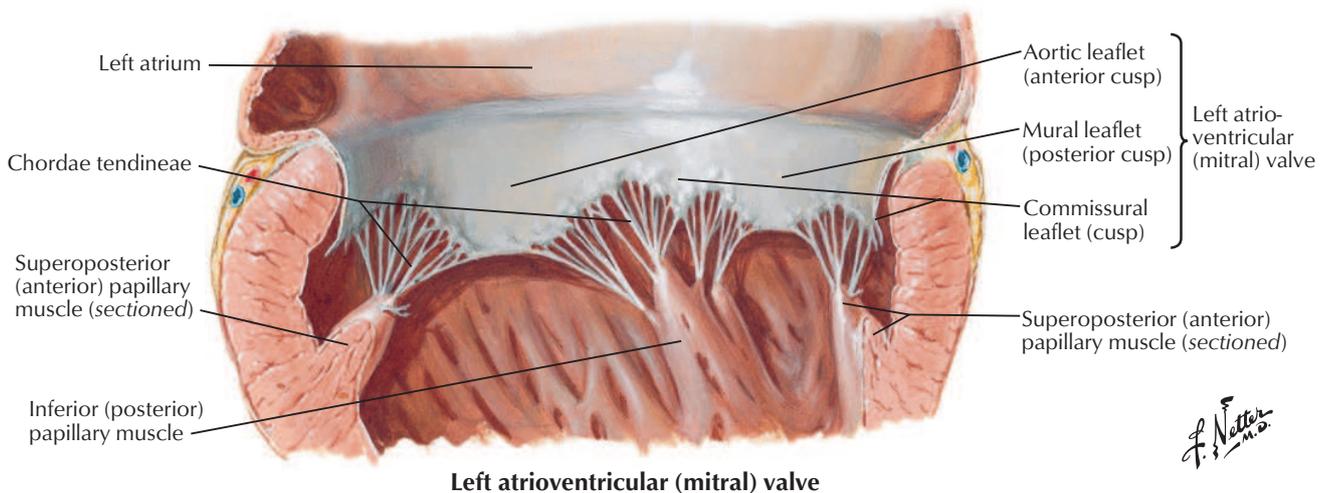

*F. Netter M.D.*

# Atria, Ventricles, and Interventricular Septum

