Coronal view



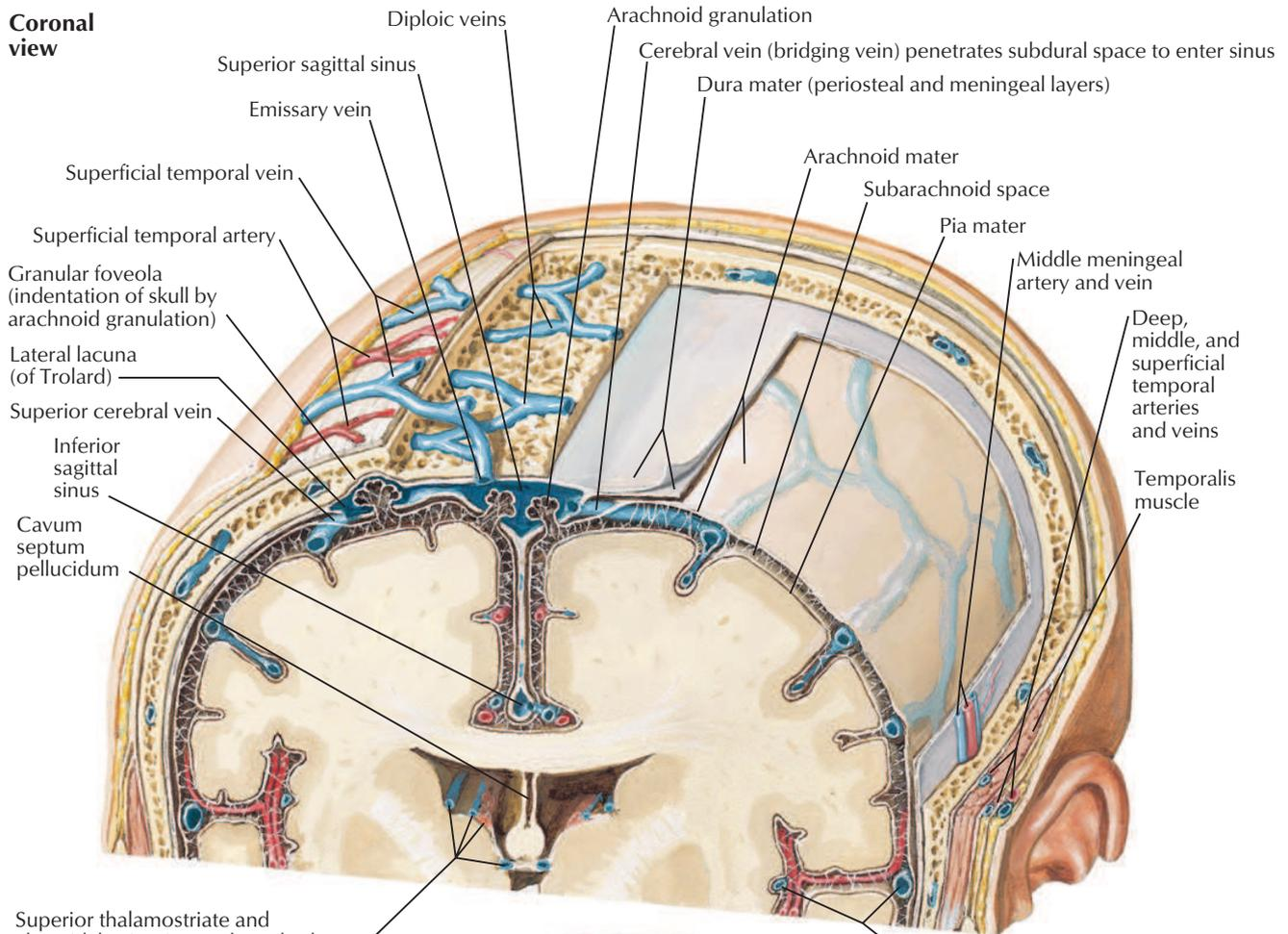

Superior thalamostriate and choroidal veins, internal cerebral veins, and choroid plexus of lateral ventricle

Diploic and emissary veins of skull

Frontal diploic vein

Anterior temporal diploic vein

Deep and superficial middle cerebral veins

Parietal emissary vein

Posterior temporal diploic vein

Occipital emissary vein

Occipital diploic vein

Mastoid emissary vein





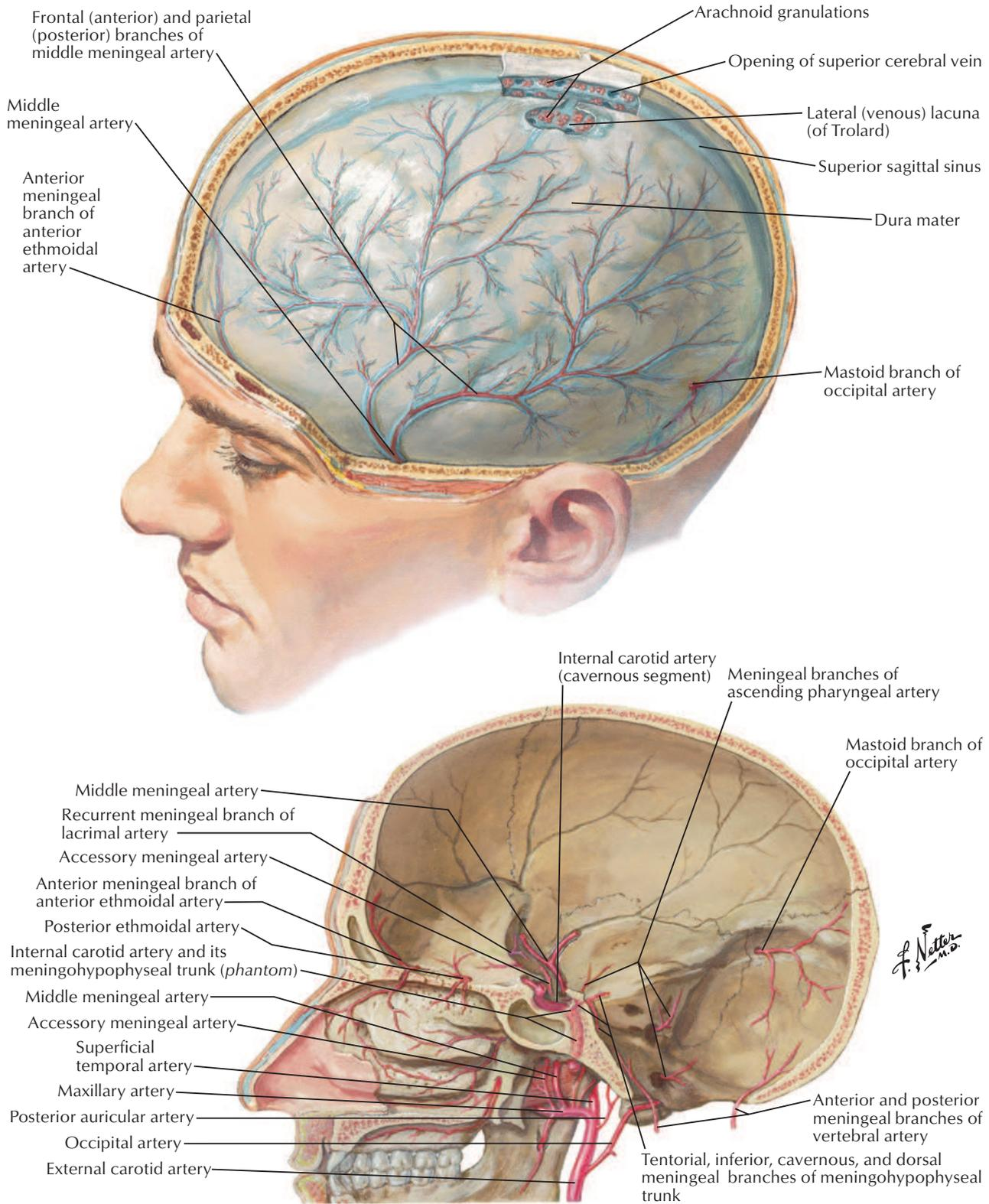

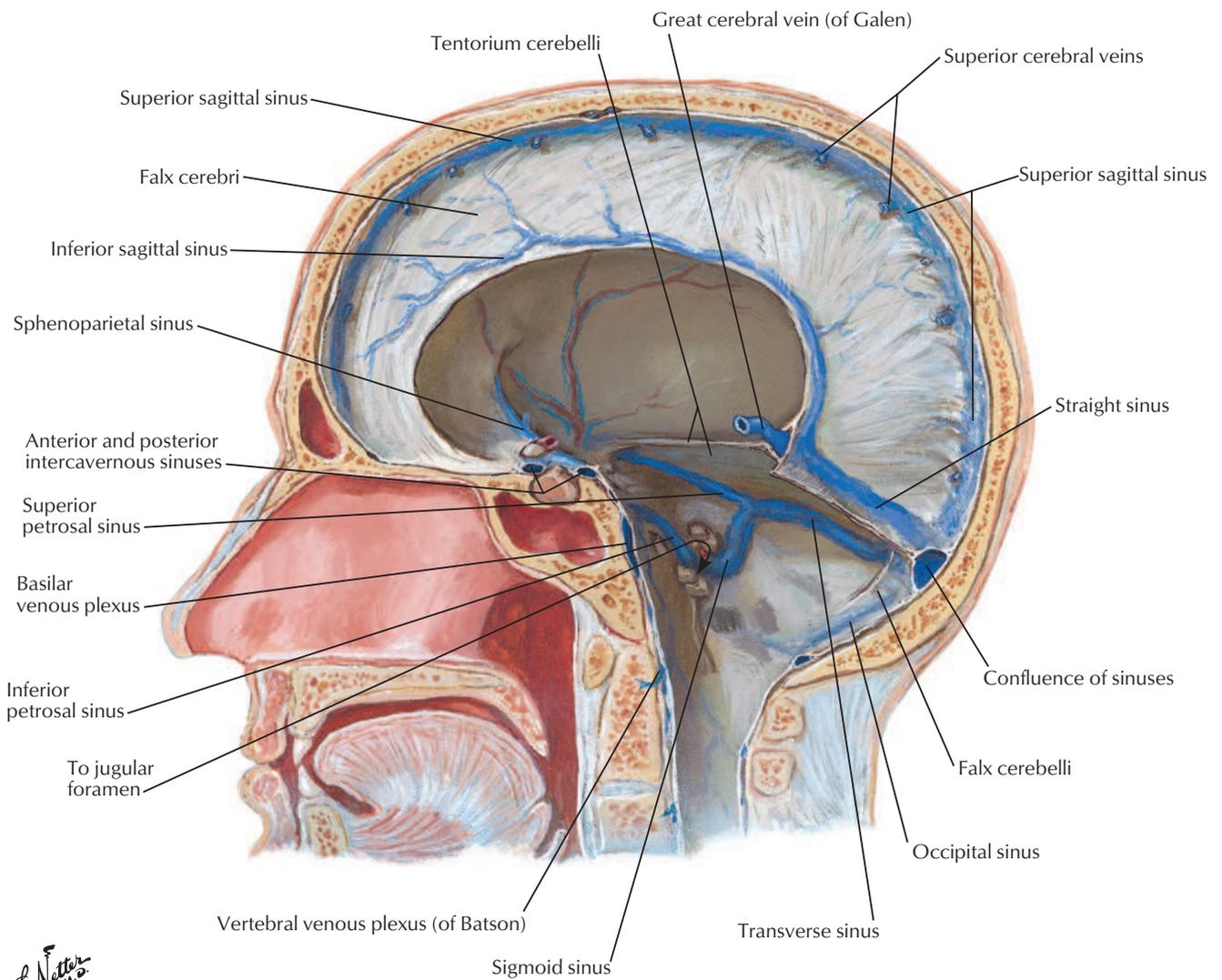

**Skull sectioned horizontally:
superior view**



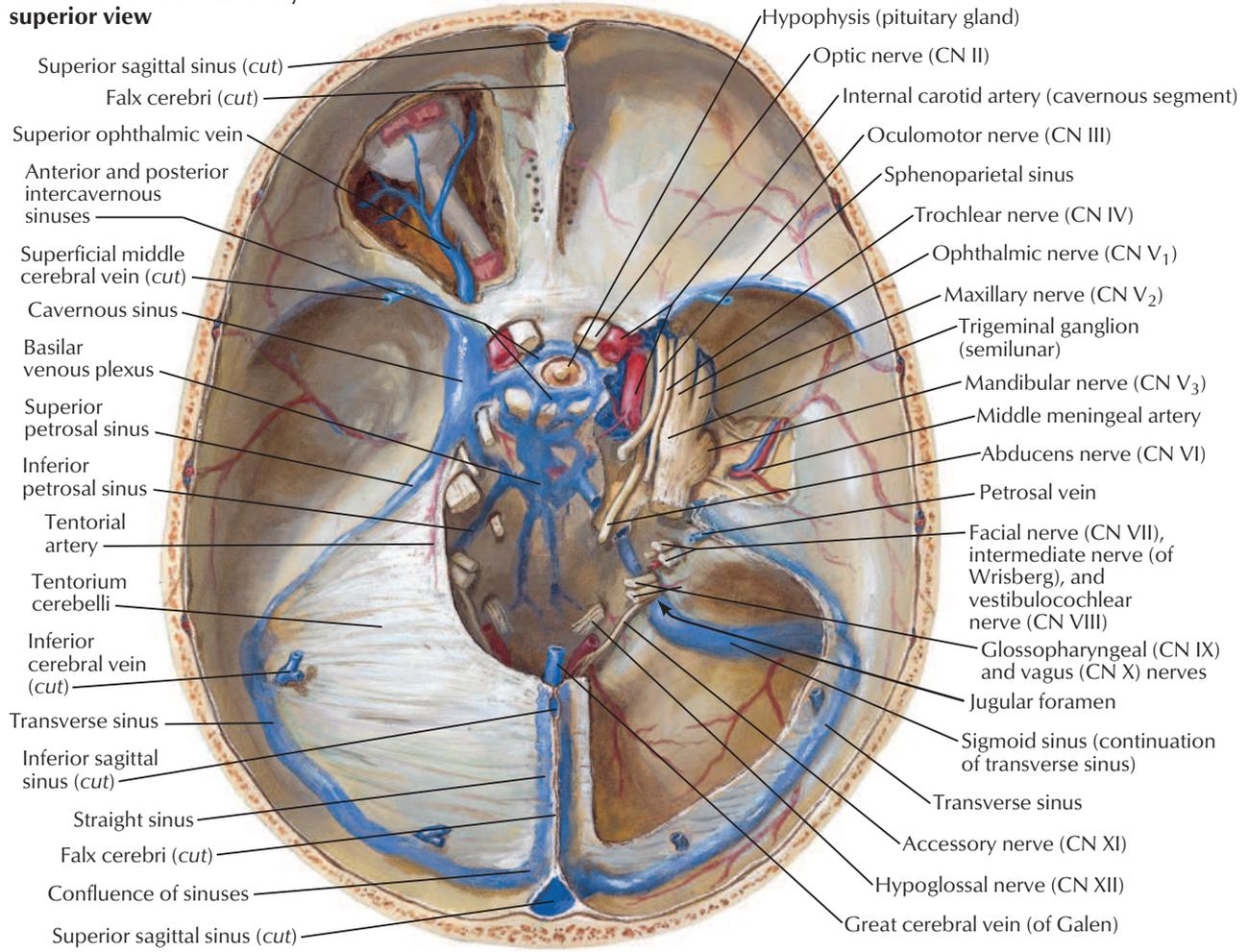

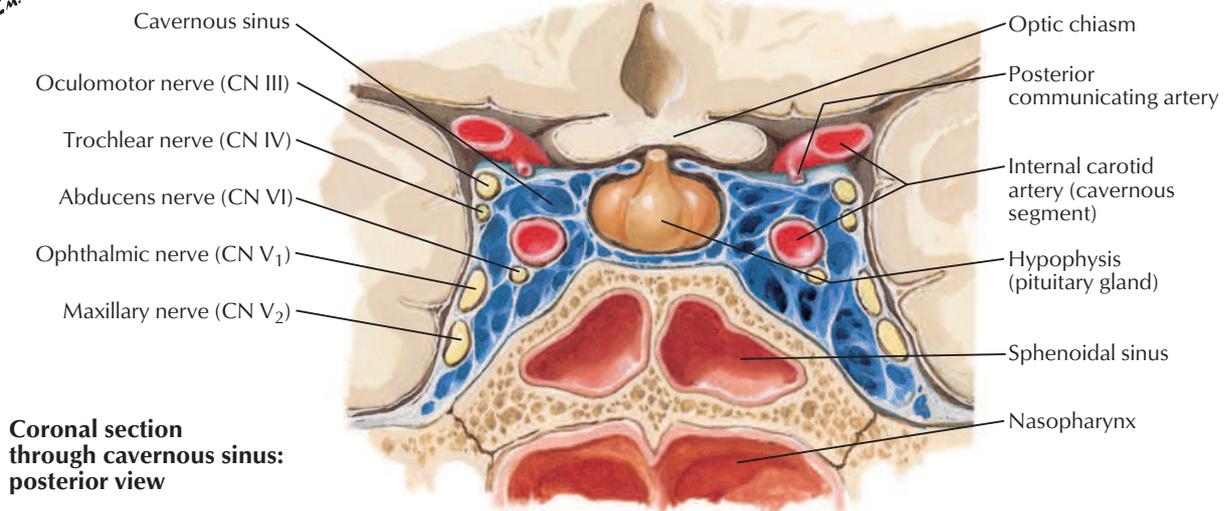

**Coronal section
through cavernous sinus:
posterior view**