Spinal Meninges and Nerve Roots

Posterior view



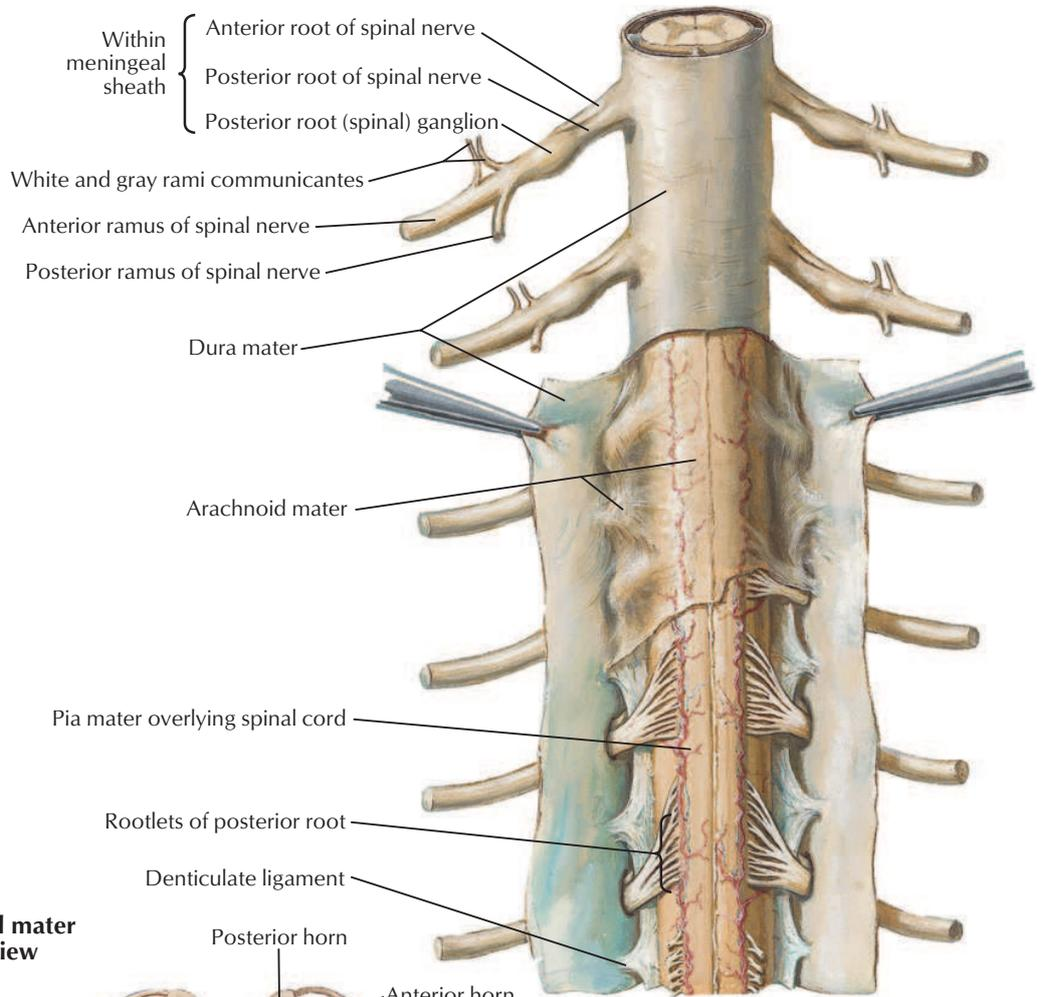

Dura and arachnoid mater removed: anterior view (greatly magnified)



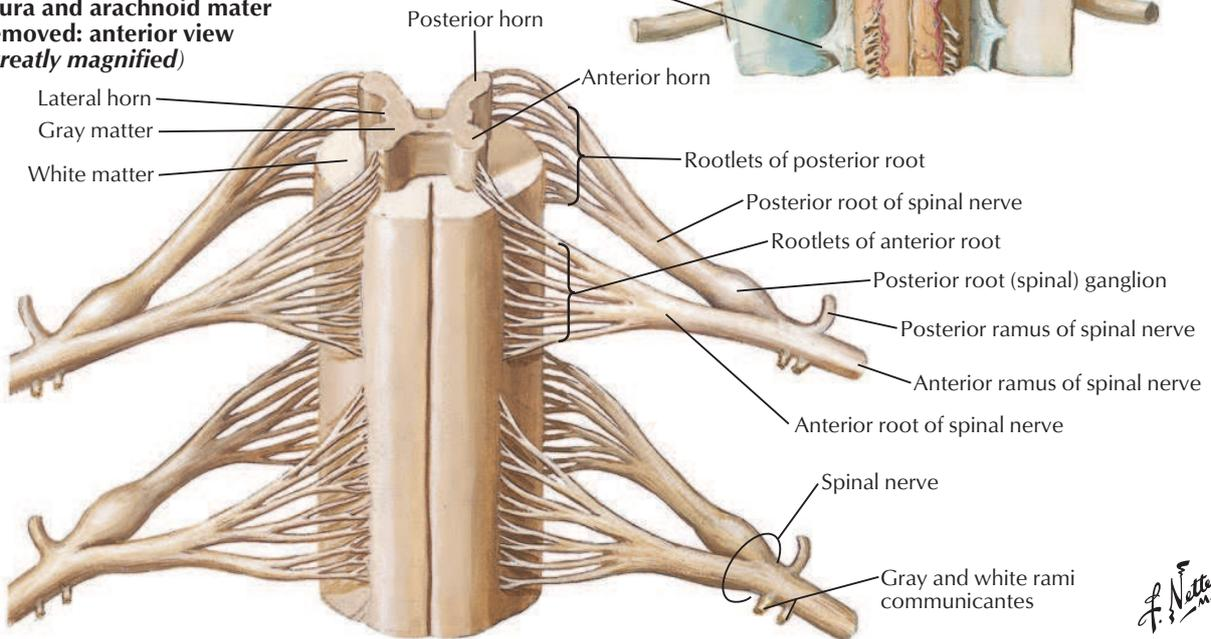

Section through thorax



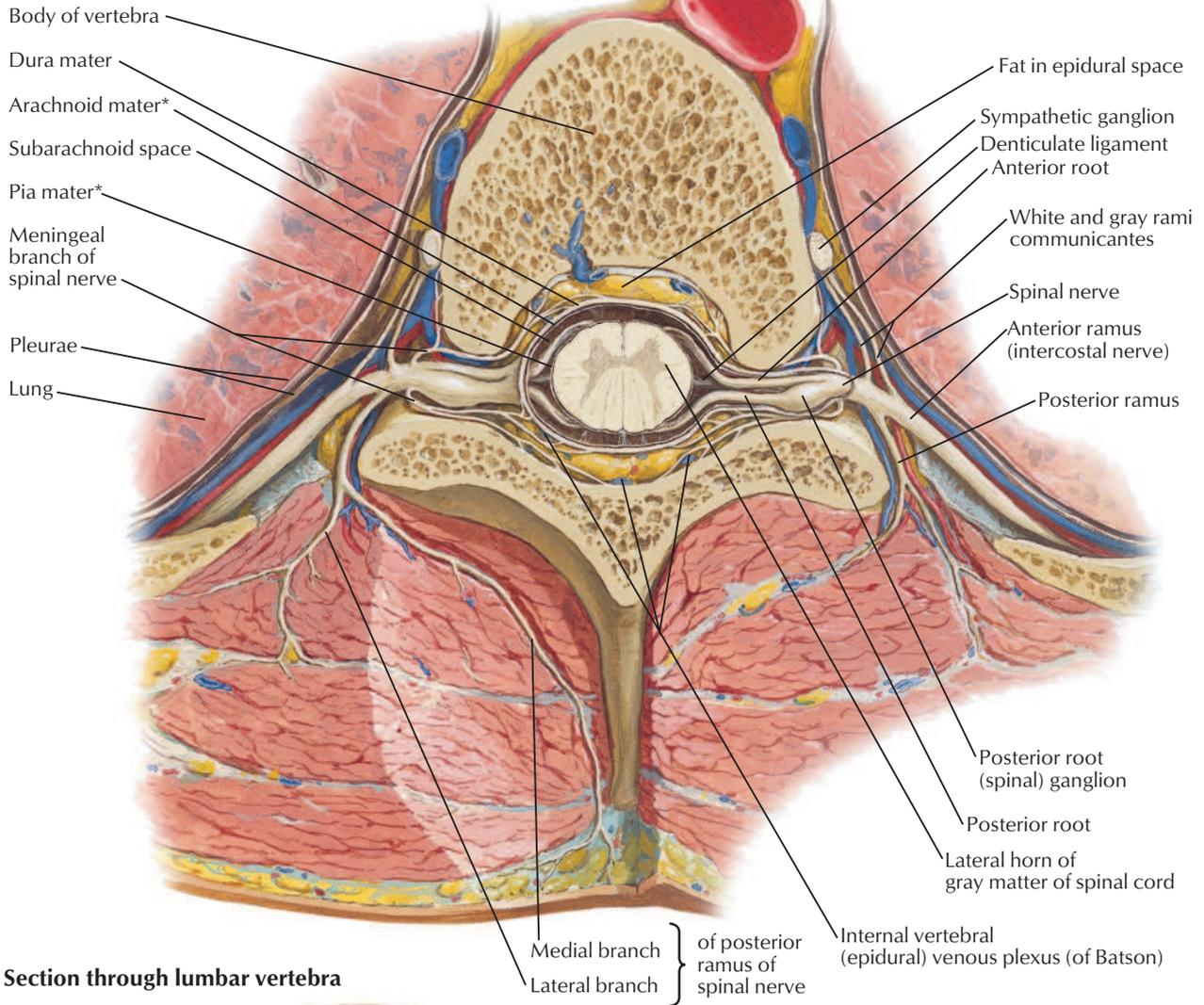

Section through lumbar vertebra

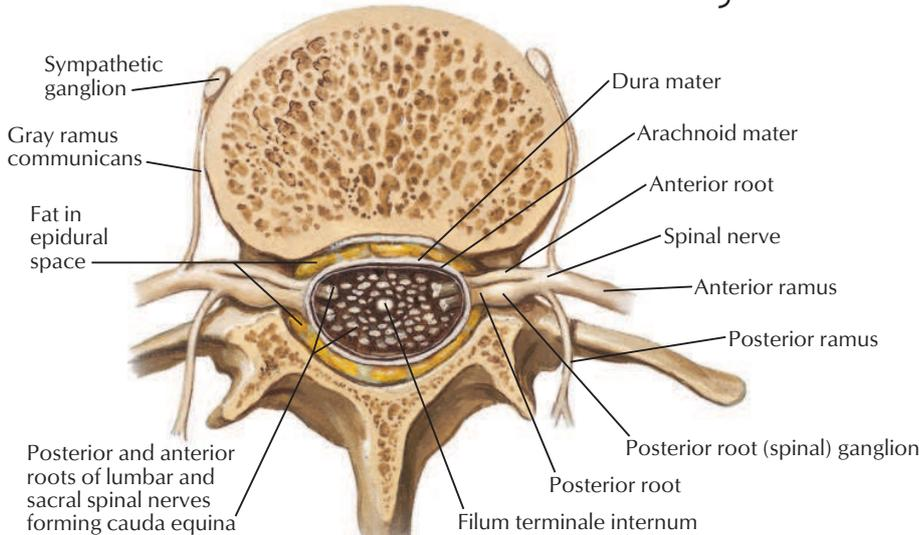

F. Netter M.D.

*Leptomeninges

Arteries of Spinal Cord: Schema





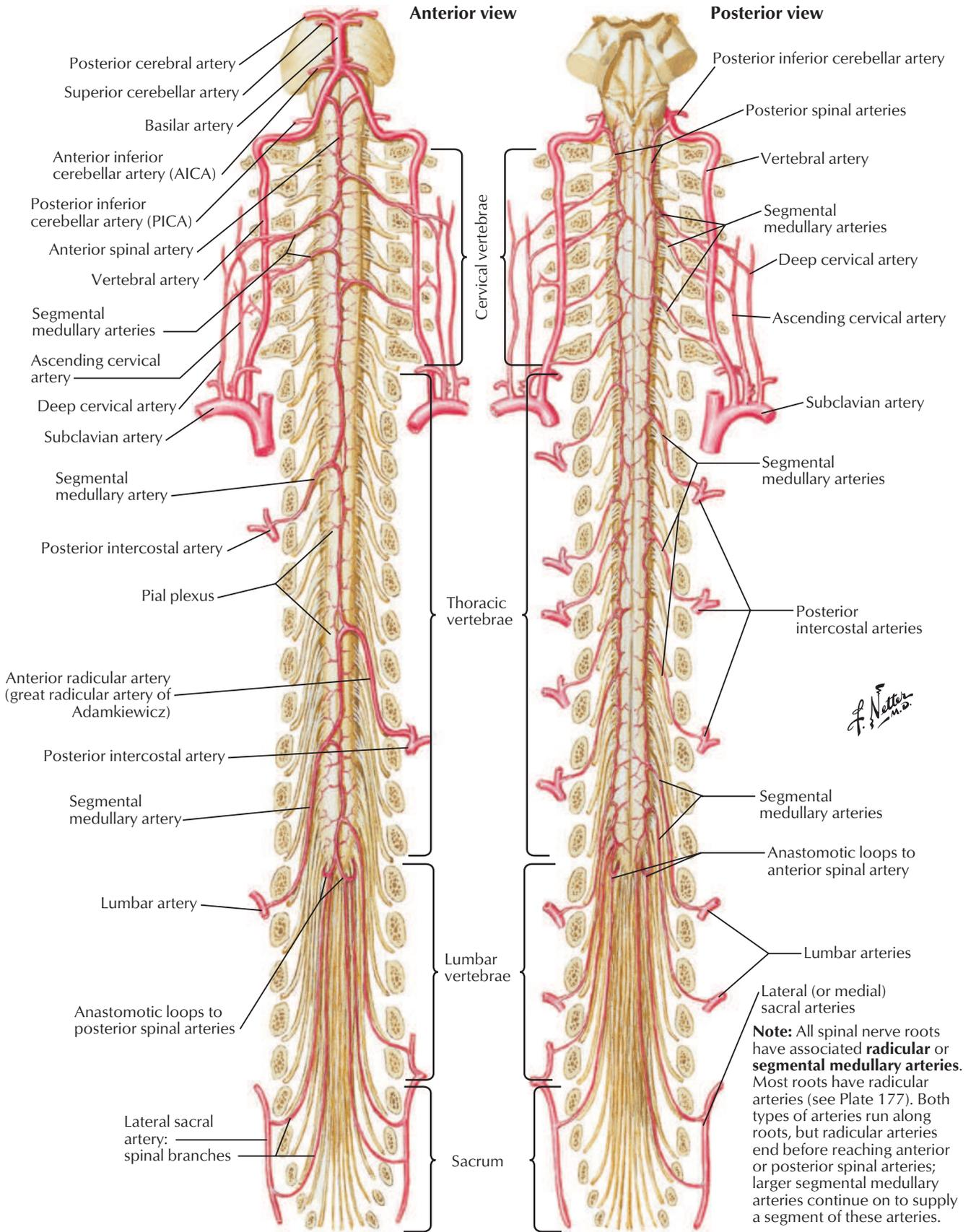

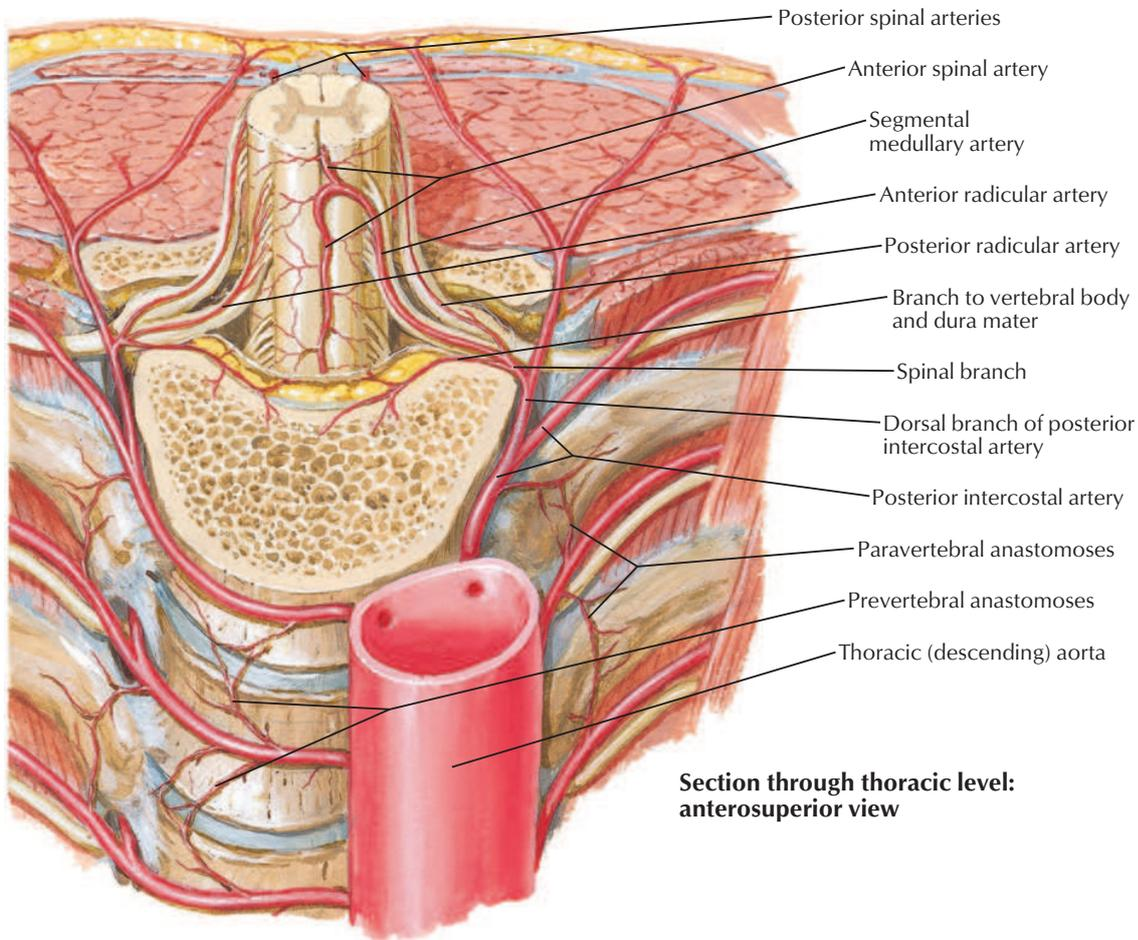

Section through thoracic level: anterosuperior view

F. Netter M.D.



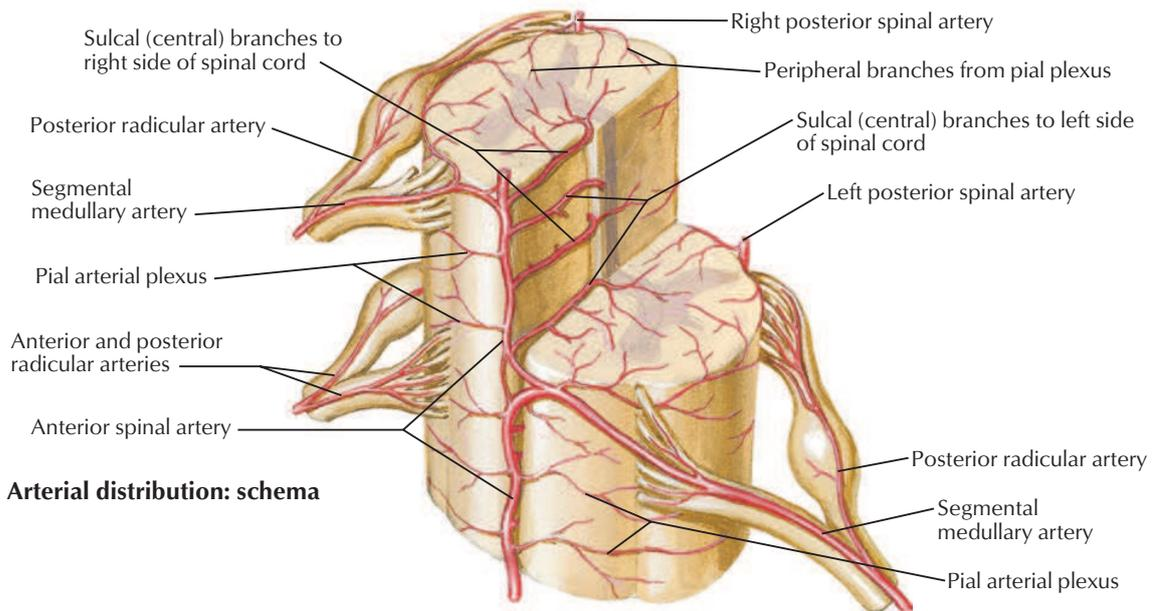

Arterial distribution: schema

Veins of Spinal Cord and Vertebral Column

