Posterolateral view

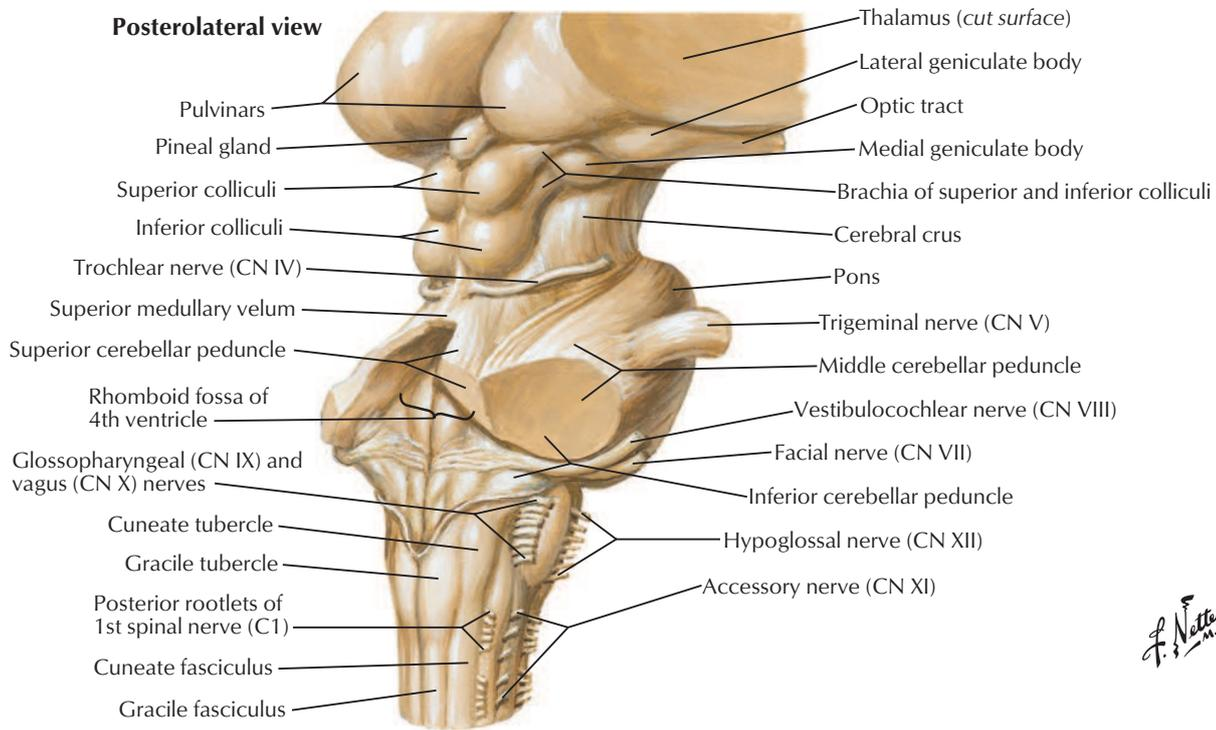

F. Netter M.D.

Anterior view

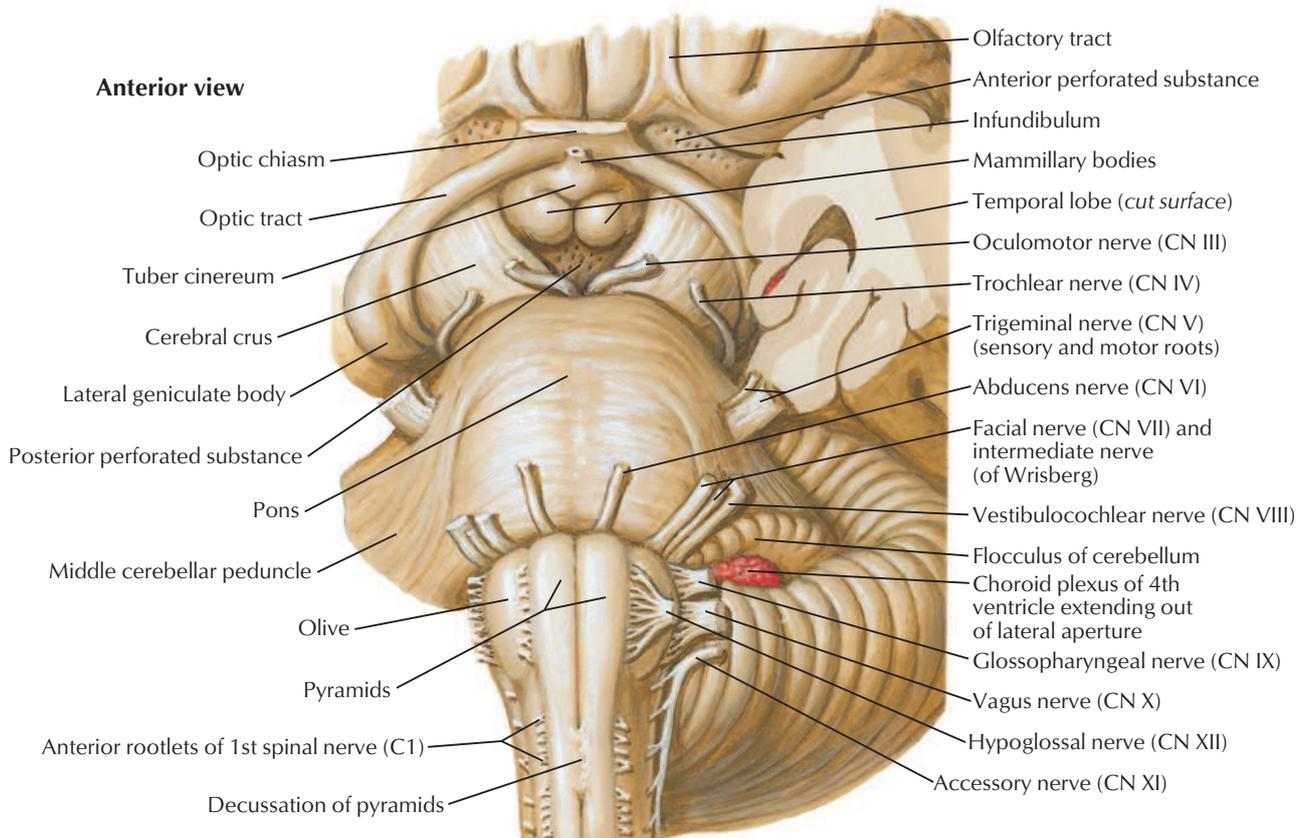

Posterior view



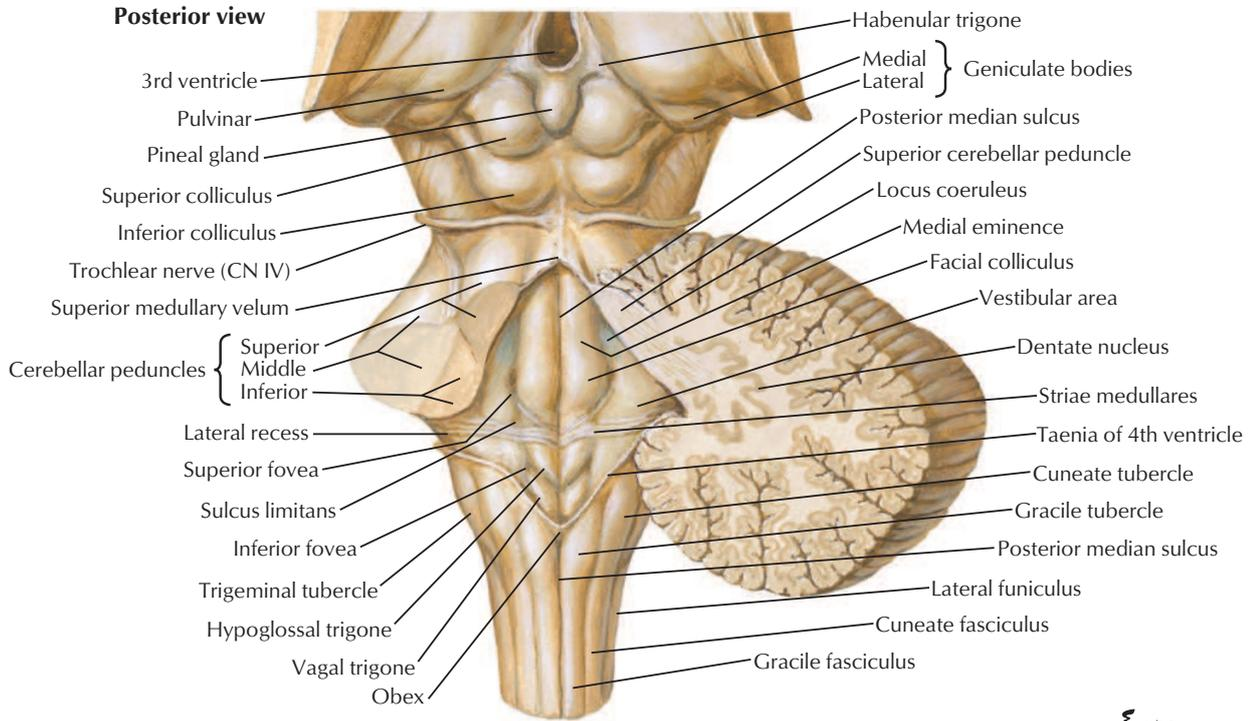

Median sagittal section



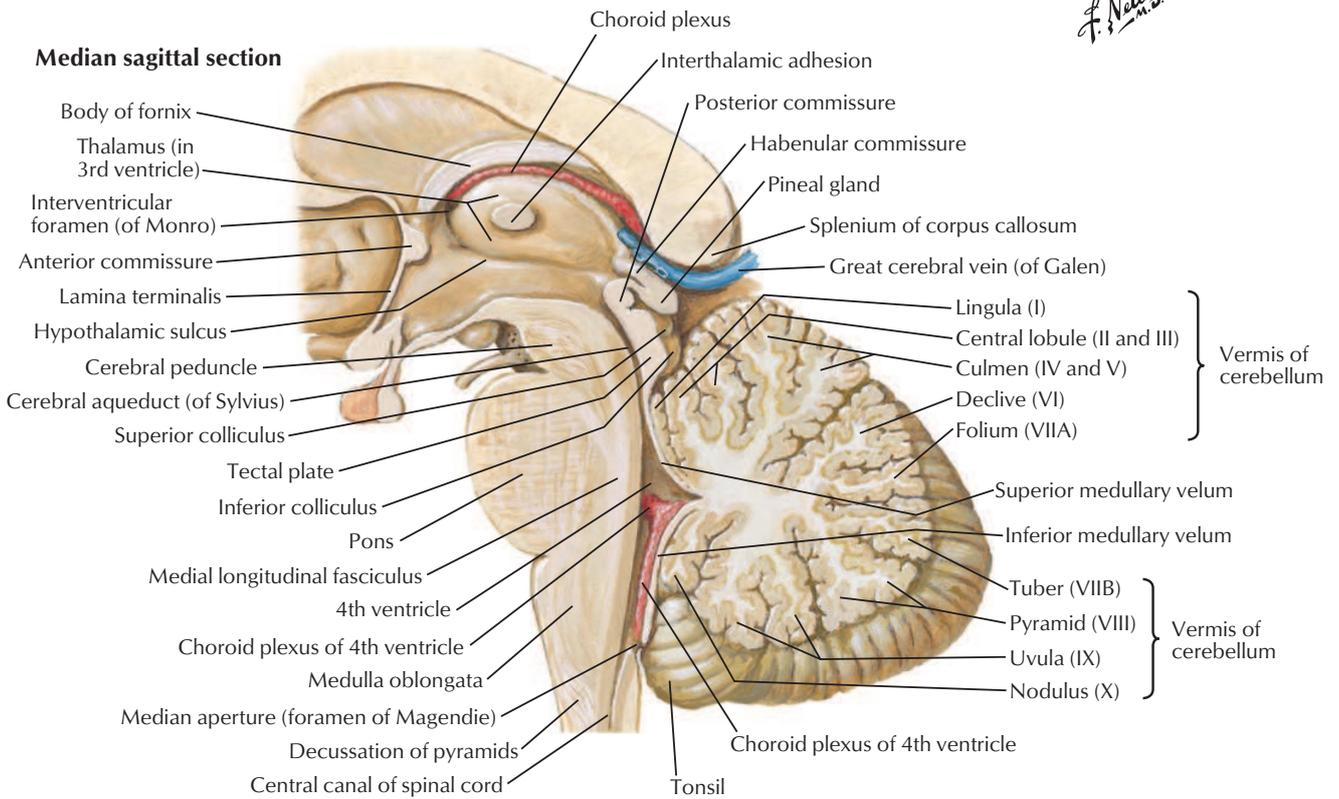

F. Netter M.D.

