BONE



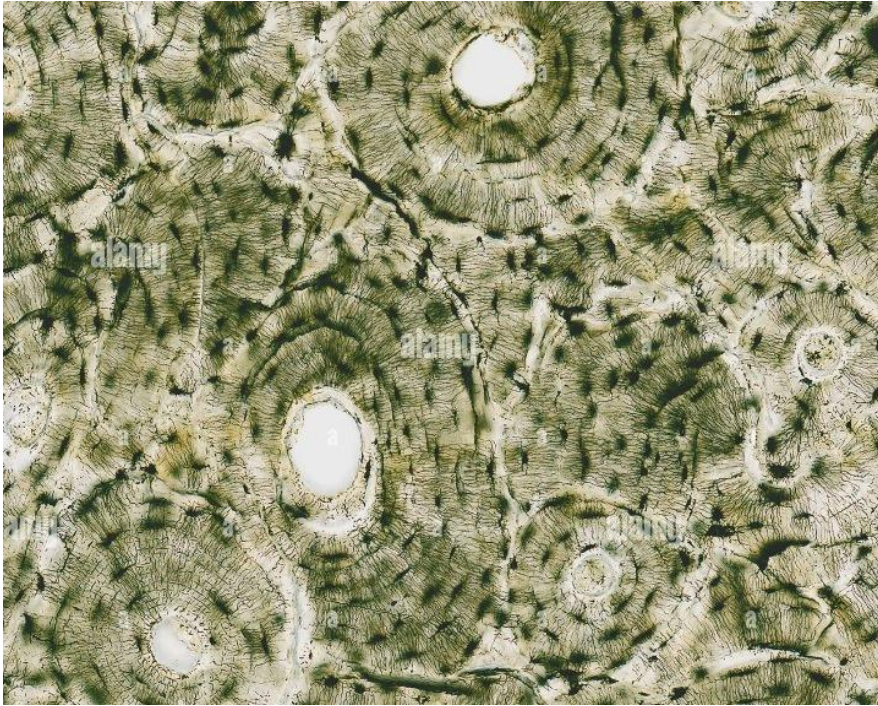

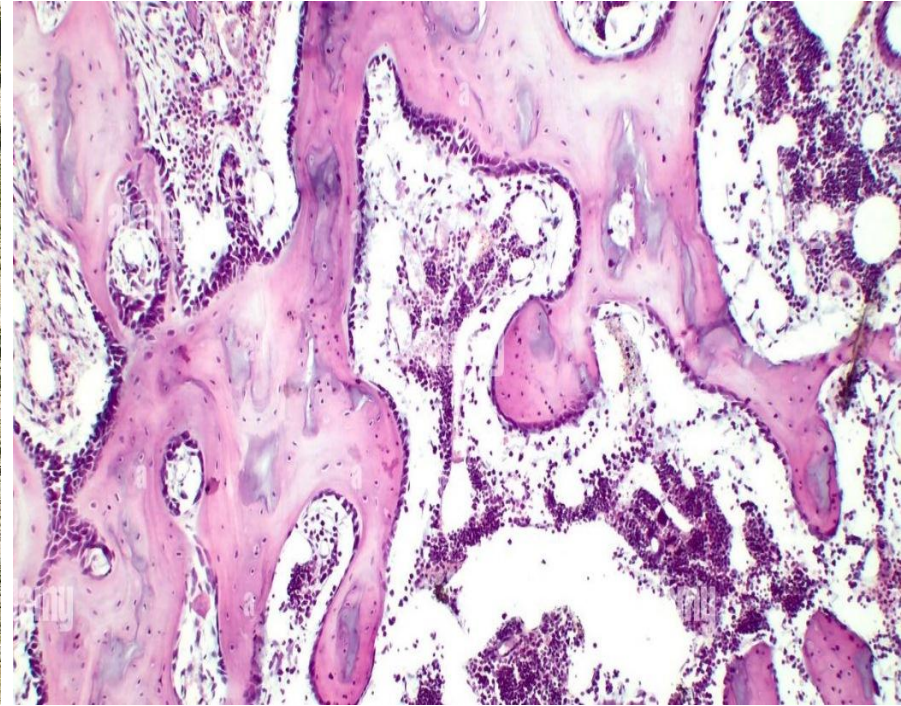

By

Dr. Heba Sharaf Eldin

Associate Professor of Histology & Cell Biology

LEARNING OUTCOMES

1. Describe the **structure** of bone tissue.
2. Recognize **different types** of bone cells.
3. Illustrate **functions** of different types of bone cells.
4. Recognize the histological structure of **different types** of bone.

Bone

Is a specialized connective tissue (supporting C.T.) whose extracellular matrix **is calcified** (*hard in consistency*).

Function:

- Bone **supports** soft tissues and **protects** vital organs of the body e.g. brain & thoracic cage.
- Bone serves as **levers** for the muscle attached to them, allows movement of the body .
- Bone serves as **storage site** for calcium and phosphate (maintains blood calcium level).
- Bone contains bone marrow, which act as a haemopoietic organ (**blood cells formation**).

Structure of Bone Tissue

Covering layers

- ✓ Periosteum
- ✓ Endosteum

Extracellular matrix

- ✓ Inorganic component
- ✓ Organic component
 - Collagen fibers (type I)
 - Ground substance

Bone cells: 4 cells

- ✓ Osteogenic cells
- ✓ Osteoblasts
- ✓ Osteocytes
- ✓ Osteoclasts

Bone covering

□ Periosteum:

Cover the outer surface of bone. It is composed of 2 layers:

Outer fibrous layer:

- Formed of **dense C.T** (collagen fibers with fibroblasts & blood vessels).
- **Bundles of collagen fibers** called perforating or **Sharpey's fibers** extend from the fibrous layer of periosteum and penetrate the bone matrix binding the periosteum to bone and prevent its separation.

Inner cellular layer :composed of **osteoprogenitor (osteogenic)** cells that differentiate into osteoblasts.

□ Endosteum:

- It lines all the **internal surfaces or cavities** within the bone.
- It is composed of a single layer of **osteogenic cells** and **little connective tissue**.

Functions: Bone nutrition, growth & repair.



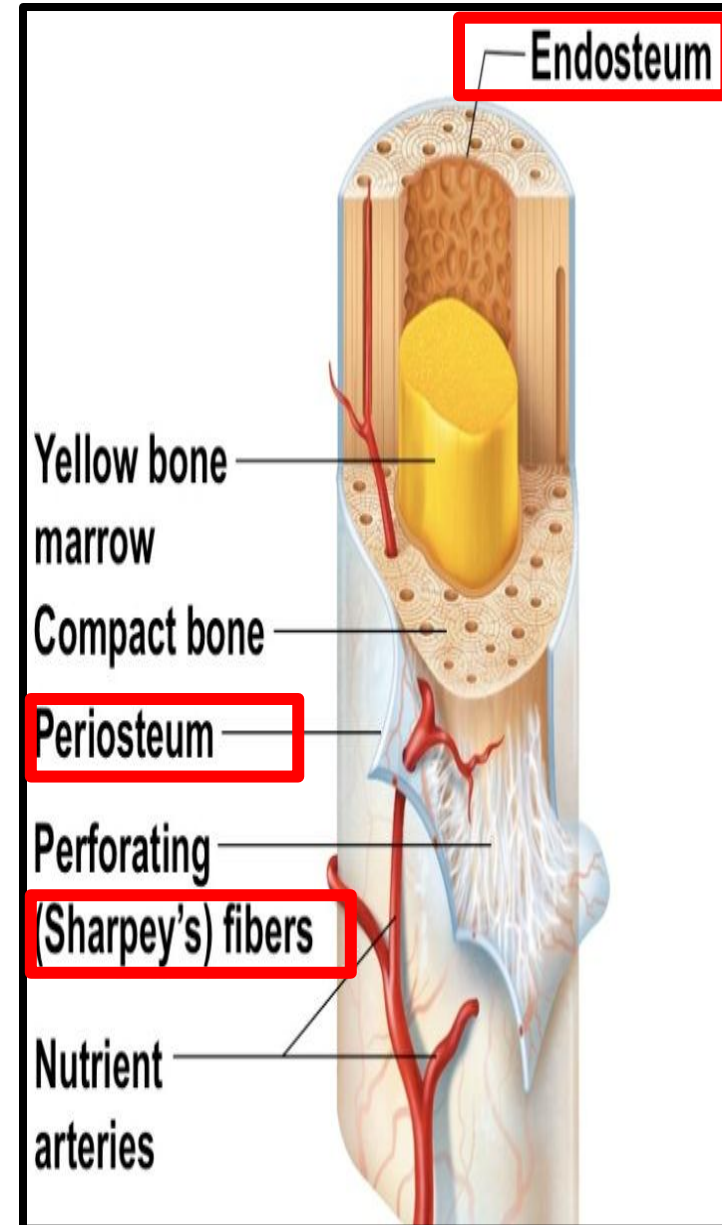

Bone matrix

Inorganic Components:

It constitutes about 50% of the dry weight of bone.

It is composed of :mainly:

- calcium phosphates (in the form of **hydroxyapatite crystals**)
- calcium carbonates.

Few other ions as: sodium- magnesium

Organic Components:

it is composed of:

☐ **Fibers :**

Collagen type I forms 90% of the organic portion so the bone matrix is highly acidophilic.

☐ **Ground substance**

- Glycosaminoglycans
- Proteoglycans.
- Glycoproteins (**osteonectin**).

➤ The **association** of minerals with collagen fibers during calcification is responsible for the *hardness* and resistance of bone tissue.

Bone cells

1. Osteogenic cells
2. Osteoblasts
3. Osteocytes
4. Osteoclasts



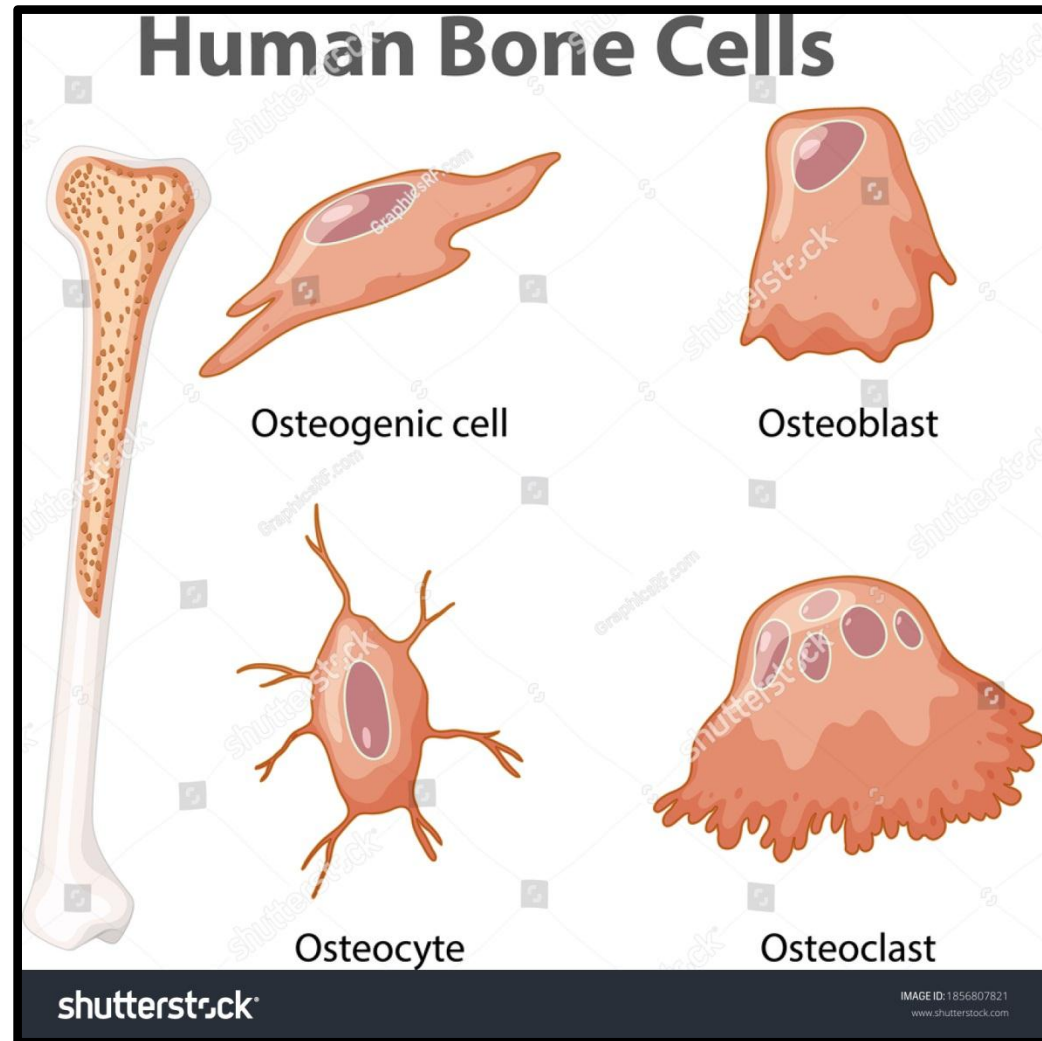

Osteoprogenitor (osteogenic) cells

Stem cell of bone

- **Origin:** undifferentiated mesenchymal cells.
- **Site:** They are present on **bone surfaces** *within* the **periosteum and endosteum**.
- **L/M:** small **spindle-shaped** cells *with pale-stained* nuclei and **basophilic** cytoplasm.
- **E/M:** The cytoplasm contains mitochondria and **free ribosomes and polyribosomes**.
- **Function:** They are the **stem cells** of bone & give rise to **osteoblasts** when stimulated for growth and repair of bone.



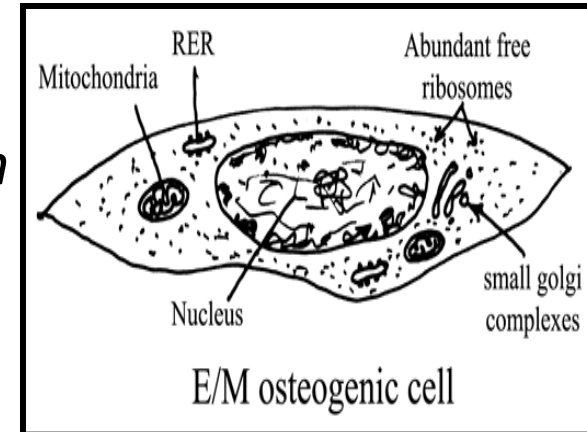

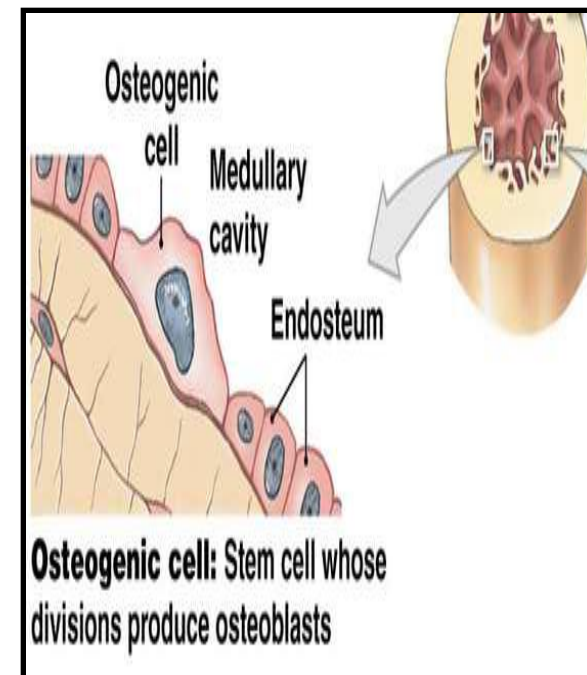

Osteoblasts

Bone forming cells

Origin: Osteogenic cells.

Site: present on the surface of bone, side by side resembling the epithelium.

L/M:

Shape:

-Cuboidal or columnar

-Have **cytoplasmic processes** connecting them together.

Cytoplasm:

Deeply basophilic (rich in rER)

Nucleus:

Rounded, pale, and eccentric.

Once osteoblasts are surrounded by matrix, they become inactive flattened cells with less basophilic cytoplasm called *osteocytes*.

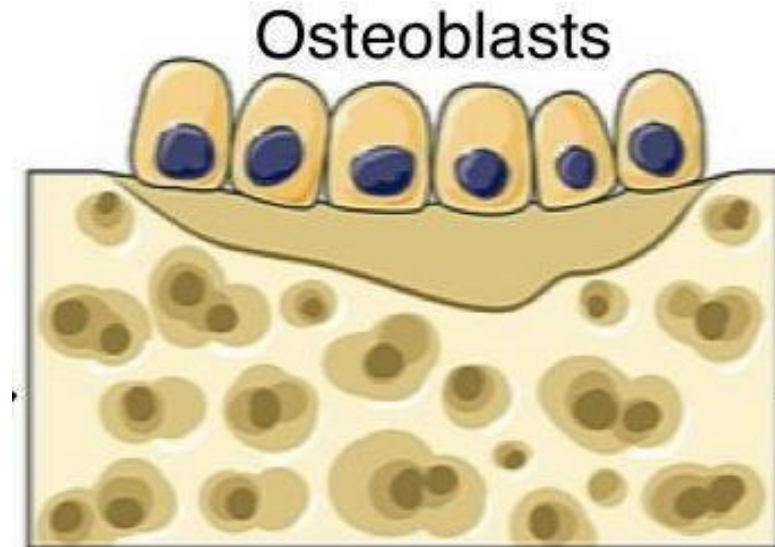

Osteoblasts

E/M:

have the characters of protein synthesizing cells containing:

- many rER
- mitochondria
- prominent Golgi near the nucleus
- nucleus with mostly extended chromatin



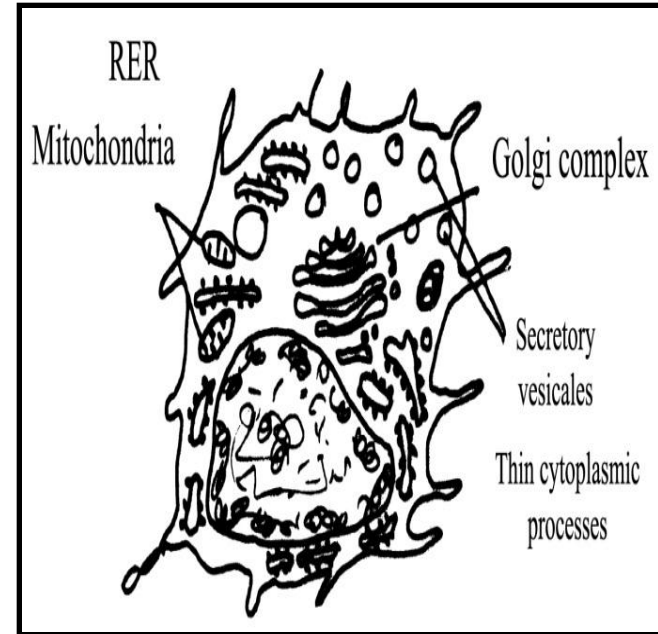

Function: (bone formation):

- Responsible for **synthesis of organic components** of bone matrix which including **type 1 collagen**, proteoglycans, and glycoproteins.
- They have **high alkaline phosphatase enzyme** activity which precipitates calcium salts in the matrix.

Osteocytes

Main & Mature cell

Origin: from **osteoblasts**.

L/M:

- **Shape:**

- Oval and smaller

- Flattened than osteoblasts

- **Cytoplasm:**

- Less basophilic* (less active than osteoblast)

- Low** alkaline phosphatase activity.

- **Nucleus** darker than osteoblasts

Site: **lacunae** within matrix.

There is **one** osteocyte in each lacuna that sends its processes to extend inside thin, cylindrical spaces called **canaliculi** between adjacent lacunae.



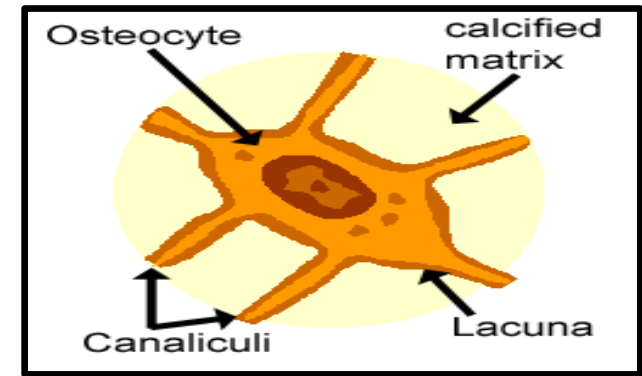

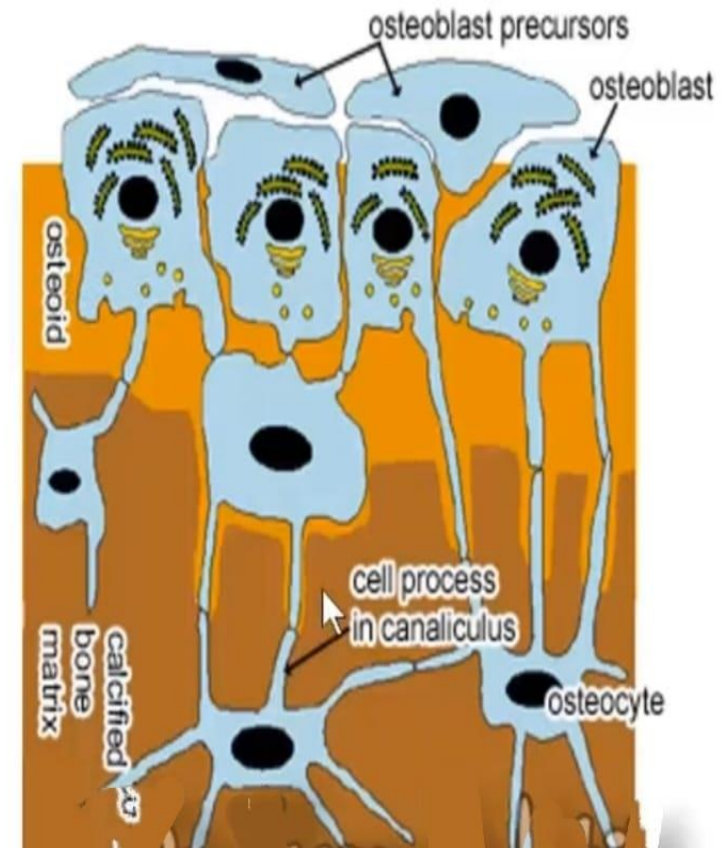

Osteocytes

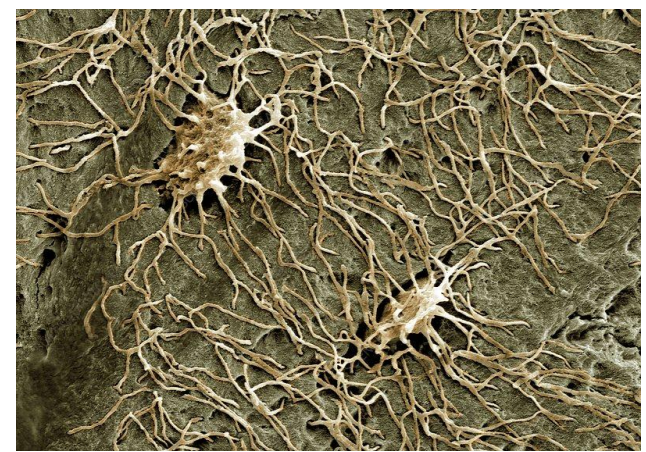

E/M:

- Has less rER
- **Nucleus:** has more **condensed chromatin**.
- **Cytoplasmic processes** of adjacent osteocytes contact with each other inside the **canaliculi** by **gap junctions** through which nutrients can pass from a cell to the other.
- There is a **small amount of extracellular substance** between cells (and their processes) and bone matrix, through this, **exchange** can occur between cells and blood in the nearest blood vessels.

Function:

Osteocytes are involved in **maintenance of bone matrix**.



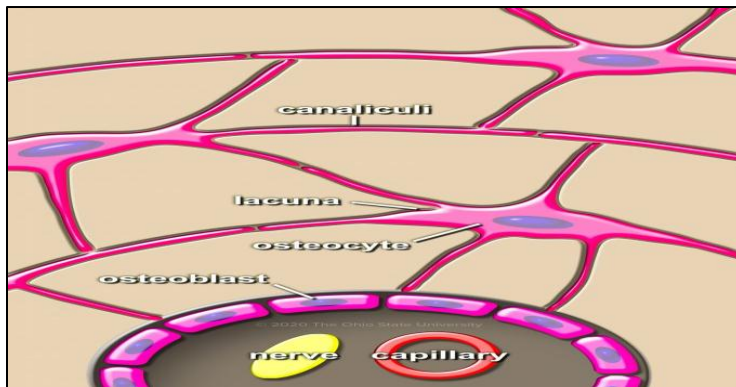

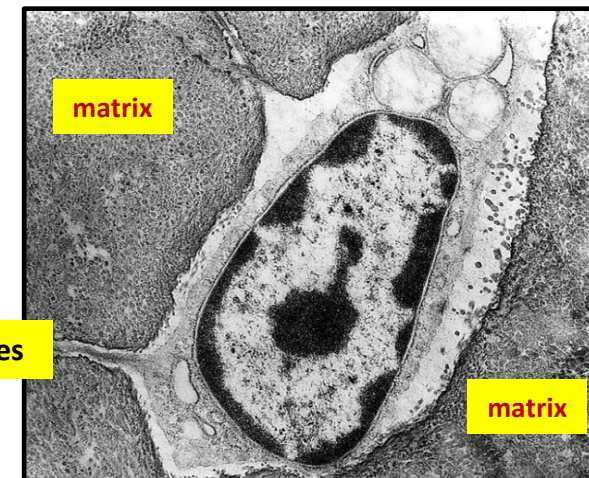

Osteoclasts

Bone macrophages

Origin: fusion of blood monocytes.

Site: present against the surfaces of bone in shallow depressions in the matrix called **Howship's lacunae**.

L/M:

- **Shape:** very large-The surface facing the bone *is irregular*
- **Nuclei:** multinucleated cell (5 -50 nuclei).
- **Cytoplasm:**
-deeply acidophilic-vacuolated.



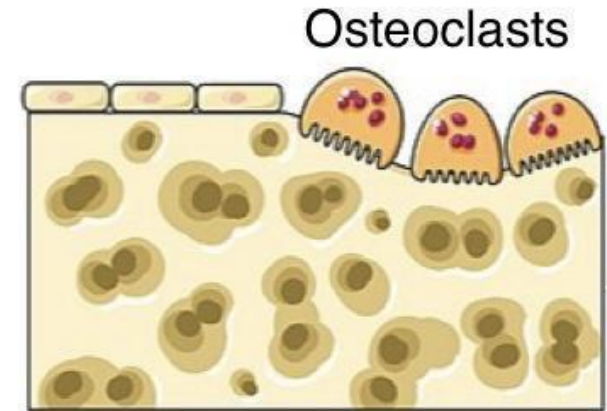

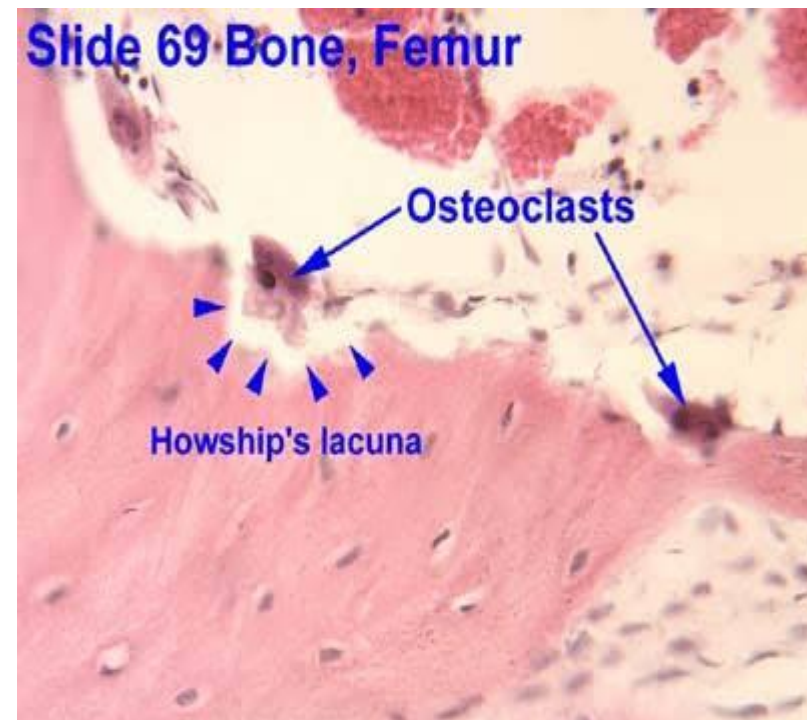

Osteoclasts



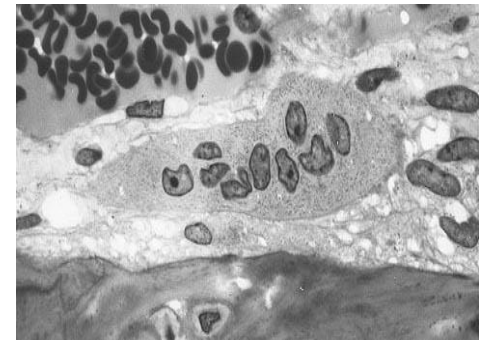

E/M: 4 zones:

1- Ruffled Border: It is deep enfolding of the cell membrane of the surface of the cell facing the bone (**resorption area**)

2- Clear Zone:

-It is a **smooth ring-shaped** area of the cell surrounding the ruffled border rich in actin filaments.

-It creates a **tight adhesion to the bone matrix** necessary for bone resorption.

3- Region of vesicles and vacuoles: just deep to the ruffled border. It contains **lysosomes**

4- The basal zone: contains the nuclei of the cell and other cell organelles



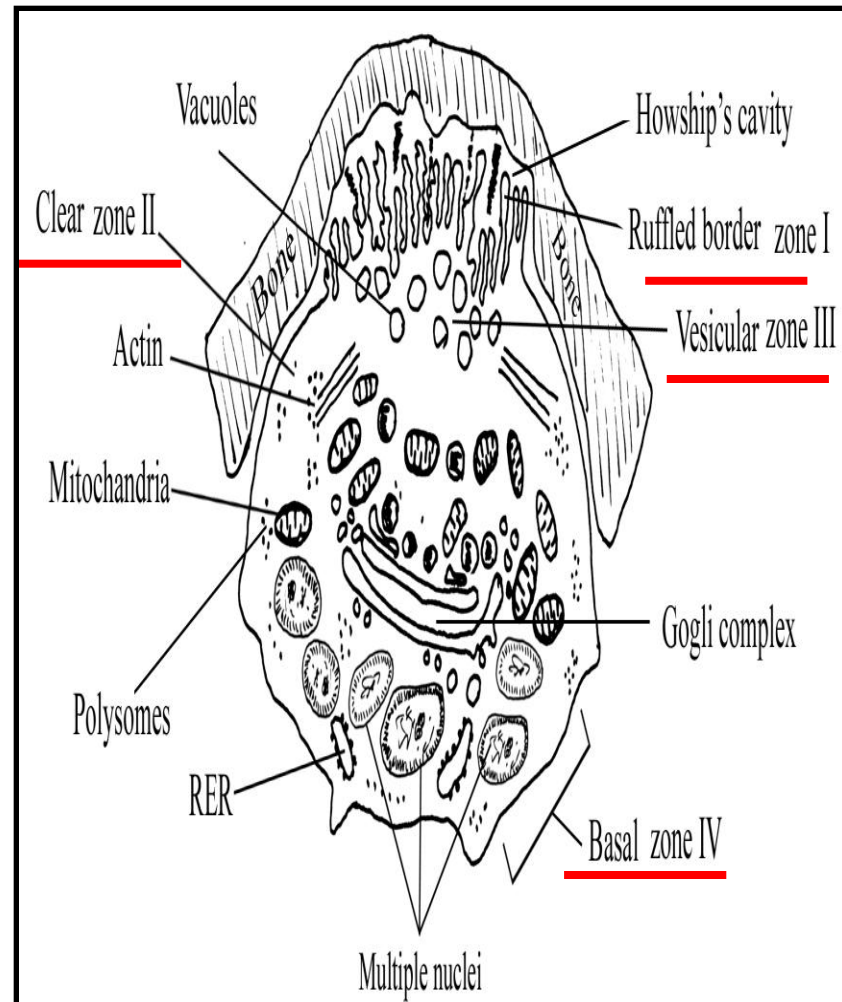

Osteoclasts

Function:

- ✓ **Bone resorption** (break down or erode bone matrix).
 - They secrete **acid collagenase** and other *proteolytic enzymes* that attack bone matrix.
 - Produce an **acidic environment** locally for dissolving hydroxyapatite.
- ✓ **Bone remodeling** (continuous destruction and rebuilding of bone)

Osteoclast activity is controlled by some hormones.

- **Calcitonin**, inhibits osteoclasts activity, so **decreases** bone resorption
- **Parathyroid hormone** stimulates osteoclasts, so **increases** bone resorption

Bone cells

	Osteogenic cell	Osteoblast	Osteocyte	Osteoclast
Origin	UMC	Osteogenic cells	Osteoblasts	Blood monocytes
Sites	-Periosteum -Endosteum	Bone surface	In lacunae	Howship's lacunae
Structure	-Small -Pale nucleus -Basophilic cytoplasm	-Pale nucleus -Basophilic Cytoplasm	-Dark nucleus -Less basophilic cytoplasm	-Many nuclei -Acidophilic cytoplasm -Ruffled border
Function	Mather cell (stem cell)	Bone formation	Maintenance of bone matrix.	-Bone resorption -Bone remodeling

Bone cells



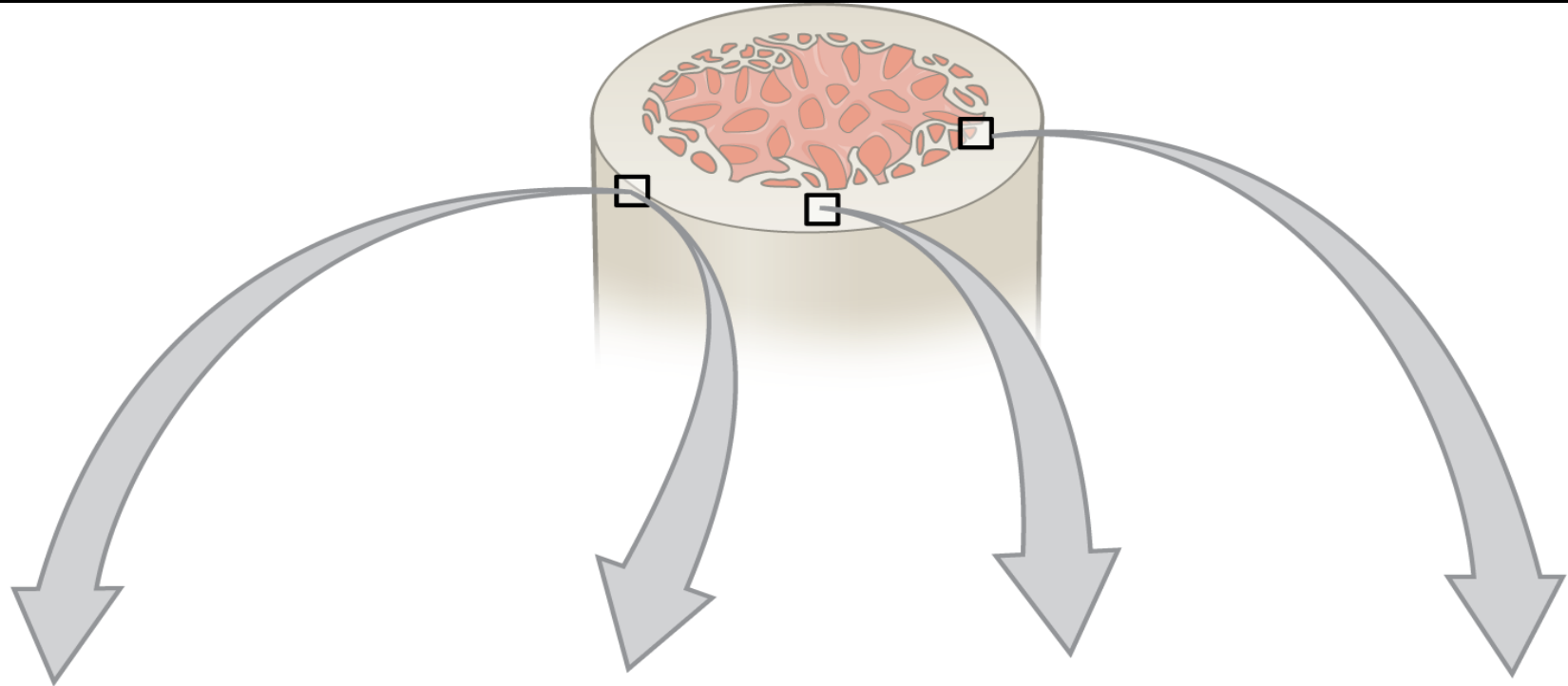

Osteogenic cell
(stem cell)

Osteoblast
(forms bone matrix)

Osteocyte
(maintains
bone tissue)

Osteoclast
(resorbs bone)

Types of bone

There are two types of bone recognized *microscopically*:

1- Primary bone (Immature or woven):

- The **first bone to appear** in development, fracture, and repair.
- It is characterized by:**
 - a. **More cellular** content (osteocytes)
 - b. **Less mineral** content.
 - c. **Irregular** arrangement of collagen fibers.
- It is **temporary** and is replaced by secondary bone tissue except in few places (e.g. near the sutures of skull bone).

2-Secondary bone (lamellar)

- It is usually present in **adults**.
- It is characterized by:**
 - **High calcium** content so it is stronger
 - **Less osteocytes**
 - **Regularly arranged collagen** fibers in the form of lamellae which are either:
 - a. Parallel to each other.
 - b. Concentrically organized around a central canal.
- Secondary bone tissue is organized as either **compact bone** or **cancellous bone**.

Primary bone (Immature or woven)



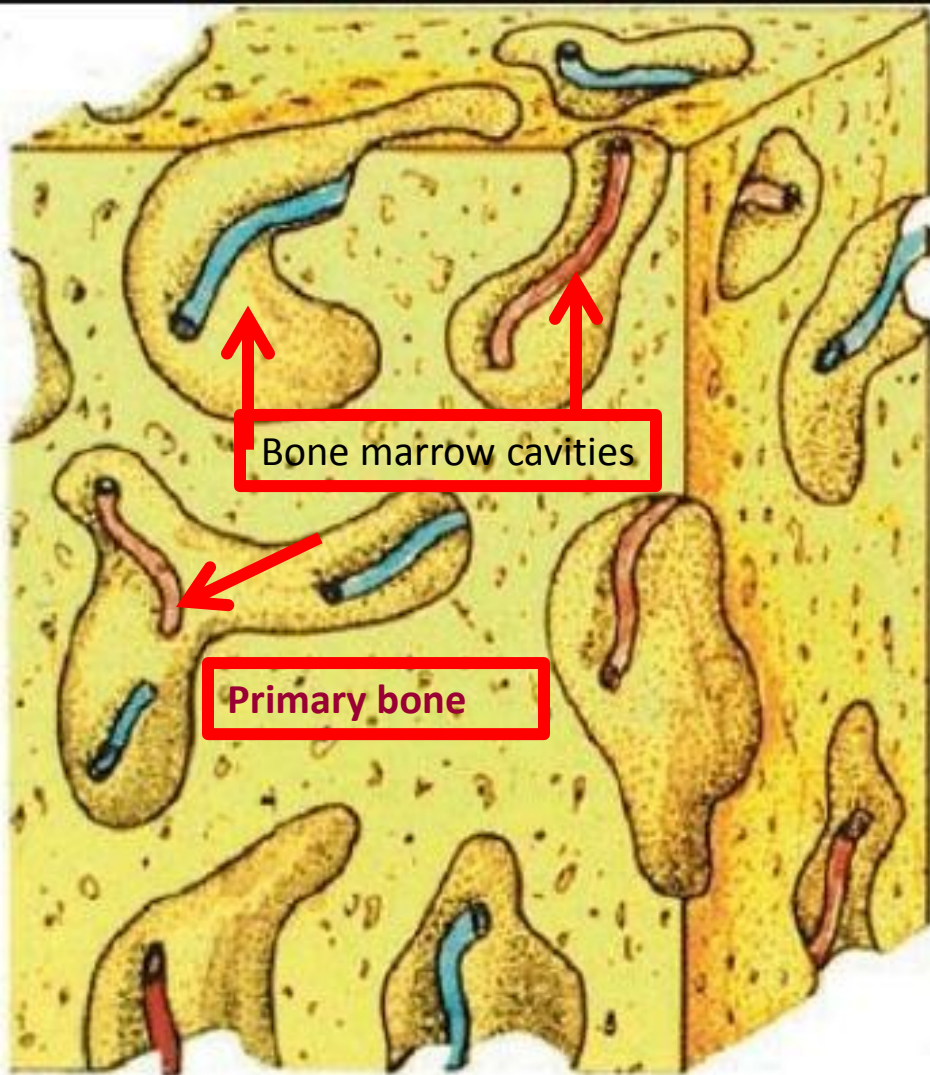

Woven

Secondary bone (lamellar)

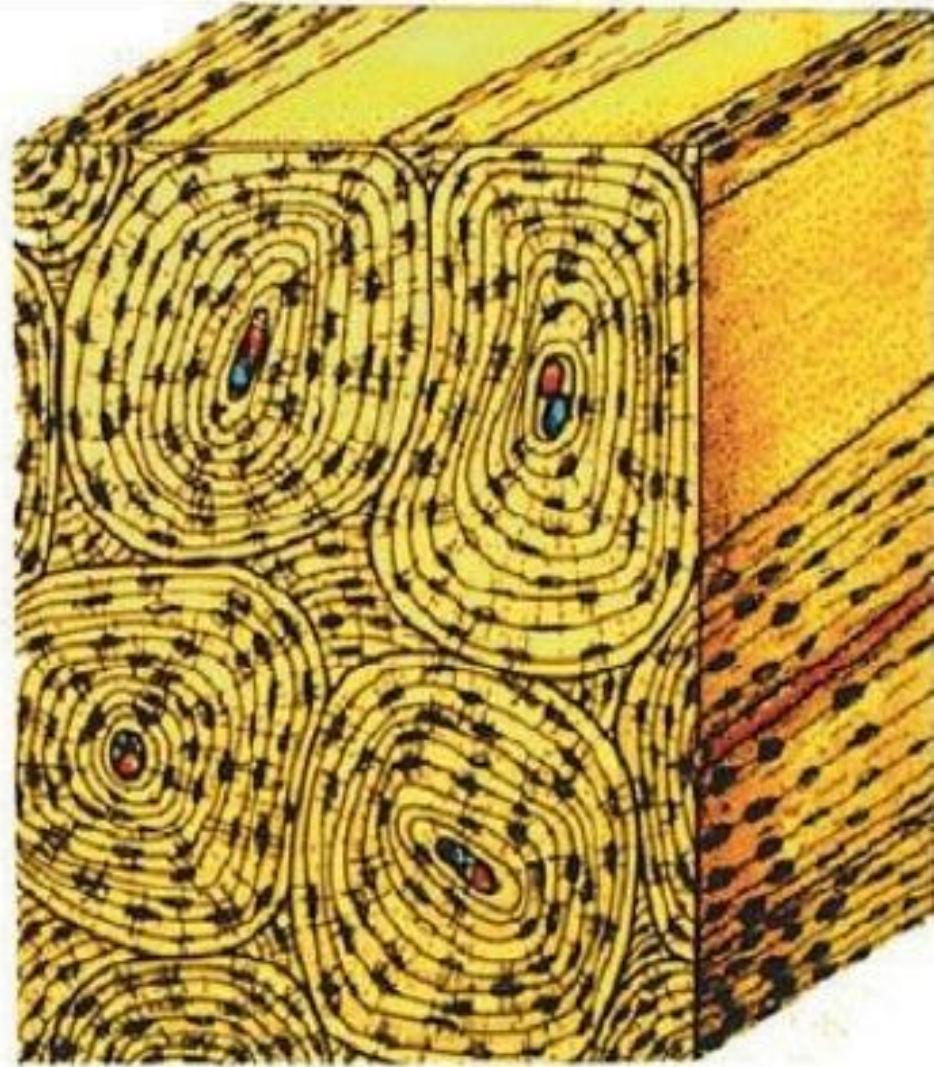

Lamellar

Secondary bone tissue

Compact bone
(lamellar-dense-Ivory)

Cancellous bone
(spongy)



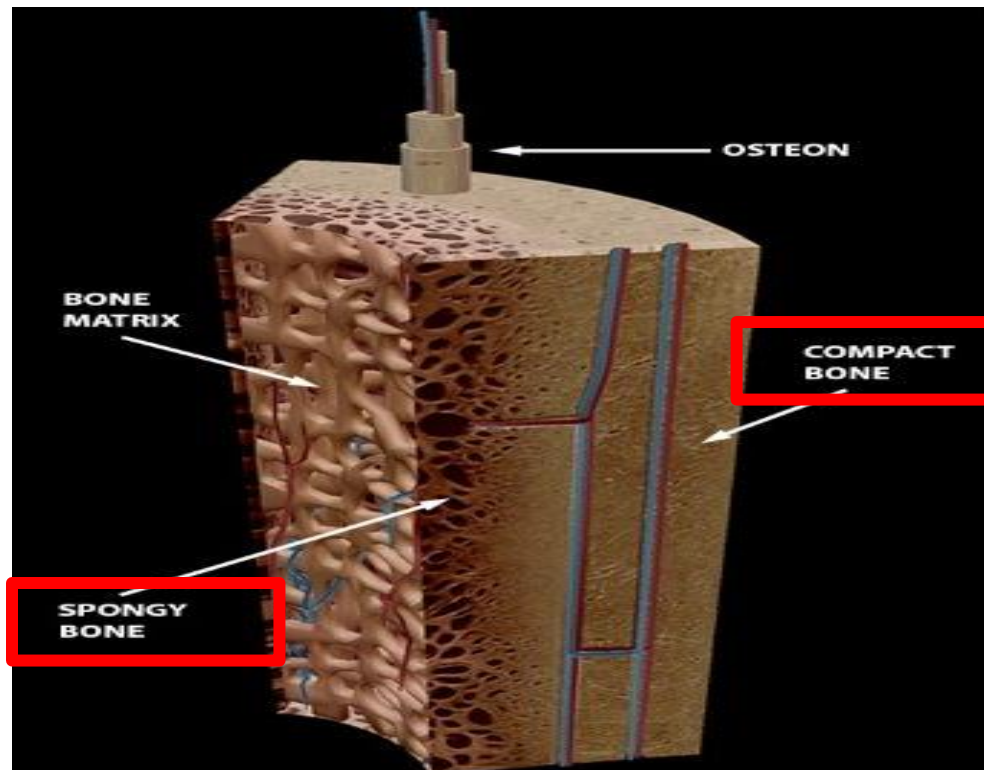

Articular Cartilage

- cover the epiphysis
- hyaline cartilage.

Epiphysis

- end of the long bone
- spongy bone
- multiple marrow cavities

Epiphyseal line

- growth site

Diaphysis

- shaft of the bone
- compact bone.
- one marrow cavity

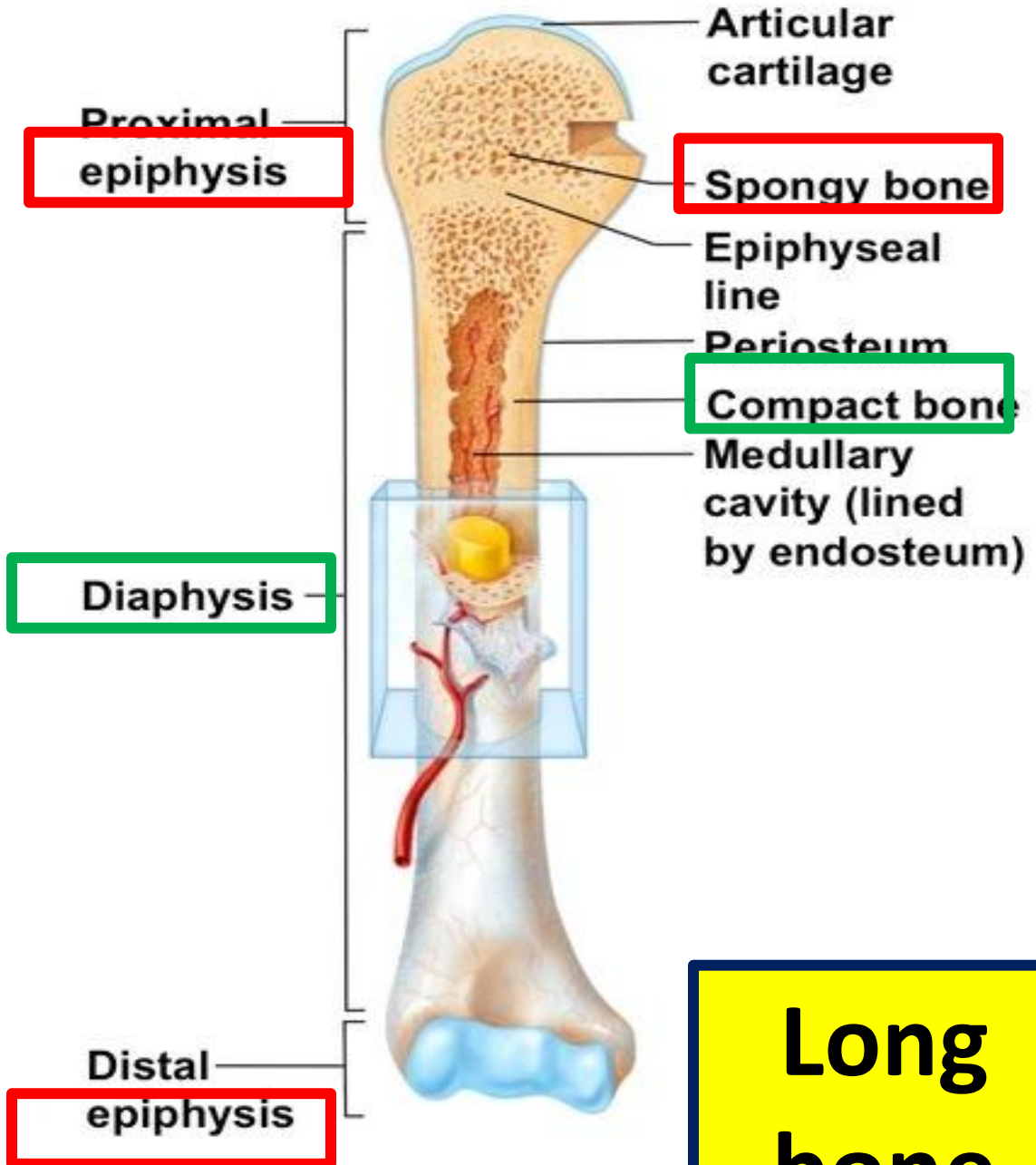

**Long
bone**

COMPACT BONE

□ Sites:

1. **Diaphysis** (shaft) of long bones.
 2. *Covering* any cancellous bone, e.g. the outer and inner **plates of the skull** *and* **short bones**.
- Compact bone is covered *externally* by **periosteum** and lined *internally* by **endosteum**.



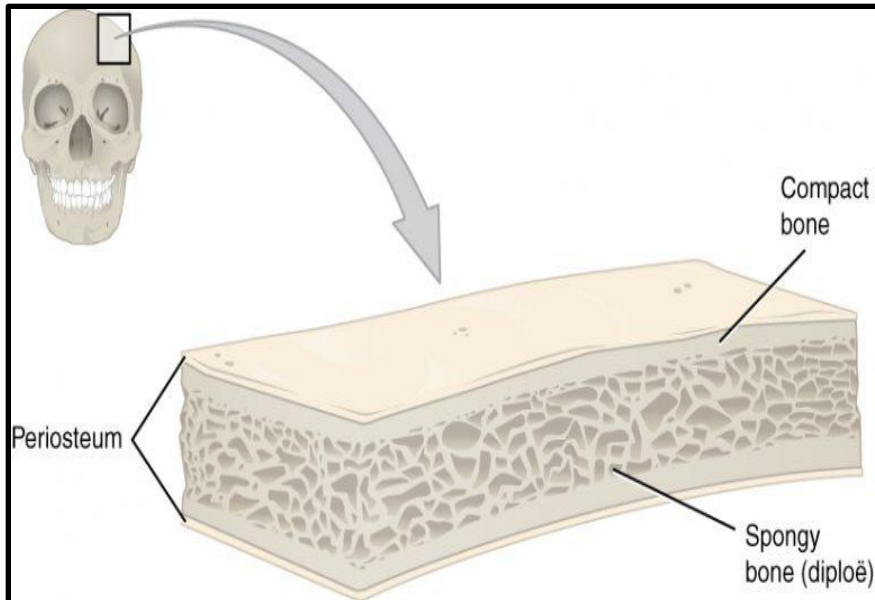

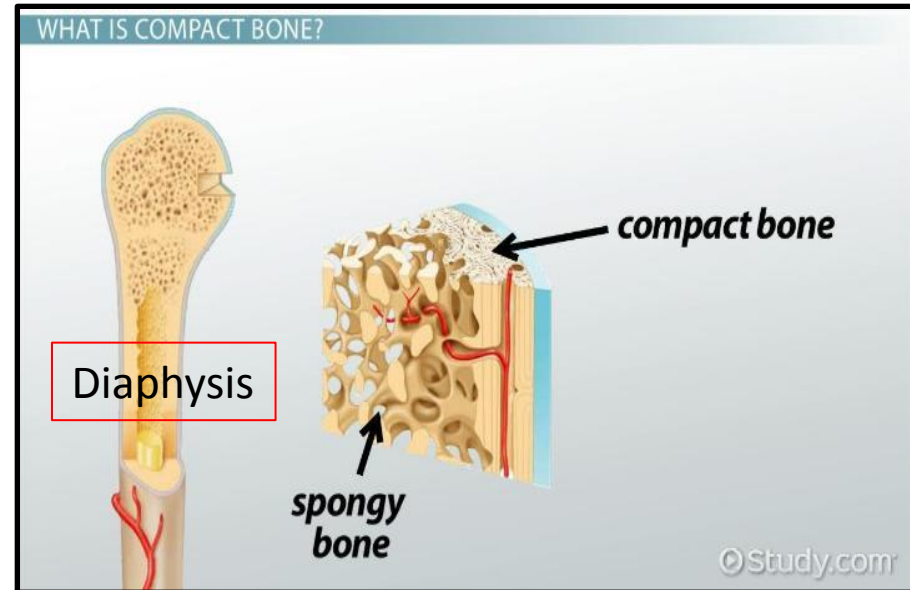

Microscopic structure of compact bone

It consists of thin layers of **bone lamellae**.

Lamella= (calcified matrix +collagen type I+ osteocytes trapped in lacunae)

Arranged

- a. Parallel to each other.
- b. Concentrically organized around a central canal.

☐ **Lamellae are organized in the form of:**

1. **Outer circumferential lamellae.**
2. **The Haversian system (osteon)**
3. **Interstitial lamellae.**
4. **Inner circumferential lamellae.**

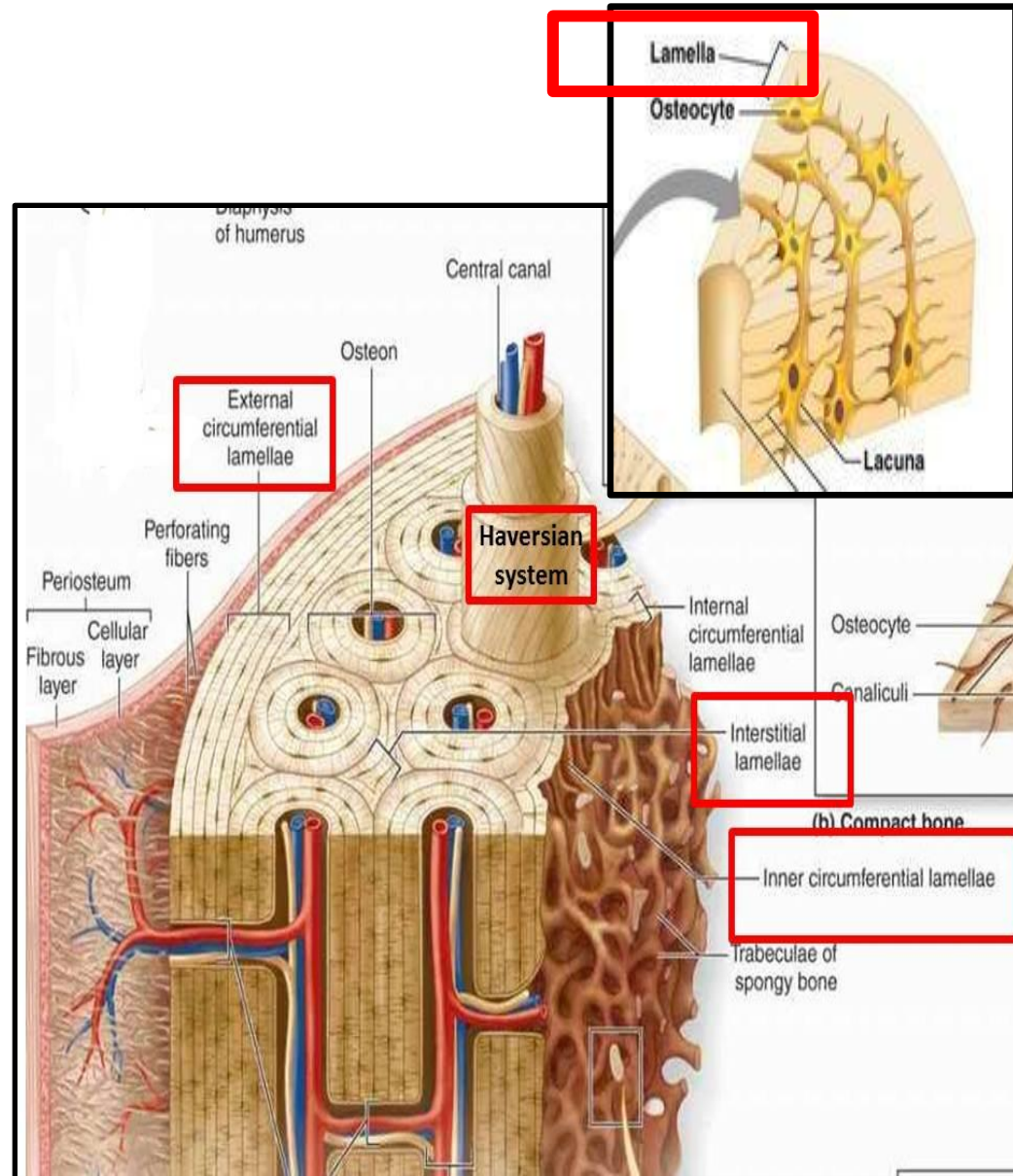

The Haversian system (osteon)

- **Structural unit of bone**
- It is a **long cylinder** parallel to the long axis of the diaphysis.
- It consists of a central canal (**Haversian canal**) surrounded by 4 to 20 concentric lamellae of bone tissue.
- Each **canal** is lined by endosteum and contains blood vessels, nerves and loose connective tissue.
- Around *the Haversian canal* there are several lamellae, in each lamella, fibers are parallel to each other and **follow a helical course**.
- **Osteocytes** are present inside lacunae between or within lamellae.
- **"Volkmann's canals"** are communicating canals that connect Haversian canals with each other's, with periosteum and with marrow cavities



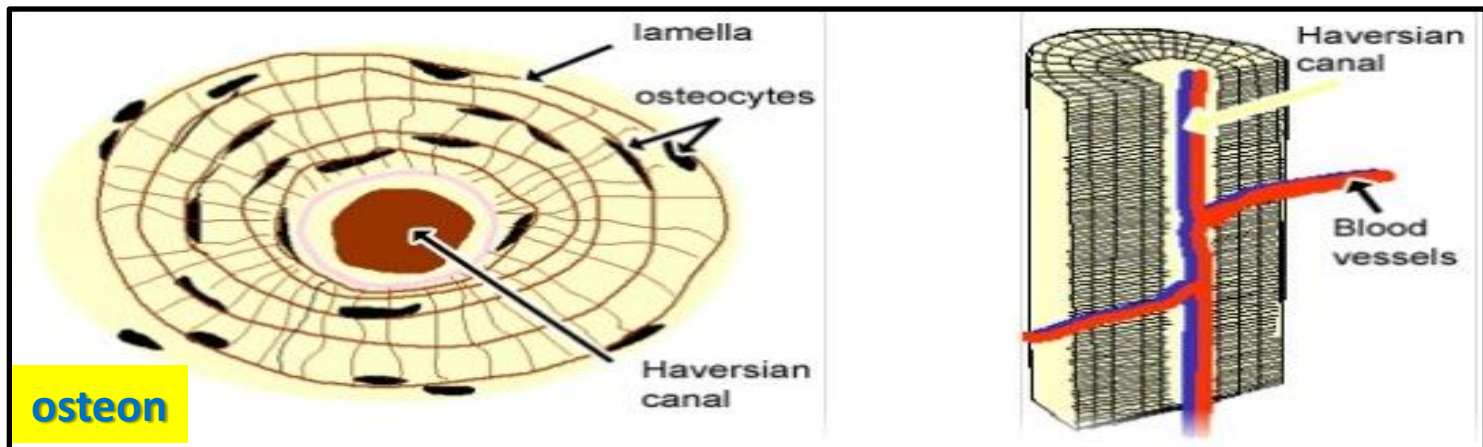

- ❑ **The outer circumferential lamellae:** lie immediately beneath the periosteum, and parallel to it.
- ❑ **The inner circumferential lamellae:** are less, and lie parallel to the endosteum around the marrow cavity.
- ❑ **The interstitial lamellae:** are irregularly shaped groups of parallel lamellae located in between the Haversian systems.







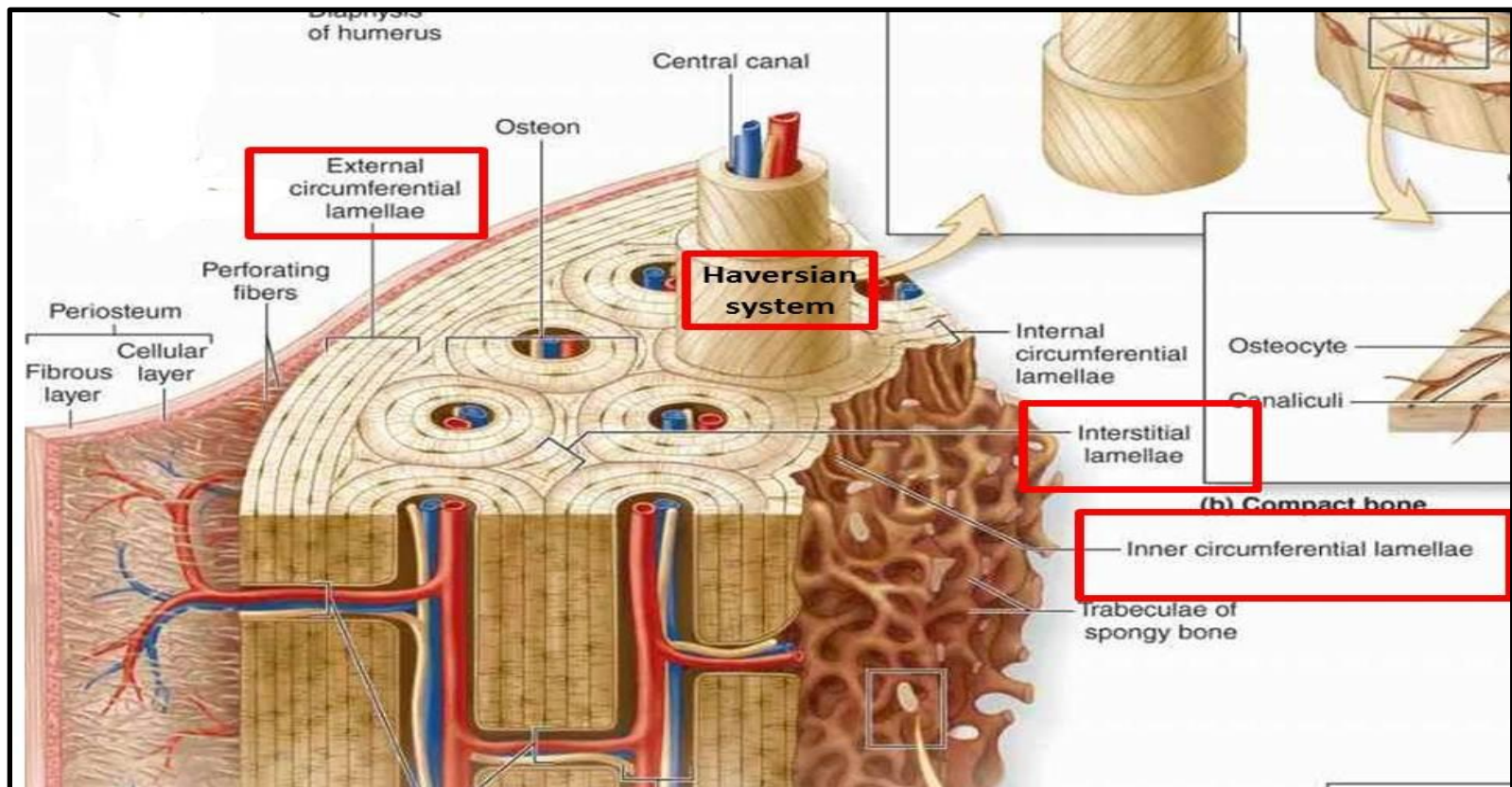

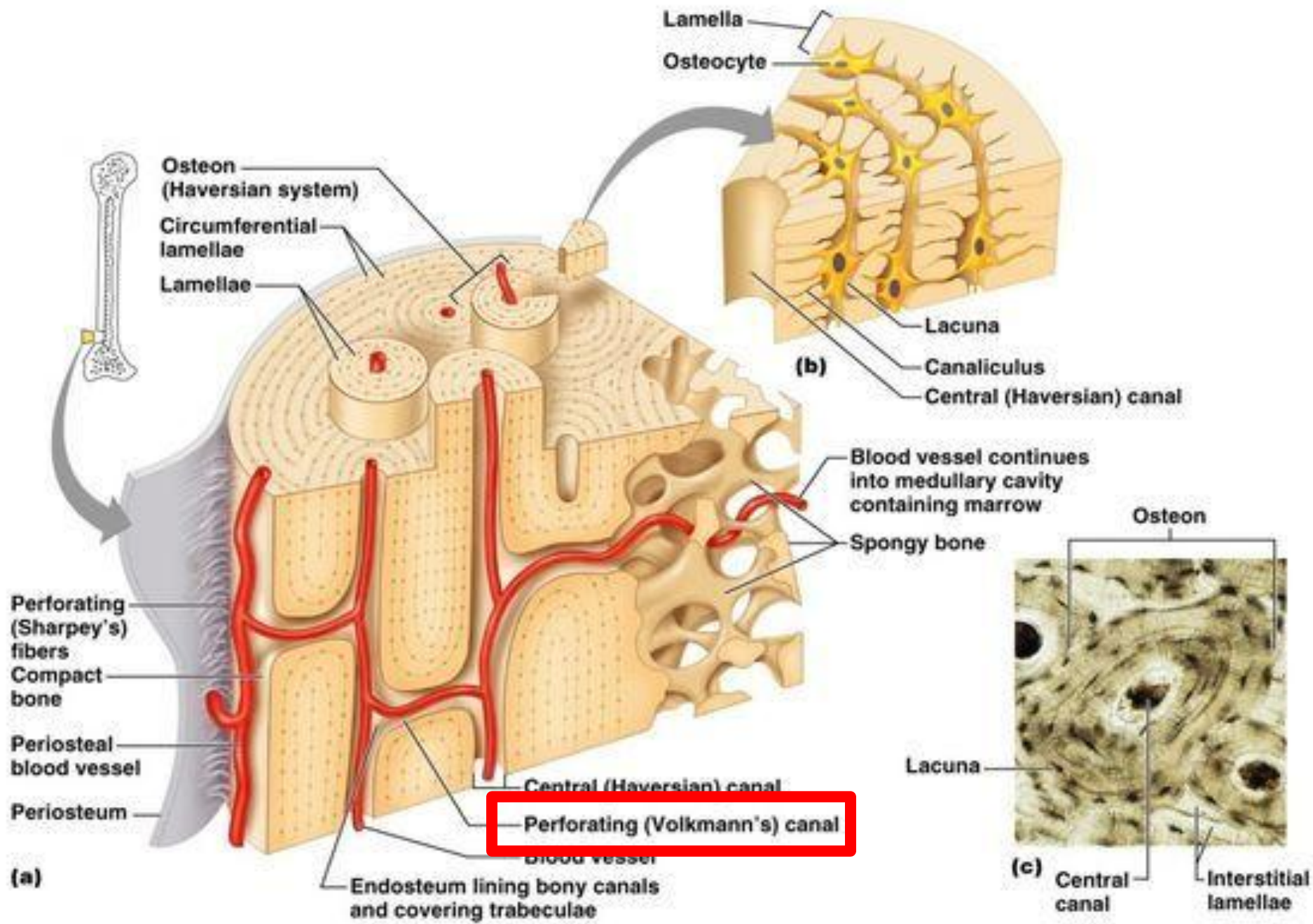

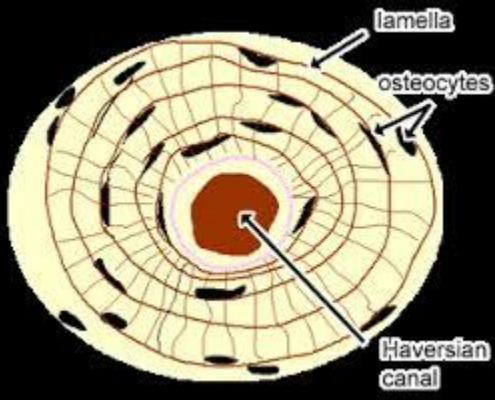

Compact Bone



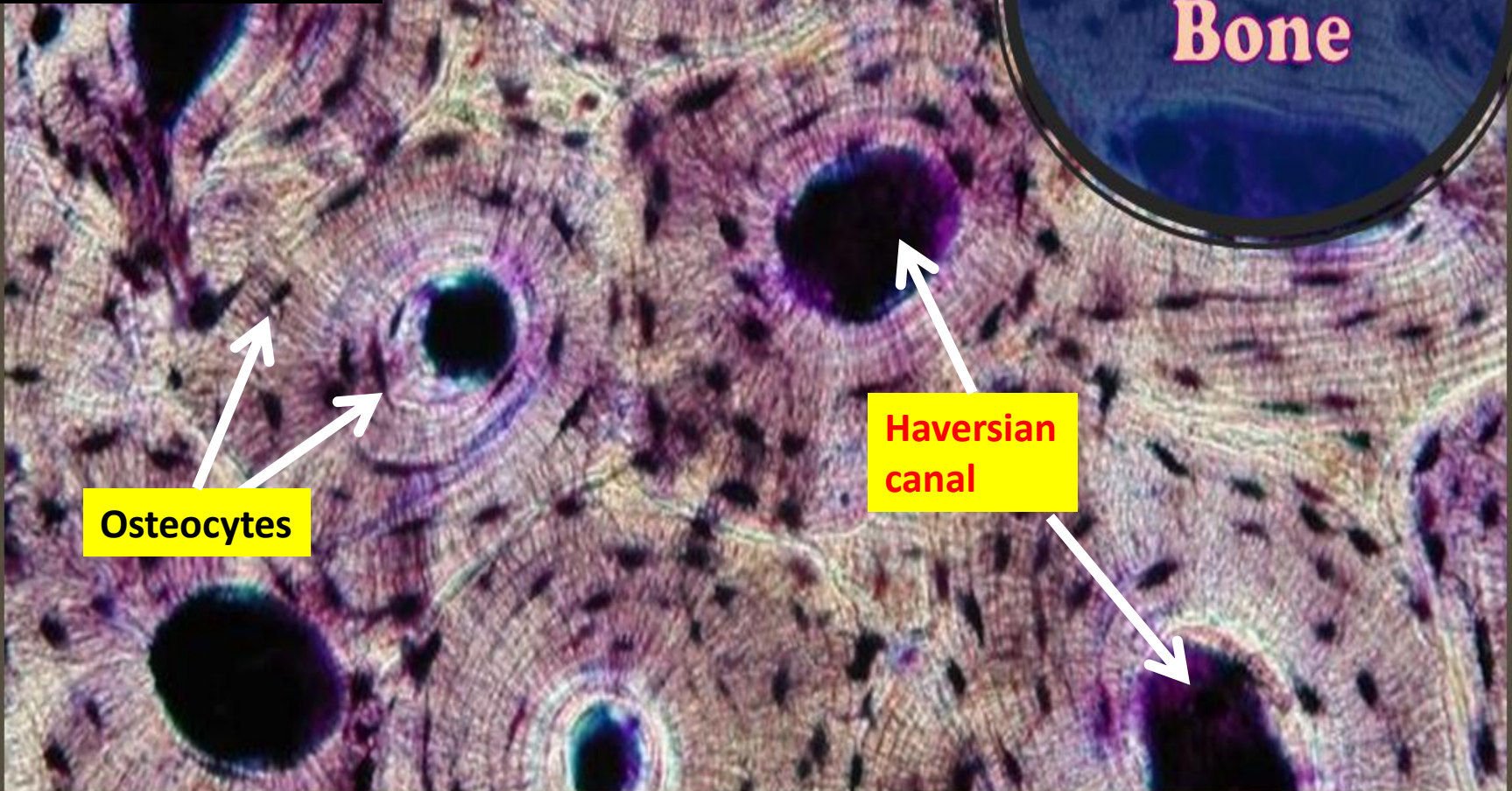

cancellous (spongy) Bone

Sites:

1. Flat bones (e.g. diploe of skull, scapulae, and iliac bones).
2. Irregular bones: (e.g. vertebrae)
3. Epiphysis of long bones.



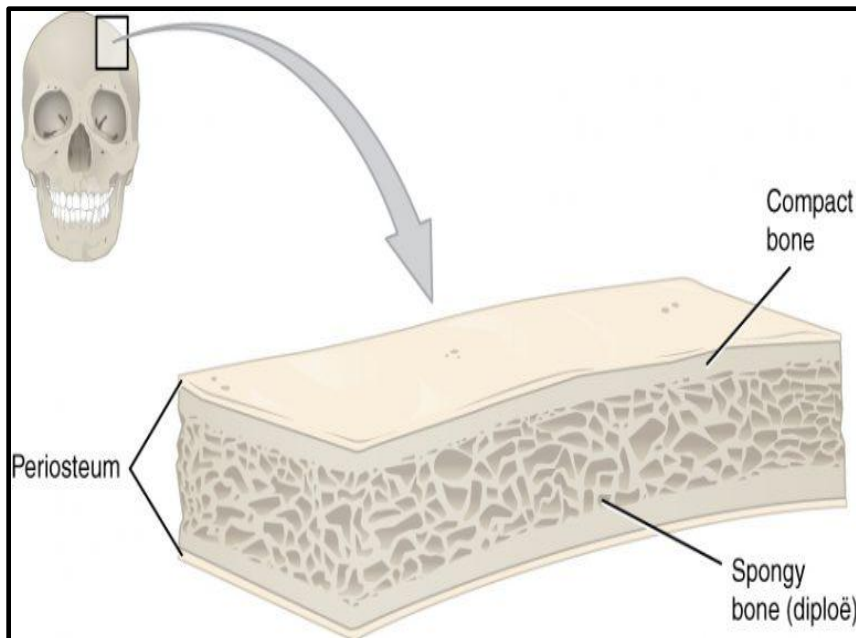

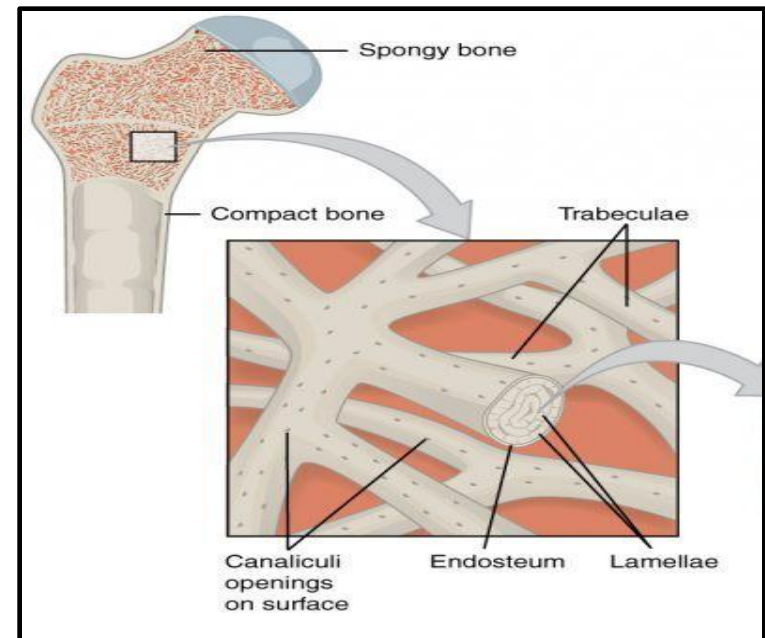

Structure of Cancellous Bone

- ❑ It is composed of branching and anastomosing bone trabeculae with *multiple* bone marrow cavities in between them.
- ❑ The **bone trabeculae** are formed of irregularly arranged bone lamellae with osteocytes inside lacunae in between.
- ❑ The **bone marrow cavities** are lined by *endosteum*.
- ❑ *Haversian systems are absent* in the thin trabeculae of cancellous bone.
- ❑ Cancellous bone is surrounded and protected by a layer of compact bone covered by *periosteum*.



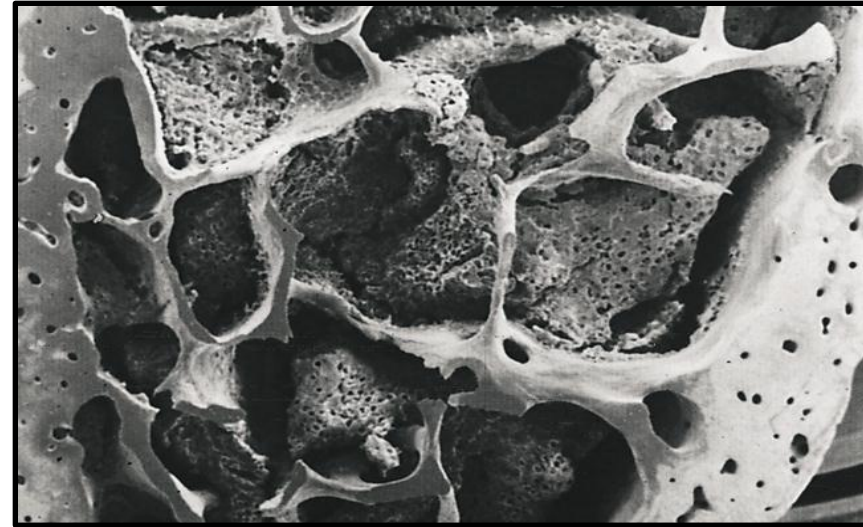

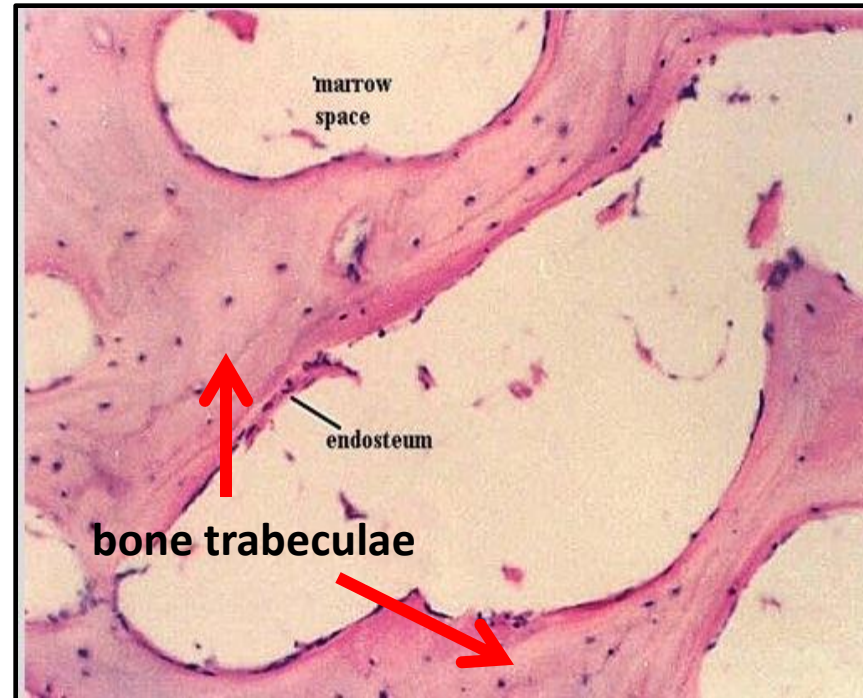

Cancellous Bone

Compact Bone

Trabeculae



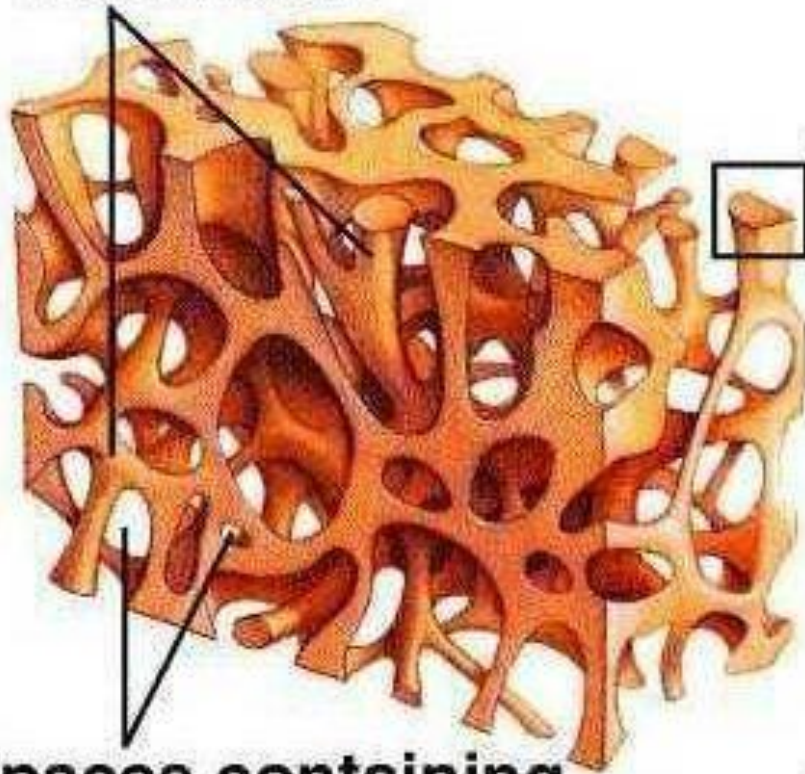

**Spaces containing
bone marrow and
blood vessels**

Osteoblasts

Osteoclast

Lamellae

Canaliculus

Osteocyte

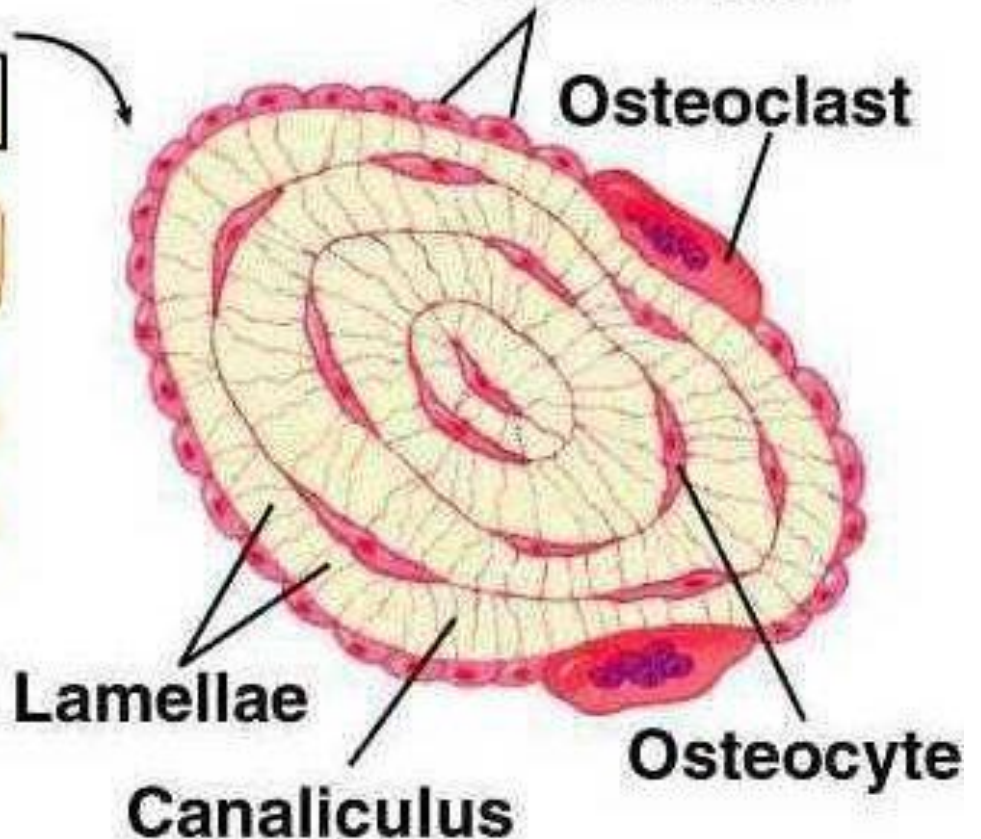

Compact Bone



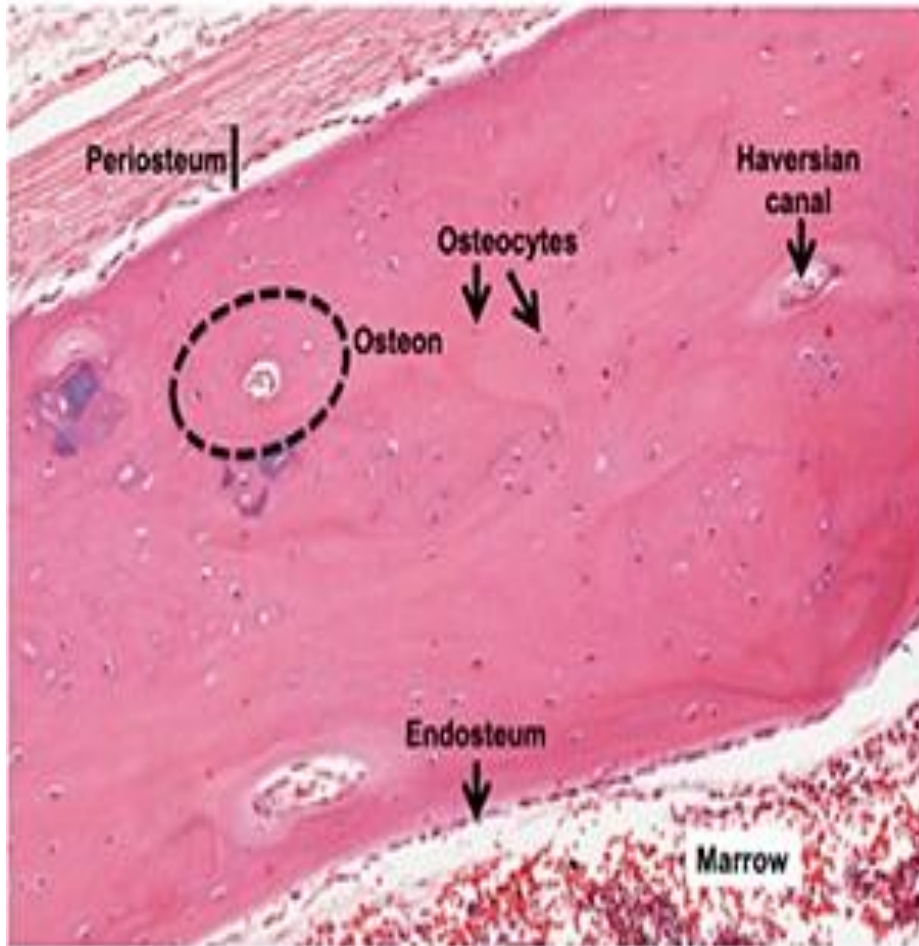

Compact bone

Cancellous Bone

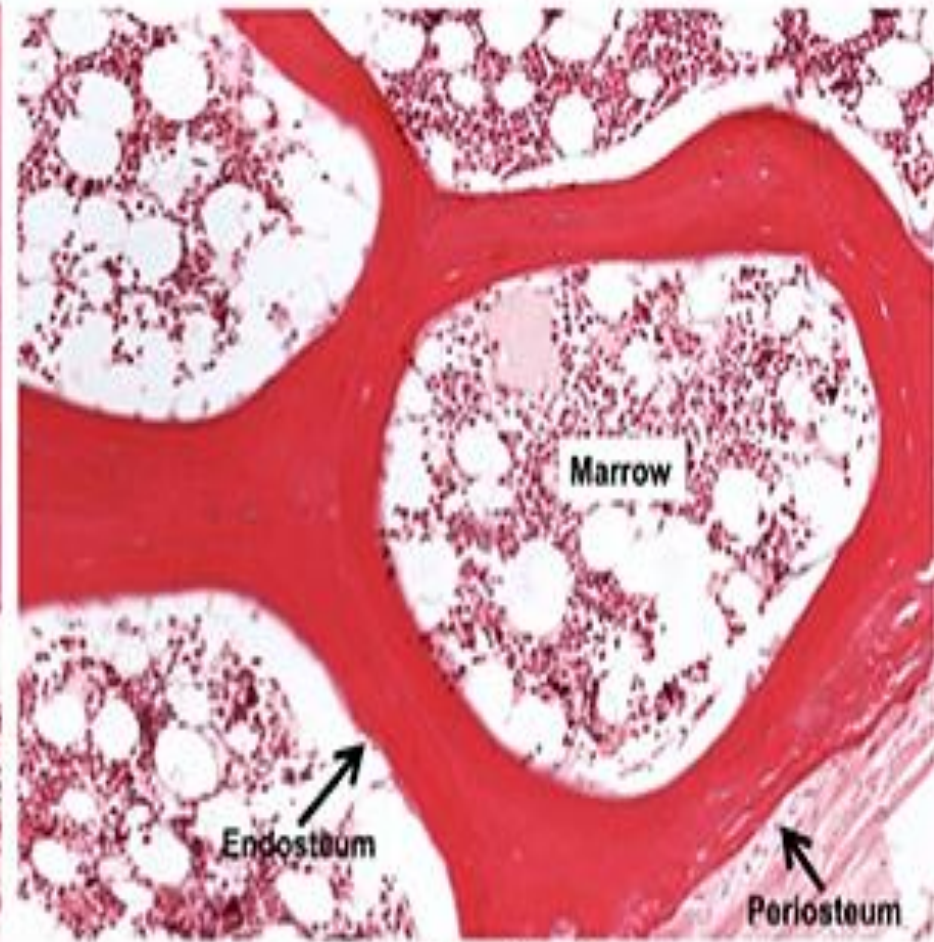

Trabecular bone

Compact Bone



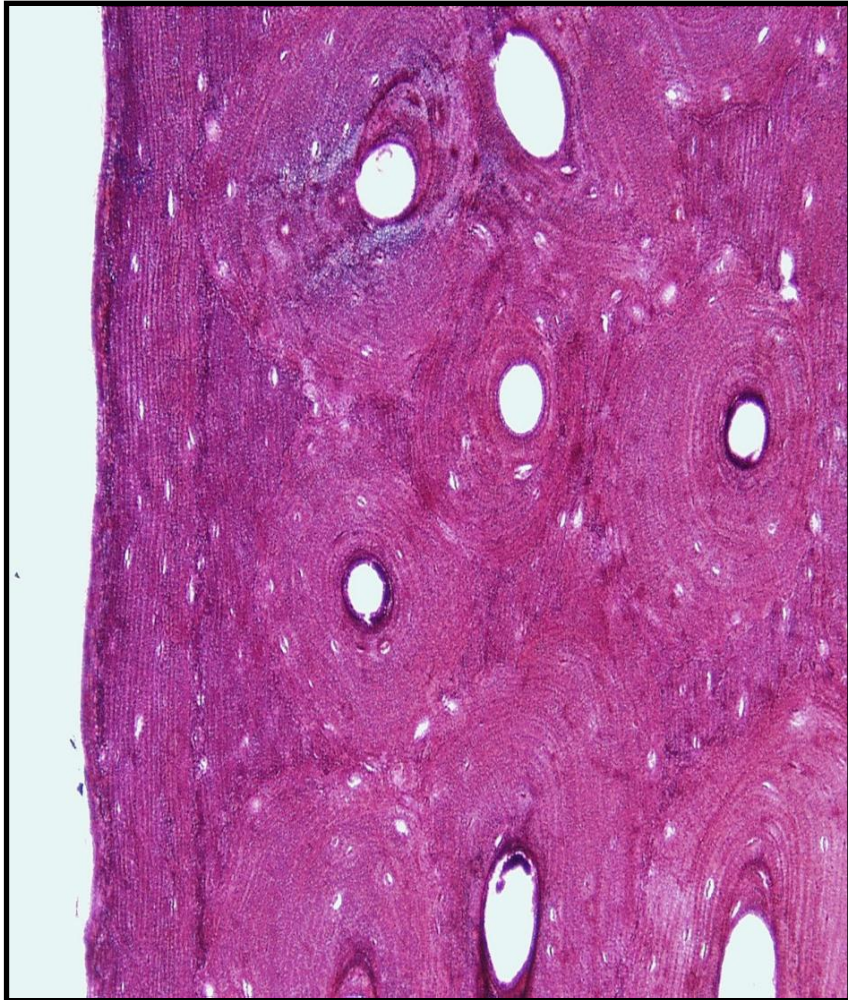

Cancellous Bone



	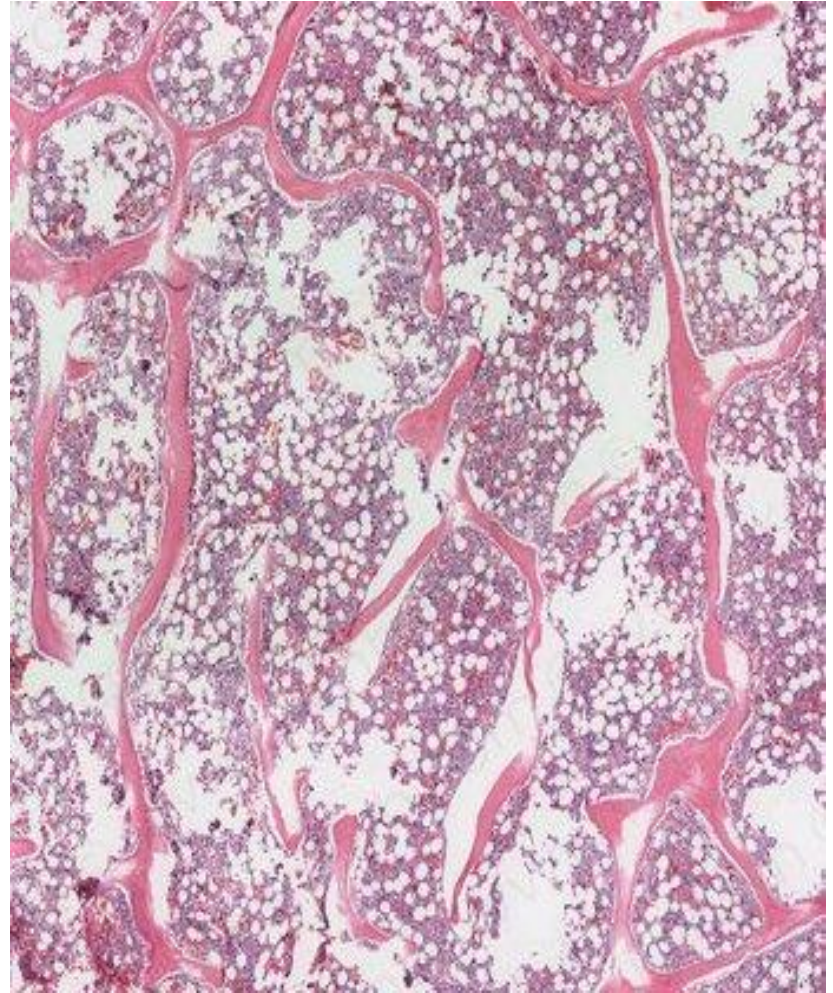 Compact Bone	Cancellous Bone
Necked eye	No holes	Many holes
Sites	<ul style="list-style-type: none"> • Shaft of long bones • Outer and inner plates of flat bones 	<ul style="list-style-type: none"> • Flat banes • Epiphysis of long bones.
Periosteum	Present	Present
Endosteum	Lines one central marrow cavity	Lines multiple marrow cavities
Marrow cavity	single	Multiple
Bone lamellae	Regular	Irregular
Marrow	Yellow	Red

References

Text books



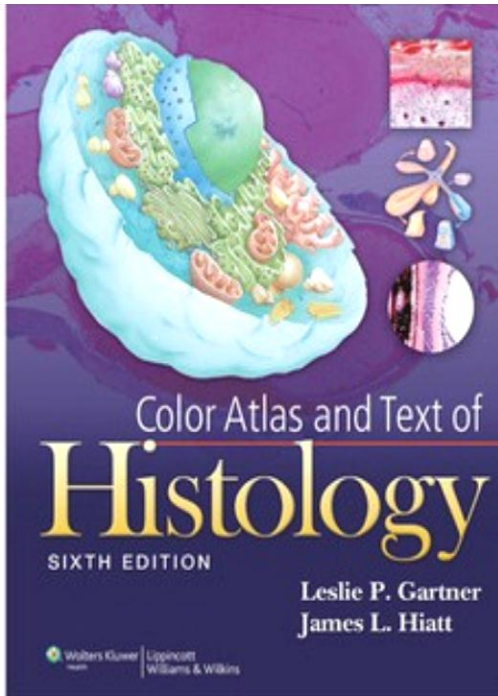

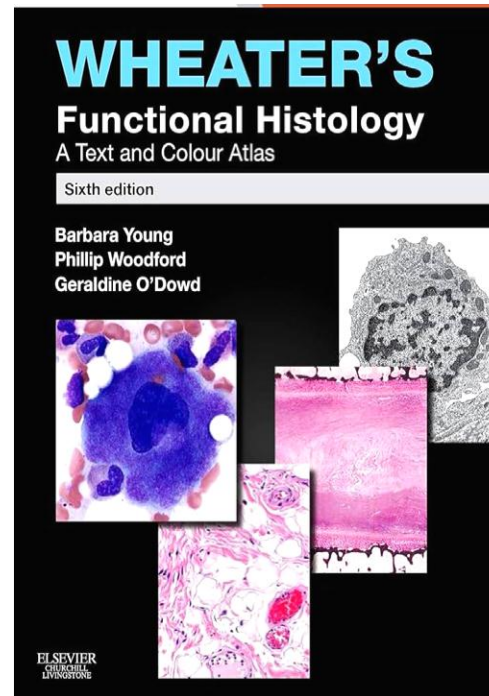

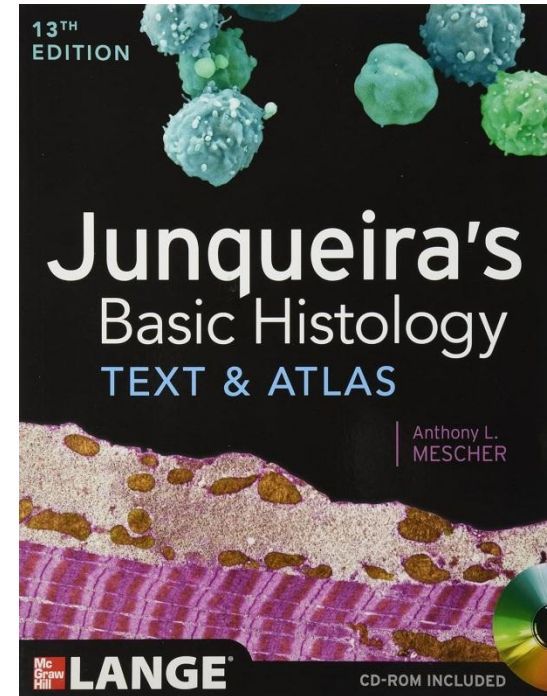

Thank you

